

# NIH Public Access

**Author Manuscript** 

*Cortex.* Author manuscript; available in PMC 2011 July 1.

Published in final edited form as: *Cortex*. 2010 ; 46(7): 831–844. doi:10.1016/j.cortex.2009.11.008.

# Evidence for topographic organization in the cerebellum of motor control versus cognitive and affective processing

# Catherine J. Stoodley and Jeremy D. Schmahmann

Ataxia Unit, Cognitive / Behavioral Neurology Group, Department of Neurology, Massachusetts General Hospital / Harvard Medical School, 175 Cambridge Street, Suite 340, Boston, MA 02114, Tel: 617-726-3669, Fax: 617-724-7836

# Abstract

Patients with cerebellar damage often present with the cerebellar motor syndrome of dysmetria, dysarthria and ataxia, yet cerebellar lesions can also result in the cerebellar cognitive affective syndrome, including executive, visual-spatial, and linguistic impairments, and affective dysregulation. We have hypothesized that there is topographic organization in the human cerebellum such that the anterior lobe and lobule VIII contain the representation of the sensorimotor cerebellum; lobules VI and VII of the posterior lobe comprise the cognitive cerebellum; and the posterior vermis is the anatomical substrate of the limbic cerebellum. Here we analyze anatomical, functional neuroimaging, and clinical data to test this hypothesis. We find converging lines of evidence supporting regional organization of motor, cognitive, and limbic behaviors in the cerebellum. The cerebellar motor syndrome results when lesions involve the anterior lobe and parts of lobule VI, interrupting cerebellar communication with cerebral and spinal motor systems. Cognitive impairments occur when posterior lobe lesions affect lobules VI and VII (including Crus I, Crus II, and lobule VIIB), disrupting cerebellar modulation of cognitive loops with cerebral association cortices. Neuropsychiatric disorders manifest when vermis lesions deprive cerebrocerebellar limbic loops of cerebellar input. We consider this functional topography to be a consequence of the differential arrangement of connections of the cerebellum with the spinal cord, brainstem, and cerebral hemispheres, reflecting cerebellar incorporation into the distributed neural circuits subserving movement, cognition, and emotion. These observations provide testable hypotheses for future investigations.

# Keywords

cognition; motor; limbic; dysmetria; imaging; connections

# 1. Background

It has now become apparent that the cerebellum is critical for many functions other than the coordination of movement, and is engaged also in the regulation of cognition and emotion (Baillieux et al., 2008; Leiner et al., 1986; Schmahmann, 1991, 1996, 1997; Schmahmann and

<sup>© 2010</sup> Elsevier Srl Italy. All rights reserved.

*Correspondence to*: Dr. Catherine Stoodley, Cognitive / Behavioral Neurology Unit, Department of Neurology, Massachusetts General Hospital, 175 Cambridge Street, Suite 340, Boston, MA 02114, USA, Tel: 617 726 3669, Fax: 617 724 7836, cstoodley@partners.org .

**Publisher's Disclaimer:** This is a PDF file of an unedited manuscript that has been accepted for publication. As a service to our customers we are providing this early version of the manuscript. The manuscript will undergo copyediting, typesetting, and review of the resulting proof before it is published in its final citable form. Please note that during the production process errors may be discovered which could affect the content, and all legal disclaimers that apply to the journal pertain.

cerebellar modulation of cognition and emotion remains unclear. The cerebral cortex can be parcellated on the basis of architectonic heterogeneity (Brodmann, 1909), but the main components of the cerebellar cortex are essentially uniform throughout (Ito, 1984), although differences are found in the preferential distribution of unipolar brush cells in the vestibulocerebellum and in the molecular identities of cerebellar cortical neurons (see Schilling et al., 2008 for review). A central question therefore emerges when considering this newly-appreciated wider role of the cerebellum in the nervous system: which parts of cerebellum are engaged in these different functions?

We have previously hypothesized that there is a functional dichotomy between the anterior lobe (lobules I-V) and lobule VIII that are predominantly sensorimotor; and lobules VI and VII (including Crus I and II and lobule VIIB) that contribute to higher-level processes (Schmahmann, 1991, 1996, 2004; Schmahmann et al. 2009b). Lobule IX is considered essential for the visual guidance of movement (Glickstein et al., 1994), although functional connectivity magnetic resonance imaging (fcMRI) data indicate that it contributes to the default mode network (Habas et al., 2009). Lobule X has long been thought to be the substrate of the vestibulocerebellum. Here we consider anatomical, functional imaging, and clinical data to test the hypothesis of topographic organization in the cerebellum of sensorimotor control, cognition and emotion.

# 2. Anatomical evidence for cerebellar motor-nonmotor dichotomy

#### 2.1 General organization of the cerebellum

Figure 1 provides an overview of the general organization of the cerebellum into ten lobules (I-X) (Bolk, 1906;Larsell and Jansen, 1972;Schmahmann et al., 2000c). The cerebellum has traditionally been recognized as having three anterior-posterior divisions: the anterior lobe (lobules I - V) is separated from the posterior lobe by the primary fissure, and the posterior lobe (lobules VI - IX) is separated from the flocculonodular lobe (lobule X) by the posterolateral fissure. The lateral cerebellar hemispheres have expanded massively through evolution (Larsell and Jansen, 1972), in concert with the cerebral association areas and the ventral part of the dentate nucleus (Dow, 1942,1974;Leiner et al., 1986;Whiting and Barton, 2003). Much of this lateral cerebellar region (the neocerebellum) comprises the hemispheric extensions of lobules VI and VII.

There is rich heterogeneity in the variety, complexity, and functional specialization of the areas of spinal cord, brainstem and cerebral hemispheres with which the cerebellum is interconnected. A brief overview of these connectional patterns provides insights into the functional organization of the cerebellum.

#### 2.2 Spinal and olivary inputs to cerebellum differentiate motor versus nonmotor regions

The cerebellum receives extensive projections carrying cutaneo-kinesthetic information from the limbs directly via the spinocerebellar tracts and from the face and head via the trigeminocerebellar tracts, and indirectly via the nuclei of the inferior olivary complex relaying afferents conveyed in the spino-olivary tracts. In cat the dorsal and ventral spinocerebellar tracts terminate in the anterior lobe and lobule VIII (Brodal, 1981); the trigeminocerebellar projections terminate in the face representation principally in lobule VI, with some extension into lobules V and sparse involvement of lobules VII and VIII (Carpenter and Hanna, 1961; Hesslow, 1994; Ikeda, 1979; Snider, 1950). The medial and dorsal accessory olivary nuclei relay their spinal inputs through climbing fibers to these same cerebellar lobules (lobules I-V; VI; VIII) as well as to the interpositus nuclei (Brodal, 1981; Oscarssson, 1965; Voogd, 2004).

In contrast, the principal olivary nucleus, which has little or no spinal cord input (Sugihara and Shinoda, 2004), sends climbing fibers to lobule VII and the dentate nucleus, and to a smaller degree to lobule VI, but not to the anterior lobe or lobule VIII. This double dissociation in the olivo-cerebellar connections is evident in now-classical anatomical studies (Brodal, 1981; Oscarsson, 1965) as well as in contemporary anatomical investigations (see Azizi, 2007 for review), and provides part of the anatomical substrate for our proposed cerebellar motor-nonmotor dichotomy.

#### 2.3 Motor, cognitive, and limbic loops in the cerebrocerebellar system

The cerebellum is linked to the cerebral cortex via two-stage feedforward and feedback systems. Input from cerebral cortical regions terminates on nuclei in the basis pontis, which in turn convey mossy fiber efferents to the cerebellum. Feedback projections from the cerebellar cortex travel via the deep cerebellar nuclei and terminate in the thalamus, which then sends projections back to the cerebral cortex. The organization of the cerebro-cerebellar system indicates that information from sensorimotor vs. association cortices is processed in different regions of the cerebellum.

**2.3.1 Cortico-ponto-cerebellar projections**—Histological tract-tracing studies in monkeys have defined the topographically arranged projections to the basis pontis from sensorimotor, association and paralimbic cortices.

Motor-related cortices project preferentially to pontine neurons situated in the caudal half of the pons, and these motor corticopontine projections are somatotopically arranged (Brodal, 1978; Hartmann-von Monakow et al., 1981; Nyby and Jansen, 1951; Schmahmann et al., 2004a,b; Sunderland, 1940). From here, pontocerebellar fibers travel through the opposite middle cerebellar peduncle to terminate mostly in the contralateral cerebellar anterior lobe. Association cortex projections from prefrontal, posterior parietal, superior temporal, parastriate, parahippocampal and cingulate regions also show topographic organization in the pons (see Schmahmann, 1996; Schmahmann and Pandya, 1992, 1997). Prefrontal fibers terminate more medially and rostrally, whereas projections from the posterior cerebral hemisphere favor the dorsal, lateral and ventral pontine nuclei. These associative corticopontine inputs are conveyed in the middle cerebellar peduncle to the cerebellar posterior lobe.

Physiological studies have shown that, in contrast to arm and leg sensorimotor representations in the anterior lobe and lobule VII, with face representation additionally in lobule VI (Snider and Eldred, 1951), the anterior cingulate region projects to medial parts of Crus I and II. Association cortices project to the posterior lateral cerebellar hemispheres (Allen and Tsukahara, 1974), and in particular parietal lobe cortex is linked with lobule VII, including Crus I, Crus II and paramedian VIIB (Sasaki et al., 1975). Trans-synaptic viral tract-tracing studies provide confirmation of these physiological observations, demonstrating that whereas the motor cortex is linked with cerebellar lobules IV, V, and VI, prefrontal and posterior parietal cortices are reciprocally interconnected with cerebellar lobules Crus I and Crus II, the hemispheric extensions of lobule VIIA (Hoover and Strick, 1999; Kelly and Strick, 2003). Diffusion tensor imaging of the cerebral peduncles indicate that in the monkey the majority of corticopontine fibers are from the motor system (centrally situated in the peduncle), but in the human brain there are larger numbers of fibers from prefrontal regions (situated more medially in the peduncle; Ramnani et al., 2006).

In addition to corticopontine afferents from motor and nonmotor regions, the cerebellum also receives inputs from the medial mammillary bodies engaged in memory (Aas and Brodal, 1988; Haines and Dietrichs, 1984) and multimodal deep layers of the superior colliculus. It also has reciprocal connections with the hypothalamus (Dietrichs, 1984; Haines and Dietrichs, 1984) and with brainstem areas (ventral tegmental area, periacqueductal gray, and locus ceruleus) that are linked with limbic and paralimbic regions (Snider and Maiti, 1976). Paralimbic cortices in the cingulate gyrus concerned with motivation, emotion and drive (Devinsky et al., 1995; Paus, 2001) communicate with the cerebellum via their projections to the pontine nuclei (Brodal et al., 1991; Vilensky and Van Hoesen, 1981), and the caudal inferior parietal lobule, multi-modal regions of the superior temporal gyrus, and the posterior

Anatomical studies have not conclusively identified the vermis as the principal target of such limbic connections, but physiological and behavioral studies provide support for the postulated relationship between the cerebellar midline structures and the modulation of emotion (Heath, 1977; Schmahmann, 1991, 2000a). For example, stimulation of the cerebellar vermis modulates firing patterns in hippocampus, amygdala, and septum (Babb et al., 1974; Berman et al., 1997; Bobee et al., 2000; Moruzzi, 1947; Zanchetti and Zoccolini, 1954), and vermal stimulation can ameliorate aggression in patients (Heath et al., 1978).

parahippocampal formation that are interconnected with paralimbic structures also contribute to the cortico-pontine projection (see Schmahmann, 1996; Schmahmann and Pandya, 1997).

**2.3.2 Cerebello-thalamic-cortical projections**—The feedback projections from the cerebellum to the cerebral cortex close the cerebro-cerebellar loops to motor and nonmotor (cognitive and affective) regions. Output to the thalamus from the cerebellar deep nuclei is directed to both motor (ventrolateral nucleus; nucleus X) and nonmotor (intralaminar, centralis lateralis and paracentralis; centromedian-parafascicular; and mediodorsal) thalamic nuclei. Different subdivisions of the cerebellar nuclei target motor and prefrontal cortices: motor cortex receives projections from neurons in the interpositus and dorsal parts of the dentate nuclei, whereas prefrontal cortex area 46 is targeted by the evolutionarily-newer ventrolateral dentate nucleus (Middleton and Strick, 1994, 1997). Further, neurons situated dorsally in the dentate nucleus project to the supplementary motor area (SMA), which in turn projects to the primary motor cortex and spinal cord; ventrally-located dentate nucleus neurons project to the pre-SMA, which is densely interconnected with prefrontal regions (Akkal et al., 2007).

#### 2.4 Anatomical summary

In sum, spinal cord, brainstem (inferior olivary nucleus and neurons of the basis pontis), and cerebral cortical areas concerned with sensorimotor processing are linked with the cerebellar anterior lobe (lobules I - V) and lobule VIII, and to a smaller degree with lobule VI, together with the interpositus nuclei (globose and emboliform). In contrast, cerebral association areas and nuclei of the inferior olive and basis pontis that receive nonmotor inputs target lobules VI and VII and the dentate nucleus. Available evidence points to limbic-related structures being interconnected with the cerebellar vermis and fastigial nucleus. These anatomical connections provide the structural basis for the theoretical formulation of the sensorimotor vs. cognitive/ affective functional dichotomy in the cerebellum.

# 3. Neuroimaging in humans

Neuroimaging studies report cerebellar activation during a multitude of tasks, including studies of motor control, and higher-level tasks in which activation due to overt responses is eliminated through subtraction analyses. Our recent activation likelihood estimate (ALE) meta-analysis of functional activation patterns within the cerebellum (Stoodley and Schmahmann, 2009a) found converging evidence for activation in anterior lobe (lobule V) and lobules VI and VIII during sensorimotor tasks, and posterior lobe (lobules VI and VII) activation during language,

spatial, executive, working memory and affective tasks. Here we present an overview of studies that demonstrate cerebellar activation during sensorimotor, cognitive, and affective processing.

#### 3.1 Sensorimotor cerebellar activation

The somatotopic representations of the human body have been demonstrated using functional MRI during sensorimotor tasks (Bushara et al., 2001; Grodd et al., 2001, 2005; Nitschke et al., 1996; see also Takanashi et al., 2003; Thickbroom et al., 2003). These are reflected in a body map in the anterior lobe and lobule VI with a second representation in lobule VIII of the posterior lobe, corresponding well with electrophysiological studies in the cat (Snider and Eldred, 1951). Movement of the hand localizes to ipsilateral lobules V and VIII (Grodd et al., 2001); tactile stimulation of the hand activates lobule V ipsilaterally with a second area of activation in lobules VIIIB and IX (Bushara et al., 2001). Leg and foot sensorimotor representations are observed in lobules II and III (Nitschke et al., 1996), whereas orofacial movements activate paravermal anterior lobe regions extending into medial parts of lobule VI (Dresel et al., 2005; Urban et al., 2003). Our meta-analysis corroborated selected aspects of the somatotopy identified in these and other studies; activation patterns for sensorimotor tasks involving the right index finger were localized to the anterior lobe (lobule V), with a secondary focus in lobules VIIIA/B (Stoodley and Schmahmann, 2009a).

#### 3.2 Cerebellar activation during cognitive tasks

Activation of the cerebellum in cognitive tasks was first demonstrated in positron emission tomography (PET) studies of language (Petersen et al., 1998; Raichle et al., 1994). Subsequent evaluations showed cerebellar activation in a variety of nonmotor tasks including sensory processing (Gao et al., 1996), appreciation of timed intervals (Jueptner et al., 1995), anticipatory planning and prediction (shifting attention tasks) (Allen et al., 1997; though see Bischoff-Grethe et al., 2002), verbal working memory (Desmond et al., 1997), and mental imagery (Ryding et al., 1993). Since these early studies, cerebellar activation has been found consistently during language, working memory, visual spatial and executive function tasks.

Verbal fluency, verb-for-noun generation, semantic judgment, and word stem completion tasks reliably activate the cerebellum in healthy populations (Buckner et al., 1995; Desmond et al., 1998; Frings et al., 2006; Gurd et al., 2002, Herholz et al., 1996; Hubrich-Ungureanu et al., 2002; Lurito et al., 2000; McDermott et al., 2003; Noppeney and Price, 2002; Ojemann et al., 1998; Raichle et al., 1994; Schlosser et al., 1998; Seger et al., 2000; Tieleman et al., 2005; Xiang et al., 2003). These studies controlled for articulation or employed paradigms that did not require subjects to verbalize their responses, and found activation in the posterior lobe, including lobules VI and VII (Crus I/II). In particular, language-related tasks activate the right posterolateral cerebellum in right-handed individuals, in concert with left prefrontal regions (Buckner et al., 1995; Desmond et al., 1998; Fiez and Raichle, 1997; Gurd et al., 2002; Ojemann et al., 1998; Palmer et al., 2001; Petersen et al., 1998; Schlosser et al., 1998). Laterality of cerebellar activation varies according to cerebral hemisphere dominance for language - right cerebellar activation occurs during verbal fluency (word generation) and working memory tasks in right-handed subjects (Hubrich-Ungureanu et al., 2002; Jansen et al., 2005; Ziemus et al., 2007), whereas the left cerebellum activates during these tasks in left-handed subjects (Jansen et al., 2005). Our meta-analysis (Stoodley and Schmahmann, 2009a) provided further evidence that language-related activity is focused in lateral, posterior cerebellar regions, including lobules VI and Crus I/II. Notably, the cerebellar anterior lobe is not active when the motor components of speech (articulation) are excluded, although it has been argued that cerebellar activation during cognitive tasks reflects inner speech or subvocal rehearsal (e.g., see Ackermann et al., 2007).

Also reflecting these contralateral cerebro-cerebellar connections, cerebellar activation patterns during spatial tasks tend to be more left-lateralized, consistently involving posterior lobe regions, particularly lobule VI (Stoodley and Schmahmann, 2009a). This is exemplified by line bisection tasks that involve the right parietal cortex and left cerebellum (Fink et al., 2000). Mental rotation and spatial transformation tasks also tend to activate posterior regions in lobules VI / Crus I (e.g., Bonda et al., 1995; Jordan et al., 2001; Parsons et al., 1995; Vingerhoets et al., 2002; Zacks et al., 2002).

Working memory paradigms, such as the n-back task, activate bilateral regions of the cerebellar posterior lobe (Honey et al., 2000; LaBar et al., 1999; Tomasi et al., 2005; Valera et al., 2005). Chen and Desmond (2005a,b) have proposed that the superior cerebellum (lobules VI/ Crus I) is involved in the articulatory control aspect of this task while the inferior cerebellum (lobules VIIB/VIIIA) is important for phonological storage. Cerebellar posterior lobe activation is also found during executive function tasks, such as the Tower of London, random number generation and complex decision-making tasks (Blackwood et al., 2004; Daniels et al., 2003; Harrington et al., 2004; Jahanshahi et al., 2000; Schall et al., 2003), and tends to specifically involve regions within lobules VI/Crus I and VIIB on the left (Stoodley and Schmahmann, 2009a).

A consistent feature of the cerebellar activation by tasks of cognitive processing such as language, working memory, spatial and executive tasks is that it is located in the posterior lobe and does not involve the anterior lobe.

#### 3.3 Cerebellar regions active during affective processing

Functional imaging of affective / emotional processing in healthy controls also highlights posterior cerebellar regions. Viewing emotional vs. neutral images from the International Affective Picture Scale (IAPS; Lang et al., 2005) activates cerebellar regions in the posterior lobe, including lobules VI and VII (Bermpohl et al., 2006; George et al., 1993; Hofer et al., 2007; Lane et al., 1997; Lee et al., 2004; Paradiso et al., 1997, 1999, 2003; Takahashi et al., 2004). The act of identifying emotional intonation produces cerebellar activation in midline lobule VII and the lateral posterior hemisphere (lobule VI bilaterally and right Crus I) both during fMRI (Wildgruber et al., 2005) and PET imaging (Imaizumi et al., 1997).

Cerebellar vermis activation is seen in neuroimaging studies investigating panic (e.g., Reiman et al., 1989), sadness and grief (Beauregard et al., 1998; Gundel et al., 2003; Lane et al., 1997). Autonomic processing (Parsons et al., 2000), including the autonomic cardiovascular arousal that occurs during both exercise and mental arithmetic stressor tasks (Critchley et al., 2000), and air hunger (Evans et al., 2002) result in activation of posterior cerebellar regions in both the midline and lateral hemispheres. The cerebellum is also active during painful stimulation (Becerra et al., 1999; Borsook et al., 2007; Ploghaus et al., 1999; Singer et al., 2004) – anterior regions are activated by the experience of pain, whereas posterior regions are active during the anticipation of pain (Ploghaus et al., 1999). Further, different cerebellar regions are involved when processing one's own painful experience (posterior vermis) as opposed to experiencing empathy for another's pain (lobule VI; Singer et al., 2004). The activation of hemispheral lobule VI and vermal lobule VII is quite consistent across these studies of emotionally salient stimuli (Stoodley and Schmahmann, 2009a), and like the activation patterns seen within the cerebellum for cognitive tasks, the focus of the cerebellar activation varies according to the demands of the task. It is possible that hemispheric lobule VI and VII activation reflects more cognitive components of task performance (e.g., empathy), due to the connections of these regions with association cortices, and more "limbic" tasks (including autonomic processing) may particularly involve the posterior vermis, our putative limbic cerebellum.

#### 3.4 Functional neuroimaging summary

Data from neuroimaging studies in healthy subjects indicates that the anterior lobe, lobules VI and VIII are engaged in tasks involving overt motor processing (finger tapping, articulation) whereas lobules VI and VII activation is evoked during language, spatial tasks, executive function and affective processing. Recent studies of resting-state functional connectivity between the cerebellum and cerebral cortices support these findings, showing that activity in the anterior lobe and adjacent parts of lobule VI is correlated with sensorimotor regions of the cerebral cortex, as opposed to activity in lobule VII that correlates with association areas in the prefrontal cortex, posterior parietal region, and superior and middle temporal gyri (Habas et al., 2009; Krienen and Buckner, 2009).

# 4. Clinical findings

#### 4.1 Motor symptoms and anterior lobe damage

The cerebellar motor syndrome is most commonly characterized by impairment of balance and gait ataxia, limb dysmetria, dysarthria, and oculomotor disorders (Babinski, 1899; Holmes, 1939). The progressive motor disability that accompanies the neurodegenerative cerebellar ataxias in particular can be so prominent as to overwhelm other aspects of the clinical presentation, and may account for the long-held view that the cerebellum is purely a motor control device. The motor syndrome has an anatomical signature, however, as determined by studies of patients with focal cerebellar lesions.

Balance and gait impairment result from lesions of the anterior superior cerebellar vermis in alcoholic cerebellar degeneration (Baloh et al., 1986; Diener et al., 1984; Mauritz et al., 1979; Victor and Adams, 1953), and in children and adults with tumors involving the fastigial nucleus, anterior lobe vermal lobules I – III, and lobules VIII and IX of the posterior lobe (Ilg et al., 2008; Konczak et al., 2005; Schoch et al., 2006).

Lesion-deficit correlations in cerebellar stroke patients reveal that limb and gait ataxia are more strongly associated with stroke in superior cerebellar artery (SCA) territory than in the posterior inferior cerebellar artery (PICA) territory (Kase et al., 1993; Richter et al., 2007b; Tohgi et al., 1993). However, it is important to note that the SCA and PICA territories do not obey lobular boundaries. The SCA irrigates more anterior regions, but also lobules VI and Crus I, and the dorsal portion of the dentate nucleus (Schmahmann, Hurwitz, Luft and Hedley-Whyte in Schmahmann, 2000b; Tatu et al., 1996). The PICA irrigates more posterior regions, including lobule VIII and the ventral aspect of the dentate nucleus (Schmahmann, 2000b; Tatu et al., 1996). Voxel-based morphometric evaluation in 90 patients with cerebellar lesions (Schoch et al., 2006) showed significant correlations between scores on the International Cooperative Ataxia Rating Scale (ICARS; Trouillas et al., 1997) and damage to the anterior lobe, including lobules II-V, with some involvement of lobule VI of the posterior lobe, supporting the idea that the anterior lobe and lobule VI are involved in sensorimotor processing.

We have shown that there is a motor – nonmotor dichotomy in the clinical manifestations of patients in the acute and subacute stages following cerebellar stroke (Schmahmann et al., 2009b). We studied thirty-nine patients with infarction confined to the cerebellum and grouped them according to lesion location, which was determined by analysis of MRI or CT scans using the MRI Atlas of the Human Cerebellum (Schmahmann et al., 2000c). A modified and validated version of the ICARS (Modified ICARS, or MICARS; Storey et al., 2004; Schmahmann et al., 2009a) was used to show that subjects with anterior lobe involvement (n=20) had significantly higher MICARS scores (mean  $\pm$  standard deviation, 19.1  $\pm$  11.2) than subjects with damage confined to lobules VII-X (2.5  $\pm$  2.0; p < 0.0001), who scored within the normal range. Patients with strokes involving lobule VI experienced minimal motor impairment. In this study there

was no significant effect of nuclear involvement on MICARS scores. These findings showed that focal but sizeable cerebellar lesions do not necessarily result in motor deficits – a clinical test of the notion that there are regions within the human cerebellum that are neither necessary nor sufficient to support normal motor performance.

Dysarthria occurs when lesions involve anterior cerebellar areas irrigated by the SCA, including lobule VI (Ackermann et al., 1992; Amarenco and Hauw, 1990; Amarenco et al., 1991). Patients with infarction in the territory of the PICA and anterior inferior cerebellar arteries may also be dysarthric, but analysis of lesion location on MR reveals that the anterior lobe is consistently involved in these cases, particularly at the rostral paravermal region (Urban et al., 2003). This same area is activated in healthy controls by movements of the tongue and orofacial muscles (Urban et al., 2003).

These findings provide clinical support for the assertion that the cerebellar motor signs of ataxia, dysmetria and dysarthria do not always result from insult to the cerebellum, but rather the motor deficits are a consequence of injury to sensorimotor cerebellar regions located within the cerebellar anterior lobe and regions of lobule VI. The precise contribution to motor function of lobule VIII, the putative cerebellar second somatosensory area (Snider, 1950; Snider and Eldred, 1951; Snider and Stowell, 1944; Woolsey, 1950), remains to be shown.

#### 4.2 Cognitive and affective symptoms from posterior lobe damage

If damage to lobules VI and VII largely spare motor function, what are their functional roles? Clinical findings provide support for regional functional specialization in cerebellum of cognitive and affective processes, and they point to the posterior lobe, not the anterior lobe, as being critical in this regard (e.g., Exner et al., 2004; Schmahmann et al., 2009b; Schmahmann and Sherman, 1998; Tavano et al., 2007).

**4.2.1 Cognitive deficits after cerebellar damage**—The recognition of the cerebellar cognitive affective syndrome (CCAS; Schmahmann and Sherman, 1998) established the clinically relevant parameters of the nonmotor aspects of cerebellar function. This syndrome is characterized by a range of executive, visual-spatial, linguistic and affective deficits in patients with cerebellar damage. It was apparent from the outset that the CCAS occurs following lesions of the cerebellar posterior lobe but not the anterior lobe. This constellation of cognitive and neuropsychiatric impairments has been replicated in subsequent studies in adults and children, and the observation that the syndrome results from lesions of the cerebellar posterior lobe has also withstood scrutiny (Exner et al., 2004; Levisohn et al., 2000; Molinari et al., 2007b; Steinlin et al., 2003). One study (Neau et al., 2000) found no difference in cognitive scores between patients with SCA and PICA strokes, but this likely reflects the fact that SCA strokes rarely spare lobule VI (Schmahmann et al., 2009b; Tatu et al., 1996), which is activated by many cognitive paradigms in functional imaging studies (see Section 3, above).

A critical test of the concept of a sensorimotor-cognitive dichotomy in cerebellar organization is whether the CCAS occurs in the absence of motor impairment. In a study reporting impaired phonemic fluency in 19 patients with pathology restricted to the cerebellum, only three patients had substantial motor deficits (Leggio et al., 2000) – two had infarcts in the AICA territory, and one had a medulloblastoma. Further, language and cognitive difficulties can persist after cerebellar stroke, even after the cerebellar motor syndrome has resolved (Fabbro et al., 2004; Marien et al., 1996), and cognitive and affective symptoms can occur in the absence of motor difficulties (Paulus et al., 2004). In a study of children following surgery for cerebellar astrocytomas, neuropsychological deficits were present in all children, but only 60% had motor symptoms or signs (Aarsen et al., 2004). Further, in a study of adults with cerebellar damage, there was no correlation between neuropsychological measures and patients' motor skills

(Gottwald et al., 2003). Similarly, the small cerebellar volumes in very preterm babies correlate significantly with performance on cognitive measures, but not motor tasks (Allin et al., 2001). These observations add weight to the original evidence (Levisohn et al., 2000; Schmahmann and Sherman, 1998) that focal cerebellar lesions may result in cognitive and emotional deficits in the absence of the cerebellar motor syndrome.

Projections between the cerebral and cerebellar cortices are largely (though not exclusively) contralateral (Brodal, 1979), leading to the prediction that the right cerebellum is more concerned with linguistic processing, whereas the left cerebellar hemisphere is more relevant for spatial information. This prediction is supported by functional neuroimaging findings that language and spatial functions are lateralized within the cerebellum (see above), and clinical reports that language impairments such as impaired verbal fluency (Akshoomoff et al., 1992; Appollonio et al., 1993; Gasparini et al., 1999; Gebhart et al., 2002; Hassid, 1995; Leggio et al., 1995, <sup>2000</sup>; Levisohn et al., 2000; Molinari et al., 1997; Richter et al., 2007b; Riva and Giorgi, 2000; Schmahmann and Sherman, 1998) and agrammatism (Ackermann et al., 2004; Kalashnikova et al., 2005; Marien et al., 2001; Schmahmann and Sherman, 1998; Silveri et al., 1994; Zettin et al., 1997) generally arise following right cerebellar hemisphere lesions. In contrast, visual-spatial difficulties are more likely to occur after left cerebellar damage (see Botez-Marquard et al., 1994; Fiez et al., 1992; Gebhart et al., 2002; Gottwald et al., 2004; Gross-Tsur et al., 2006; Hokkanen et al., 2006; Levisohn et al., 2000; Riva and Giorgi, 2000; Scott et al., 2001; Wallesch and Horn, 1990), although these findings are less consistent than the link between the right posterolateral cerebellum and language.

The suggestion that language problems are primarily due to motor (articulatory) impairment is not supported by patient studies. We have found that patients with cerebellar degeneration show poorer performance on verbal fluency and word stem completion tasks even when the effect of their slower articulation speed is accounted for (Stoodley and Schmahmann, 2009b). Our results are in agreement with several reports that cerebellar patients are impaired on verbal but not semantic fluency (see Brandt et al., 2004; Leggio et al., 2000), tasks which have equivalent motor demands but are thought to tap different processing streams (see Borowsky et al., 2006).

Some studies have failed to demonstrate that cerebellar patients have language or spatial deficits. One group found no difficulties on a verb generation task in adults with cerebellar degeneration (Richter et al., 2004) and stroke (Richter et al., 2007a), or in children following removal of cerebellar tumors (Frank et al., 2007; Richter et al., 2005b). Other studies have shown preserved learning on a verb generation task in cerebellar patients (Helmuth et al., 1997), and absence of language difficulties in children (Frank et al., 2007; Richter et al., 2007b) or adults with cerebellar damage (Gomez-Beldarrain et al., 1997; Richter et al., 2007b). In addition, spatial deficits have not consistently been observed in patients with cerebellar lesions (e.g., Appollonio et al., 1993; Dimitrov et al., 1996; Frank et al., 2007; Gomez-Beldarrain et al., 1997; Richter et al., 2005b). It is possible that these negative findings may be accounted for by location of the cerebellar injury, as most studies make group comparisons between patients and controls without sub-grouping patients according to lesion location.

**4.2.2 Affective processes after cerebellar damage**—The dysregulation of affect noted in the CCAS included hypometric symptoms such as passivity, blunting of affect, and withdrawal on the one hand, and hypermetric emotional lability, disinhibition and inappropriate behavior on the other; these could cycle rapidly in the same person, or indeed coexist simultaneously (Schmahmann and Sherman, 1998). Children surviving surgical excision of cerebellar tumors show a range of abnormal affective symptoms and personality changes when the lesions include damage to the vermis, whereas children without extensive vermal damage

do not demonstrate emotional dysregulation (Levisohn et al., 2000). Vermis damage following cerebellar tumor removal is associated with postoperative mutism that evolves into speech and language disorders and behavioral disturbances (Catsman-Berrevoets et al., 1999; Ozgur et al., 2006; Pollack et al., 1995; Riva and Giorgi, 2000), including apparent increased thoughtfulness, anxiety and aggression (Richter et al., 2005a), with children demonstrating evidence of both hyperspontaneous, disinhibited behavior, and hypospontaneous, flattened affect (Aarsen et al., 2004). Malformations and agenesis of the posterior vermis are associated with a range of cognitive impairments and emotional symptoms (Chheda et al., 2002; Tavano et al., 2007), and preterm infants with vermal damage have behavioral profiles indicative of pervasive developmental disorder and significant scores on autism screening questionnaires (Limperopoulos et al., 2007). These posterior vermal regions are also among the brain areas showing structural differences in autism spectrum disorders (Bauman and Kemper, 2005; Courchesne et al., 1988; Penn, 2006).

The posterior vermis is implicated in the genesis of affective symptoms in adults with cerebellar stroke (Paulus et al., 2004), and pathological laughing and crying is noted in patients with cerebellar pathology from stroke (Parvizi et al., 2001), tumors (Famularo et al., 2007), and multiple system atrophy – cerebellar type (Parvizi et al., 2007; Parvizi and Schiffer, 2007). Clinical evaluation of a series of patients with cerebellar disorders designed to further elucidate the nature of the affective dysregulation in the CCAS allowed the identification of five domains of impairments (Schmahmann et al., 2007b). These were categorized as disorders of attentional control, emotional control, autism spectrum, psychosis spectrum and social skill set. Within each of these domains, we recognized evidence of both positive (overshoot/hypermetria) and negative (undershoot/hypometria) symptoms of the affective dysmetria.

This wealth of evidence from contemporary studies in patients indicating that the cerebellar vermis is engaged in the modulation of emotional processing provides support for the clinical relevance of cerebellar-limbic connections, and is in agreement with earlier clinical (Heath et al., 1979) and electrophysiological studies (Nashold and Slaughter, 1969) in patients that led to the first indication of the cerebellum as an "emotional pacemaker" (Heath, 1977). The role of the posterior vermis as the substrate for the putative limbic cerebellum is further substantiated by the finding that patients with cerebellar stroke involving vermis or paravermian regions (Figure 1 in Turner et al., 2007) have increased PET activation in prefrontal regions and decreased activation in limbic structures in response to unpleasant stimuli, and by the observation that the posterior vermis shows activation in substance abusers during reward-related tasks (Anderson et al., 2006).

#### 4.3 Clinical summary

Data from clinical populations provide evidence that the cerebellar motor syndrome results from lesions principally affecting the anterior lobe, whereas cognitive deficits occur following posterior lobe damage. Additionally, converging lines of data suggest that the posterior vermis is a critical substrate for neuropsychiatric impairments.

# 5. Summary and Future directions

The results of investigations across different disciplines in neuroscience indicate that there is a level of organization in the cerebellum such that sensorimotor control is topographically separate from cognitive and emotional regulation. This new understanding of the cerebellum represents a major departure from conventional wisdom. Given the available evidence, we conclude that the anterior lobe and parts of medial lobule VI, together with lobule VIII of the posterior lobe and the interpositus nuclei constitute the *sensorimotor cerebellum*. Lobule VII and parts of lobule VI, which together with the ventral part of the dentate nucleus has expanded massively in the human, constitute the anatomical substrate of the *cognitive cerebellum*. The

Stoodley and Schmahmann

*limbic cerebellum* appears to have an anatomical signature in the fastigial nucleus and the cerebellar vermis, particularly the posterior vermis. Little is known of the possible cognitive role of lobule IX, although early fcMRI data provide some insights into its potential incorporation into the default mode network (Habas et al., 2009). Lobule X remains an essential node in the vestibular system. This functional heterogeneity, determined by functional imaging, physiological/behavioral studies, and clinical observations, is matched by the intricate connectional heterogeneity between different cerebellar regions and the spinal cord, brainstem and cerebral cortex. Further identification of the precise arrangement within the cerebellum of the multiple different aspects of cognitive and emotional processing is the focus of ongoing investigations.

This wider role of the cerebellum in cognition, emotion, social intelligence and mental health may be viewed within the context of the anatomical substrates that constitute the distributed neural circuits subserving all domains of neurological function. The demonstration across modalities that the cerebellum is incorporated into the neural circuits governing many behaviors, and not only motor control, begs the question as to what it is the cerebellum contributes to these behaviors. This important question is discussed elsewhere (see Schmahmann, 1997; Schmahmann and Pandya, 2008), but the question itself is predicated on the focus of the present report, namely, the recognition that there are indeed distinct cerebrocerebellar loops linked with motor, cognitive, and emotion circuits, and that this anatomical arrangement leads to organization within the cerebellum that is functionally and clinically relevant.

A number of avenues of investigation are available to test the hypothesis that there are separate, topographically-organized cerebellar subsystems involved in processing sensorimotor, cognitive and affective information. Advances in imaging technologies hold promise for defining the structural and functional anatomy of the cerebrocerebellar loops in humans. For example, diffusion tensor imaging (Ramnani et al., 2006) and diffusion spectrum imaging (Granziera et al., 2009) have the potential to elucidate details of these cerebrocerebellar pathways. Functional connectivity analyses (Allen et al., 2005; Booth et al., 2007; Habas et al., 2009; Honey et al., 2005; Krienen and Buckner, 2009) and magnetoencephalograpy (Kujala et al., 2007) make it possible to examine functional relationships between cerebellar and cerebral cortical activity; already these techniques suggest that the cerebellum contributes to the functional networks underlying cognitive tasks such as reading (Kujala et al., 2007). Functional MRI can be used to examine topography within the cerebellum by studying cerebellar activation during a range of different tasks within individuals to determine whether the motor-nonmotor dichotomy, and the patterns of activity suggested by previous studies, can be seen at an individual level.

# Acknowledgments

This work was supported in part by R01 MH067980, the Birmingham Foundation, and a Fund for Medical Discovery Award to CJS from the Executive Committee on Research of Massachusetts General Hospital.

#### References

- Aarsen F, Dongen HV, Paquier P, Mourik MV, Catsman-Berrevoets C. Long-term sequelae in children after cerebellar astrocytoma surgery. Neurology 2004;62:1311–1316. [PubMed: 15111667]
- Aas JE, Brodal P. Demonstration of topographically organized projections from the hypothalamus to the pontine nuclei: An experimental anatomical study in the cat. Journal of Comparative Neurology 1988;268:313–328. [PubMed: 3360991]
- Ackermann H, Mathiak K, Ivry RB. Temporal organization of "Internal speech" As a basis for cerebellar modulation of cognitive functions. Behavioral and Cognitive Neuroscience Reviews 2004;3:14–22. [PubMed: 15191639]

- Ackermann H, Mathiak K, Riecker A. The contribution of the cerebellum to speech production and speech perception: clinical and functional imaging data. Cerebellum 2007;6:202–213. [PubMed: 17786816]
- Ackermann H, Vogel M, Petersen D, Poremba M. Speech deficits in ischaemic cerebellar lesions. Journal of Neurology 1992;239:223–227. [PubMed: 1597689]
- Akkal D, Dum RP, Strick PL. Supplementary motor area and presupplementary motor area: Targets of basal ganglia and cerebellar output. Journal of Neuroscience 2007;27:10659–10673. [PubMed: 17913900]
- Akshoomoff NA, Courchesne E, Press GA, Iragui V. Contribution of the cerebellum to neuropsychological functioning: Evidence from a case of cerebellar degenerative disorder. Neuropsychologia 1992;30:315–328. [PubMed: 1603296]
- Allen G, Buxton R, Wong E, Courchesne E. Attentional activation of the cerebellum independent of motor involvement. Science 1997;275:1940–1943. [PubMed: 9072973]
- Allen G, McColl R, Barnard H, Ringe W, Fleckenstein J, Cullum C. Magnetic resonance imaging of cerebellar-prefrontal and cerebellar parietal functional connectivity. NeuroImage 2005;28:39–48. [PubMed: 16023375]
- Allen GI, Tsukahara N. Cerebrocerebellar communication systems. Physiological Review 1974;54:957–1006.
- Allin M, Matsumoto H, Santhouse A, Nosarti C, AlAsady M, Stewart A, Rifkin L, Murray R. Cognitive and motor function and the size of the cerebellum in adolescents born very pre-term. Brain 2001;124:60–66. [PubMed: 11133787]
- Amarenco P, Chevrie-Muller C, Roullet E, Bousser M-G. Paravermal infarct and isolated cerebellar dysarthria. Annals of Neurology 1991;30:211–213. [PubMed: 1897913]
- Amarenco P, Hauw JJ. Cerebellar infarction in the territory of the superior cerebellar artery: A clinicopathologic study of 33 cases. Neurology 1990;40:1383–1390. [PubMed: 2392223]
- Anderson C, Maas L, Frederick B, Bendor J, Spencer T, Livni E, Lukas S, Fischman A, Madras B, Renshaw P, Kaufman M. Cerebellar vermis involvement in cocaine-related behaviors. Neuropsychopharmacology 2006;31:1318–1326. [PubMed: 16237382]
- Appollonio IM, Grafman J, Schwartz V, Massaquoi S, Hallett M. Memory in patients with cerebellar degeneration. Neurology 1993;43:1536–1544. [PubMed: 8351008]
- Azizi SA. And the olive said to the cerebellum: Organization and functional significance of the olivocerebellar system. The Neuroscientist 2007;13:616–625. [PubMed: 17911222]
- Babb TL, Mitchell AG Jr. Crandall PH. Fastigiobulbar and dentatothalamic influences on hippocampal cobalt epilepsy in the cat. Electroencephalography and Clinical Neurophysiology 1974;36:141–154. [PubMed: 4129626]
- Babinski J. De l'asynergie cerebelleuse. Revue Neurologique 1899;7:806-816.
- Baillieux H, DeSmet H, Paquier P, DeDeyn P, Marien P. Cerebellar neurocognition: Insights from the bottom of the brain. Clinical Neurology and Neurosurgery 2008;110:763–773. [PubMed: 18602745]
- Baloh R, Yee R, Honrubia V. Late cortical cerebellar atrophy. Brain 1986;109:159–180. [PubMed: 3484651]
- Bauman ML, Kemper TL. Neuroanatomic observations of the brain in autism: A review and future directions. International Journal of Developmental Neuroscience 2005;23:183–187. [PubMed: 15749244]
- Beauregard M, Leroux JM, Bergman S, Arzoumanian Y, Beaudoin G, Bourgouin P, Stip E. The functional neuroanatomy of major depression: An fMRI study using an emotional activation paradigm. Neuroreport 1998;9:3253–3258. [PubMed: 9831460]
- Becerra LR, Breiter HC, Stojanovic M, Fishman S, Edwards A, Comite AR, Gonzalez RG, Borsook D. Human brain activation under controlled thermal stimulation and habituation to noxious heat: An fMRI study. Magnetic Resonance in Medicine 1999;41:1044–1057. [PubMed: 10332889]
- Beldarrain MG, Garcia-Monco JC, Quintana JM, Llorens V, Rodeno E. Diaschisis and neuropsychological performance after cerebellar stroke. European Neurology 1997;37:82–89. [PubMed: 9058062]
- Berman, AJ. Amelioration of aggression: Response to selective cerebellar lesions in the rhesus monkey. In: Schmahmann, JD., editor. The cerebellum and cognition. International Review of Neurobiology. Vol. 41. Academic Press; San Diego: 1997. p. 111-119.

- Bermpohl F, Pascual-Leone A, Amedi A, Merabet LB, Fregni F, Gaab N, Alsop D, Schlaug G, Northoff G. Dissociable networks for the expectancy and perception of emotional stimuli in the human brain. NeuroImage 2006;30:588–600. [PubMed: 16275018]
- Bischoff-Grethe A, Ivry RB, Grafton ST. Cerebellar involvement in response reassignment rather than attention. Journal of Neuroscience 2002;22:546–553. [PubMed: 11784801]
- Blackwood N, Ffytche D, Simmons A, Bentall R, Murray R, Howard R. The cerebellum and decision making under uncertainty. Brain Research Cognitive Brain Research 2004;20:46–53. [PubMed: 15130588]
- Bobee S, Mariette E, Tremblay-Leveau H, Caston L. Effects of early midline cerebellar lesion on cognitive and emotional functions in the rat. Behavioural Brain Research 2000;112:107–117. [PubMed: 10862941]
- Bolk, L. Das cerebellum der saugetiere. Fischer; Jena: 1906.
- Bonda E, Petrides M, Frey S, Evans A. Neural correlates of mental transformations of the body-in-space. Proceedings of the National Academy of Sciences U S A 1995;92:11180–11184.
- Booth J, Wood L, Lu D, Houk J, Bitan T. The role of the basal ganglia and cerebellum in language processing. Brain Research 2007;1133:136–144. [PubMed: 17189619]
- Borowsky R, Cummine J, Owen WJ, Friesen CK, Shih F, Sarty GE. FMRI of ventral and dorsal processing streams in basic reading processes: Insular sensitivity to phonology. Brain Topography 2006;18:233– 239. [PubMed: 16845597]
- Borsook D, Moulton EA, Schmidt KF, Becerra LR. Neuroimaging revolutionizes therapeutic approaches to chronic pain. Molecular Pain 2007;3:25. [PubMed: 17848191]
- Botez-Marquard T, Leveille J, Botez M. Neuropsychological functioning in unilateral cerebellar damage. Canadian Journal of Neurological Sciences 1994;21:353–357.
- Brandt J, Leroi I, O'Hearn E, Rosenblatt A, Margolis RL. Cognitive impairments in cerebellar degeneration: A comparison with Huntington's disease. Journal of Neuropsychiatry and Clinical Neuroscience 2004;16:176–184.
- Brodal, A. Neurological anatomy in relation to clinical medicine. Oxford University Press; New York and Oxford: 1981.
- Brodal P. The corticopontine projection in the rhesus monkey. Origin and principles of organization. Brain 1978;101:251–283. [PubMed: 96910]
- Brodal P. The pontocerebellar projection in the rhesus monkey: An experimental study with retrograde axonal transport of horseradish peroxidase. Neuroscience 1979;4:193–208. [PubMed: 106327]
- Brodal P, Bjaali J, Aas J. Organization of cingulo-ponto-cerebellar connections in the cat. Anatomy and Embryology (Berlin) 1991;184:245–254.
- Brodmann, K. Vergleichende lokalisationslehre der grosshirnrinde in ihren prinzipien dargestellt auf grund des zellenbaues (Comparative localization studies in the brain cortex, its fundamentals represented on the basis of its cellular architecture). Verlag; Leipzig: 1909.
- Buckner RL, Petersen SE, Ojemann JG, Miezin FM, Squire LR, Raichle ME. Functional anatomical studies of explicit and implicit memory retrieval tasks. Journal of Neuroscience 1995;15:12–29. [PubMed: 7823123]
- Bushara K, Wheat J, Khan A, Mock B, Turski P, Sorenson J, Brooks BR. Multiple tactile maps in the human cerebellum. Neuroreport 2001;12:2483–2486. [PubMed: 11496134]
- Carpenter MB, Hanna GR. Fiber projections from the spinal trigeminal nucleus in the cat. Journal of Comparative Neurology 1961;117:117–131. [PubMed: 13876785]
- Catsman-Berrevoets C, Van Dongen H, Mulder P, Paz y Geuze D, Paquier P, Lequin M. Tumour type and size are high risk factors for the syndrome of 'cerebellar' mutsim and subsequent dysarthria. Journal of Neurology, Neurosurgery and Psychiatry 1999;67:755–757.
- Chen S, Desmond J. Cerebrocerebellar networks during articulatory rehearsal and verbal working memory tasks. NeuroImage 2005a;24:332–338. [PubMed: 15627576]
- Chen S, Desmond J. Temporal dynamics of cerebro-cerebellar network recruitment during a cognitive task. Neuropsychologia 2005b;43:1227–1237. [PubMed: 15949507]
- Chheda M, Sherman JC, Schmahmann JD. Neurologic, psychiatric and cognitive manifestations in cerebellar agenesis. Neurology 2002;58(Supplement 3):356.

- Courchesne E, Yeung-Courchesne R, Press G, Hesselink J, Jernigan T. Hypoplasia of cerebellar vermal lobules VI and VII in autism. New England Journal of Medicine 1988;318:1349–1354. [PubMed: 3367935]
- Critchley HD, Corfield DR, Chandler MP, Mathias CJ, Dolan RJ. Cerebral correlates of autonomic cardiovascular arousal: A functional neuroimaging investigation in humans. Journal of Physiology 2000;523(Pt 1):259–270. [PubMed: 10673560]
- Daniels C, Witt K, Wolff S, Jansen O, Deuschl G. Rate dependency of the human cortical network subserving executive functions during generation of random number series--a functional magnetic resonance imaging study. Neuroscience Letters 2003;345:25–28. [PubMed: 12809980]
- Desmond JE, Gabrieli JD, Wagner AD, Ginier BL, Glover GH. Lobular patterns of cerebellar activation in verbal working-memory and finger-tapping tasks as revealed by functional MRI. Journal of Neuroscience 1997;17:9675–9685. [PubMed: 9391022]
- Desmond JE, Gabrieli JDE, Glover GH. Dissociation of frontal and cerebellar activity in a cognitive task: Evidence for a distinction between selection and search. NeuroImage 1998;7:368–376. [PubMed: 9626676]
- Devinsky O, Morrell MJ, Vogt BA. Contributions of anterior cingulate cortex to behaviour. Brain 1995;118:279–306. [PubMed: 7895011]
- Diener H-C, Dichgans J, Bacher M, Guschlbauer B. Characteristic alteration of long-loop 'reflexes' in patients with Friedrich's disease and late atrophy of the cerebellar anterior lobe. Journal of Neurology, Neurosurgery and Psychiatry 1984;47:679–685.
- Dietrichs E. Cerebellar autonomic function: Direct hypothalamocerebellar pathway. Science 1984;223:591–593. [PubMed: 6198719]
- Dimitrov M, Grafman J, Kosseff P, Wachs J, Alway D, Higgins J, Litvan I, Lou JS, Hallett M. Preserved cognitive processes in cerebellar degeneration. Behavioural Brain Research 1996;79:131–135. [PubMed: 8883824]
- Dow R. The evolution and anatomy of the cerebellum. Biological Reviews 1942;17:179-220.
- Dow R. Some novel concepts of cerebellar physiology. Mt. Sinai Journal of Medicine (NY) 1974;41:103– 119.
- Dresel C, Castrop F, Haslinger B, Wohlschlaeger AM, Hennenlotter A, Ceballos-Baumann AO. TC functional neuroanatomy of coordinated orofacial movements: Sparse sampling fMRI of whistling. NeuroImage 2005;28:588–597. [PubMed: 16084116]
- Evans KC, Banzett RB, Adams L, McKay L, Frackowiak RS, Corfield DR. Bold fMRI identifies limbic, paralimbic, and cerebellar activation during air hunger. Journal of Neurophysiology 2002;88:1500– 1511. [PubMed: 12205170]
- Exner C, Weniger G, Irle E. Cerebellar lesions in the PICA but not SCA territory impair cognition. Neurology 2004;63:2132–2135. [PubMed: 15596762]
- Fabbro F, Tavano A, Corti S, Bresolin N, De Fabritiis P, Borgatti R. Long-term neuropsychological deficits after cerebellar infarctions in two young adult twins. Neuropsychologia 2004;42:536–545. [PubMed: 14728925]
- Famularo G, Corsi F, Minisola G, Simone CD, Nicotra G. Cerebellar tumour presenting with pathological laughter and gelastic syncope. European Journal of Neuroscience 2007;14:940–943.
- Fiez J, Petersen S, Cheney M, Raichle M. Impaired non-motor learning and error detection associated with cerebellar damage: A single case study. Brain 1992;115:155–178. [PubMed: 1559151]
- Fiez, J.; Raichle, M. Linguistic processing. In: Schmahmann, J., editor. The cerebellum and cognition. International Review of Neurobiology. Vol. 47. Academic Press; San Diego: 1997. p. 233-254.
- Fink GR, Marshall JC, Shah NJ, Weiss PH, Halligan PW, Grosse-Ruyken M, Ziemons K, Zilles K, Freund HJ. Line bisection judgments implicate right parietal cortex and cerebellum as assessed by fMRI. Neurology 2000;54:1324–1331. [PubMed: 10746605]
- Frank B, Schoch B, Richter S, Frings M, Karnath HO, Timmann D. Cerebellar lesion studies of cognitive function in children and adolescents - limitations and negative findings. Cerebellum 2007;6:242– 253. [PubMed: 17786821]
- Frings M, Dimitrova A, Schorn C, Elles H-G, Hein-Kropp C, Gizewski E, Diener H, Timmann D. Cerebellar involvement in verb generation: An fMRI study. Neuroscience Letters 2006;409:19–23. [PubMed: 17046160]

- Gao J-H, Parsons L, Bower J, Xiong J, Li J, Fox P. Cerebellum implicated in sensory acquisition and discrimination rather than motor control. Science 1996;272:545–547. comment 482-483. [PubMed: 8614803]
- Gasparini M, DiPiero V, Ciccarelli O, Cacioppo MM, Pantano P, Lenzi GL. Linguistic impairment after right cerebellar stroke: A case report. European Journal of Neurology 1999;6:353–356. [PubMed: 10210918]
- Gebhart AL, Petersen SE, Thach WT. Role of the posterolateral cerebellum in language. Annals of the New York Academy of Sciences 2002;978:318–333. [PubMed: 12582063]
- George MS, Ketter TA, Gill DS, Haxby JV, Ungerleider LG, Herscovitch P, Post RM. Brain regions involved in recognizing facial emotion or identity: An oxygen-15 pet study. Journal of Neuropsychiatry and Clinical Neuroscience 1993;5:384–394.
- glickstein, m; gerrits, n; kralj-hans, i; mercier, b; stein, j; voogd, j. Visual pontocerebellar projections in the macaque. Journal of Comparative Neurology 1994;349:51–72. [PubMed: 7852626]
- Gomez-Beldarrain M, Garcia-Monco J, Quintana J, Llorens V, Rodeno E. Diaschisis and neuropsychological performance after cerebellar stroke. European Neurology 1997;37:82–89. [PubMed: 9058062]
- Gottwald B, Mihajlovic Z, Wilde B, Mehdorn HM. Does the cerebellum contribute to specific aspects of attention? Neuropsychologia 2003;41:1452–1460. [PubMed: 12849763]
- Gottwald B, Wilde B, Mihajlovic Z, Mehdorn H. Evidence for distinct cognitive deficits after focal cerebellar lesions. Journal of Neurology, Neurosurgery and Psychiatry 2004;75:1124–1131.
- Granziera C, Schmahmann J, Hadjikhani N, Meyer H, Meuli R, Wedeen V, Krueger G. Diffusion spectrum imaging shows the structural basis of functional cerebellar circuits in the human cerebellum in vivo. PLoS One Apr 2;2009 4:e5101. Epub. [PubMed: 19340289]
- Grodd W, Hulsmann E, Ackermann H. Functional MRI localizing in the cerebellum. Neurosurgery Clinics of North America 2005;16:77–99. [PubMed: 15561530]
- Grodd W, Hulsmann E, Lotze M, Wildgruber D, Erb M. Sensorimotor mapping of the human cerebellum: fMRI evidence of somatotopic organization. Human Brain Mapping 2001;13:55–73. [PubMed: 11346886]
- Gross-Tsur V, Ben-Bashat D, Shalev RS, Levav M, Sira LB. Evidence of a developmental cerebellocerebral disorder. Neuropsychologia 2006;44:2569–2572. [PubMed: 16777149]
- Gundel H, O'Connor MF, Littrell L, Fort C, Lane RD. Functional neuroanatomy of grief: An fMRI study. American Journal of Psychiatry 2003;160:1946–1953. [PubMed: 14594740]
- Gurd JM, Amunts K, Weiss PH, Zafiris O, Zilles K, Marshall JC, Fink GR. Posterior parietal cortex is implicated in continuous switching between verbal fluency tasks: An fMRI study with clinical implications. Brain 2002;125:1024–1038. [PubMed: 11960893]
- Habas C, Kamdar N, Nguyen, Prater K, Beckmann CF, Menon V, Greicius MD. Distinct cerebellar contributions to intrinsic connectivity networks. Journal of Neuroscience 2009;29:8586–8594. [PubMed: 19571149]
- Haines DE, Dietrichs E. An HRP study of hypothalamo-cerebellar and cerebello-hypothalamic connections in squirrel monkey (Saimiri sciureus). Journal of Comparative Neurology 1984;229:559–575. [PubMed: 6209312]
- Harrington DL, Boyd LA, Mayer AR, Sheltraw DM, Lee RR, Huang M, Rao SM. Neural representation of interval encoding and decision making. Brain Research Cognitive Brain Research 2004;21:193– 205. [PubMed: 15464351]
- Hartmann-von Monakow K, Akert K, Kunzle H. Projection of precentral, premotor and prefrontal cortex to the basilar pontine grey and to nucleus reticularis tegmenti pontis in the monkey (Macaca fascicularis). Schweizer Archiv fur Neurologie, Neurochirugie und Psychiatrie 1981;129:189–208.
- Hassid EI. A case of language dysfunction associated with cerebellar infarction. Journal of Neurologic Rehabilitation 1995;9:157–160.
- Heath RG. Modulation of emotion with a brain pacemaker: Treatment for intractable psychiatric illness. Journal of Nervous and Mental Disorders 1977;165:300–317.
- Heath RG, Dempesy CW, Fontana CJ, Myers WA. Cerebellar stimulation: Effects on septal region, hippocampus, and amygdala of cats and rats. Biological Psychiatry 1978;13:501–529. [PubMed: 728506]

- Heath RG, Franklin D, Shraberg D. Gross pathology of the cerebellum in patients diagnosed and treated as functional psychiatric disorders. Journal of Nervous and Mental Disease 1979;167:585–592. [PubMed: 573778]
- Helmuth LL, Ivry RB, Shimizu N. Preserved performance by cerebellar patients on tests of word generation, discrimination learning, and attention. Learning and Memory 1997;3:456–474. [PubMed: 10456111]
- Herholz K, Thiel A, Wienhard K, Pietrzyk U, von Stockhausen HM, Karbe H, Kessler J, Bruckbauer T, Halber M, Heiss WD. Individual functional anatomy of verb generation. NeuroImage 1996;3:185– 194. [PubMed: 9345489]
- Hesslow G. Correspondence between climbing fibre input and motor output in eyeblink-related areas in cat cerebellar cortex. Journal of Physiology 1994;476:229–244.
- Hofer A, Siedentopf CM, Ischebeck A, Rettenbacher MA, Verius M, Felber S, Wolfgang Fleischhacker W. Sex differences in brain activation patterns during processing of positively and negatively valenced emotional words. Psychological Medicine 2007;37:109–119. [PubMed: 17038205]
- Hokkanen LS, Kauranen V, Roine RO, Salonen O, Kotila M. Subtle cognitive deficits after cerebellar infarcts. European Journal of Neurology 2006;13:161–170. [PubMed: 16490047]
- Holmes G. The cerebellum of man. Brain 1939;62:1-30.
- Honey G, Bullmore E, Sharma T. Prolonged reaction time to a verbal working memory task predicts increased power of posterior parietal cortical activation. NeuroImage 2000;12:495–503. [PubMed: 11034857]
- Honey G, Pomeral-Clotet E, Honey R, McKenna PJ, Bullmore E, Fletcher PC. Functional dysconnectivity in schizophrenia associated with attentional modulation of motor function. Brain 2005;128:2597– 2611. [PubMed: 16183659]
- Hoover JE, Strick PL. The organization of cerebellar and basal ganglia outputs to primary motor cortex as revealed by retrograde transneuronal transport of herpes simplex virus type 1. Journal of Neuroscience 1999;19:1446–1463. [PubMed: 9952421]
- Hubrich-Ungureanu P, Kaemmerer N, Henn F, Braus D. Lateralized organization of the cerebellum in a silent verbal fluency task: A functional magnetic resonance imaging study in healthy volunteers. Neuroscience Letters 2002;319:91–94. [PubMed: 11825678]
- Ikeda M. Projections from the spinal and the principal sensory nuclei of the trigeminal nerve to the cerebellar cortex in the cat, as studied by retrograde transport of horseradish peroxidase. Journal of Comparative Neurology 1979;184:567–585. [PubMed: 422757]
- Ilg W, Giese MA, Gizewski ER, Schoch B, Timmann D. The influence of focal cerebellar lesions on the control and adaptation of gait. Brain 2008;131:2913–2927. [PubMed: 18835866]
- Imaizumi S, Mori K, Kiritani S, Kawashima R, Sugiura M, Fukuda H, Itoh K, Kato T, Nakamura A, Hatano K, Kojima S, Nakamura K. Vocal identification of speaker and emotion activates different brain regions. Neuroreport 1997;8:2809–2812. [PubMed: 9295122]
- Ito, M. The cerebellum and neural control. Raven Press; New York: 1984.
- Jahanshahi M, Dirnberger G, Fuller R, Frith CD. The role of the dorsolateral prefrontal cortex in random number generation: A study with positron emission tomography. NeuroImage 2000;12:713–725. [PubMed: 11112403]
- Jansen A, Floel A, Randenborgh JV, Konrad C, Rotte M, Forster A-F, Deppe M, Knecht S. Crossed cerebro-cerebellar language dominance. Human Brain Mapping 2005;24:165–172. [PubMed: 15486988]
- Jordan K, Heinze H-J, Lutz K, Kanowski M, Jancke L. Cortical activations during the mental rotation of different visual objects. NeuroImage 2001;13:143–152. [PubMed: 11133317]
- Jueptner M, Rijntjes M, Weiller C, Faiss J, Timman D, Mueller S, Diener H. Localization of a cerebellar timing process using PET. Neurology 1995;45:1540–1545. [PubMed: 7644055]
- Kalashnikova LA, Zueva YV, Pugacheva OV, Korsakova NK. Cognitive impairments in cerebellar infarcts. Neuroscience and Behavioral Physiology 2005;35:773–779. [PubMed: 16132255]
- Kase CS, Norrving B, Levine SR, Babikian VL, Chodosh EH, Wolf PA, Welch KM. Cerebellar infarction: Clinical and anatomic observations in 66 cases. Stroke 1993;24:76–83. [PubMed: 8418555]
- Kelly R, Strick P. Cerebellar loops with motor cortex and prefrontal cortex. Journal of Neuroscience 2003;23:8432–8444. [PubMed: 12968006]

- Konczak J, Schoch B, Dimitrova A, Gizewski E, Timmann D. Functional recovery of children and adolescents after cerebellar tumour resection. Brain 2005;128:1428–1441. [PubMed: 15659424]
- Krienen FM, Buckner RL. Segregated fronto-cerebellar circuits revealed by intrinsic functional connectivity. Cerebral Cortex 2009;19:2485–2497. [PubMed: 19592571]
- Kujala J, Pammer K, Cornelissen P, Roebroeck A, Formisano E, Salmelin R. Phase coupling in a cerebrocerebellar network at 8-13 Hz during reading. Cerebral Cortex 2007;17:1476–1485. [PubMed: 16926241]
- LaBar KS, Gitelman DR, Parrish TB, Mesulam M. Neuroanatomic overlap of working memory and spatial attention networks: A functional MRI comparison within subjects. NeuroImage 1999;10:695–704. [PubMed: 10600415]
- Lane RD, Reiman EM, Bradley MM, Lang PJ, Ahern GL, Davidson RJ, Schwartz GE. Neuroanatomical correlates of pleasant and unpleasant emotion. Neuropsychologia 1997;35:1437–1444. [PubMed: 9352521]
- Lang, P.; Bradley, M.; Cuthbert, B. International affective picture system (IAPS): Affective ratings of pictures and instruction manual. University of Florida; Gainsville, FL: 2005. Technical Report A-6
- Larsell, O.; Jansen, J. The comparative anatomy and histology of the cerebellum. The human cerebellum, cerebellar connections, and cerebellar cortex. The University of Minnesota Press; Minneapolis: 1972.
- Lee G, Meador K, Loring D, Allison J, Brown W, Paul L, Pillai J, Lavin T. Neural substrates of emotion as revealed by functional magnetic resonance imaging. Cognitive and Behavioral Neurology 2004;17:9–17. [PubMed: 15209221]
- Leggio M, Silveri M, Petrosini L, Molinari M. Phonological grouping is specifically affected in cerebellar patients: A verbal fluency study. Journal of Neurology, Neurosurgery and Psychiatry 2000;69:102–106.
- Leggio M, Solida A, Silveri M, Gainotti G, Molinari M. Verbal fluency impairment in patients with cerebellar lesions. Society for Neuroscience Abstracts 1995;21:917.
- Leiner H, Leiner A, Dow R. Does the cerebellum contribute to mental skills? Behavioral Neuroscience 1986;100:443–454. [PubMed: 3741598]
- Levisohn L, Cronin-Golomb A, Schmahmann J. Neuropsychological consequences of cerebellar tumour resection in children: Cerebellar cognitive affective syndrome in a paediatric population. Brain 2000;123:1041–1050. [PubMed: 10775548]
- Limperopoulos C, Bassan H, Gauvreau K Jr. Sullivan N, Benson C, Avery L, Stewart J, Soul J, Ringer S, Volpe J, Plessis Ad. Does cerebellar injury in premature infants contribute to the high prevalence of long-term cognitive, learning, and behavioral disability in survivors? Pediatrics 2007;120:584–593. RR. [PubMed: 17766532]
- Lurito JT, Kareken DA, Lowe MJ, Chen SH, Mathews VP. Comparison of rhyming and word generation with fMRI. Human Brain Mapping 2000;10:99–106. [PubMed: 10912589]
- Manni E, Petrosini L. A century of cerebellar somatotopy: A debated representation. Nature Reviews Neuroscience 2004;5:241–249.
- Marien P, Engelborghs S, Fabbro F, De Deyn PP. The lateralized linguistic cerebellum: A review and a new hypothesis. Brain and Language 2001;79:580–600. [PubMed: 11781058]
- Marien P, Saerens J, Nanhoe R, Moens E, Nagels G, Pickut BA, Dierckx RA, DeDeyn PP. Cerebellar induced aphasia: Case report of cerebellar induced prefrontal aphasic language phenomena supported by SPECT findings. Journal of the Neurological Sciences 1996;144:34–43. [PubMed: 8994102]
- Mauritz K, Dichgans J, Hufschmidt A. Quantitative analysis of stance in late cortical cerebellar atrophy of the anterior lobe and other forms of cerebellar ataxia. Brain 1979;102:461–482. [PubMed: 315255]
- McDermott KB, Petersen SE, Watson JM, Ojemann JG. A procedure for identifying regions preferentially activated by attention to semantic and phonological relations using functional magnetic resonance imaging. Neuropsychologia 2003;41:293–303. [PubMed: 12457755]
- Middleton FA, Strick PL. Anatomical evidence for cerebellar and basal ganglia involvement in higher cognitive function. Science 1994;266:458–461. [PubMed: 7939688]

- Middleton FA, Strick PL. Dentate output channels: Motor and cognitive components. Progress in Brain Research 1997;114:553–566. [PubMed: 9193166]
- Molinari M, Leggio M, Solida A, Ciorra R, Misciagna S, Silveri M, al e. Cerebellum and procedural learning: Evidence from focal cerebellar lesions. Brain 1997;120:1753–1762. [PubMed: 9365368]
- Molinari M, Petrosini L, Misciagna S, Leggio M. Visuospatial abilities in cerebellar disorders. Journal of Neurology, Neurosurgery and Psychiatry 2004;75:235–240.
- Moruzzi G. Bollettino Societa Italiana Biolia Sperimentale 1947;23:213.
- Nashold B, Slaughter D. Effects of stimulating or destroying the deep cerebellar regions in man. Journal of Neurosurgery 1969;31:172–186. [PubMed: 4896130]
- Neau J-P, Arroyo-Anllo E, Bonnaud V, Ingrand P, Gil R. Neuropsychological disturbances in cerebellar infarcts. Acta Neurologica Scandinavica 2000;102:363–370. [PubMed: 11125751]
- Nitschke M, Kleinschmidt A, Wessel K, Frahm J. Somatotopic motor representation in the human anterior cerebellum: A high-resolution functional MRI study. Brain 1996;119:1023–1029. [PubMed: 8673479]
- Noppeney U, Price CJ. A PET study of stimulus- and task-induced semantic processing. NeuroImage 2002;15:927–35. [PubMed: 11906233]
- Nyby O, Jansen J. An experimental investigation of the corticopontine projection in macaca mulatta. Skrifter utgitt av det norske vendenskapsakademie: Oslo. Matematisk-Naturvidenskapelig Klasse 1951;3:1–47.
- Ojemann JG, Buckner RL, Akbudak E, Snyder AZ, Ollinger JM, McKinstry RC, Rosen BR, Petersen SE, Raichle ME, Conturo TE. Functional MRI studies of word-stem completion: Reliability across laboratories and comparison to blood flow imaging with pet. Human Brain Mapping 1998;6:203–215. [PubMed: 9704261]
- Oscarsson O. Functional organization of the spino- and cuneocerebellar tracts. Physiological Reviews 1965;45:495–522. [PubMed: 14337566]
- Ozgur BM, Berberian J, Aryan HE, Meltzer HS, Levy ML. The pathophysiologic mechanism of cerebellar mutism. Surgical Neurology 2006;66:18–25. [PubMed: 16793430]
- Palmer ED, Rosen HJ, Ojemann JG, Buckner RL, Kelley WM, Petersen SE. An event-related fMRI study of overt and covert word stem completion. NeuroImage 2001;14:182–193. [PubMed: 11525327]
- Paradiso S, Andreasen NC, Oleary DS, Arndt S, Robinson RG. Cerebellar size and cognition: Correlations with IQ, verbal memory and motor dexterity. Neuropsychiatry Neuropsychology and Behavioral Neurology 1997;10:1–8.
- Paradiso S, Johnson DL, Andreasen NC, O'Leary DS, Watkins GL, Ponto LL, Hichwa RD. Cerebral blood flow changes associated with attribution of emotional valence to pleasant, unpleasant, and neutral visual stimuli in a pet study of normal subjects. American Journal of Psychiatry 1999;156:1618–1629. [PubMed: 10518175]
- Paradiso S, Robinson RG, Boles Ponto LL, Watkins GL, Hichwa RD. Regional cerebral blood flow changes during visually induced subjective sadness in healthy elderly persons. Journal of Neuropsychiatry and Clinical Neuroscience 2003;15:35–44.
- Parsons LM, Denton D, Egan G, McKinley M, Shade R, Lancaster J, Fox PT. Neuroimaging evidence implicating cerebellum in support of sensory/cognitive processes associated with thirst. Proceedings of the National Academy of Sciences USA 2000;97:2332–2336.
- Parsons LM, Fox PT, Downs JH, Glass T, Hirsch TB, Martin CC, Jerabek PA, Lancaster JL. Use of implicit motor imagery for visual shape discrimination as revealed by PET. Nature 1995;375:54– 58. [PubMed: 7723842]
- Parvizi J, Anderson SW, Martin CO, Damasio H, Damasio AR. Pathological laughter and crying: A link to the cerebellum. Brain 2001;124:1708–1719. [PubMed: 11522574]
- Parvizi J, Joseph J, Press DZ, Schmahmann JD. Pathological laughter and crying in patients with multiple system atrophy-cerebellar type. Movement Disorders 2007;22:798–803. [PubMed: 17290465]
- Parvizi J, Schiffer R. Exaggerated crying and tremor with a cerebellar cyst. Journal of Neuropsychiatry and Clinical Neuroscience 2007;19:187–190.
- Paulus K, Magnano I, Conti M, Galistu P, D'Onofrio M, Satta W, Aiello I. Pure post-stroke cerebellar cognitive affective syndrome: A case report. Neurological Science 2004;25:220–224.

- Paus T. Primate anterior cingulate cortex: Where motor control, drive and cognition interface. Nature Reviews Neuroscience 2001;2:417–424.
- Penn H. Neurobiological correlates of autism: A review of recent research. Child Neuropsychology 2006;12:57–79. [PubMed: 16484102]
- Petersen SE, van Mier H, Fiez JA, Raichle ME. The effects of practice on the functional anatomy of task performance. Proceedings of the National Academy of Sciences U S A 1998;95:853–860.
- Ploghaus A, Tracey I, Gati JS, Clare S, Menon RS, Matthews PM, Rawlins JN. Dissociating pain from its anticipation in the human brain. Science 1999;284:1979–1981. [PubMed: 10373114]
- Pollack I, Polinko P, Albright A, Towbin R, Fitz C. Mutism and pseudobulbar symptoms after resection of posterior fossa tumors in children: Incidence and pathophysiology. Neurosurgery 1995;37:885– 893. [PubMed: 8559336]
- Raichle M, Fiez J, Videen T, MaCleod A, Pardo J, Fox P, al e. Practice-related changes in human brain functional anatomy during nonmotor learning. Cerebral Cortex 1994;4:8–26. [PubMed: 8180494]
- Ramnani N, Behrens T, Johansen-Berg H, Richter M, Pinsk M, Andersson J, Rudebeck P, Ciccarelli O, Richter W, Thompson A, Gross C, Robson M, Kastner S, Matthews P. The evolution of prefrontal inputs to the cortico-pontine system: Diffusion imaging evidence from macaque monkeys and humans. Cerebral Cortex 2006;16:811–818. [PubMed: 16120793]
- Rapoport M, Reekum Rv, Mayberg H. The role of the cerebellum in cognition and behaviour: A selective review. Journal of Neuropsychiatry and Clinical Neuroscience 2000;12:193–198.
- Reiman E, Raichle M, Robins E, et al. Neuroanatomical correlates of a lactate-induced anxiety attack. Archives of General Psychiatry 1989;46:493–500. [PubMed: 2786401]
- Richter S, Aslan B, Gerwig M, Wilhelm H, Kramer S, Todica O, Schoch B, Dimitrova A, Gizewski ER, Thilmann AF, Timmann D. Patients with chronic focal cerebellar lesions show no cognitive abnormalities in a bedside test. Neurocase 2007a;13:25–36. [PubMed: 17454686]
- Richter S, Gerwig M, Aslan B, Wilhelm H, Schoch B, Dimitrova A, Gizewski ER, Ziegler W, Karnath HO, Timmann D. Cognitive functions in patients with MR-defined chronic focal cerebellar lesions. Journal of Neurology 2007b;254:1193–1203. [PubMed: 17380238]
- Richter S, Kaiser O, Hein-Kropp C, Dimitrova A, Gizewski E, Beck A, Aurich V, Ziegler W, Timmann D. Preserved verb generation in patients with cerebellar atrophy. Neuropsychologia 2004;42:1235–1246. [PubMed: 15178175]
- Richter S, Schoch B, Kaiser O, Groetschel H, Dimitrova A, Hein-Kropp C, Maschke M, Gizewski E, Timmann D. Behavioral and affective changes in children and adolescents with chronic cerebellar lesions. Neuroscience Letters 2005a;81:102–107.
- Richter S, Schoch B, Kaiser O, Groetschel H, Hein-Kropp C, Maschke M, Dimitrova A, Gizewski E, Ziegler W, Karnath HO, Timmann D. Children and adolescents with chronic cerebellar lesions show no clinically relevant signs of aphasia or neglect. Journal of Neurophysiology 2005b;94:4108–4120. [PubMed: 16033937]
- Riva D, Giorgi C. The cerebellum contributes to higher functions during development: Evidence from a series of children surgically treated for posterior fossa tumours. Brain 2000;123:1051–1061. [PubMed: 10775549]
- Ryding E, Decety J, Sjoholm H, Stenberg G, Ingvar DH. Motor imagery activates the cerebellum regionally. A SPECT rCBF study with 99MTC-HMPAO. Brain Research Cognitive Brain Research 1993;1:94–99. [PubMed: 8513244]
- Sasaki K, Oka H, Matsuda Y, Shimono T, Mizuno N. Electrophysiological studies of the projections from the parietal association area to the cerebellar cortex. Experimental Brain Research 1975;23:91–102.
- Schall U, Johnston P, Lagopoulos J, Juptner M, Jentzen W, Thienel R, Dittmann-Balcar A, Bender S, Ward PB. Functional brain maps of Tower of London performance: A positron emission tomography and functional magnetic resonance imaging study. NeuroImage 2003;20:1154–1161. [PubMed: 14568484]
- Schilling K, Oberdick J, Rossi F, Baader SL. Besides Purkinje cells and granule neurons: an appraisal of the cell biology of the interneurons of the cerebellar cortex. Histochemistry and Cell Biology 2008;130:601–615. [PubMed: 18677503]

- Schlosser R, Hutchinson M, Joseffer S, Rusinek H, Saarimaki A, Stevenson J, Dewey SL, Brodie JD. Functional magnetic resonance imaging of human brain activity in a verbal fluency task. Journal of Neurology, Neurosurgery and Psychiatry 1998;64:492–498.
- Schmahmann JD. An emerging concept: The cerebellar contribution to higher function. Archives of Neurology 1991;48:1178–1187. [PubMed: 1953406]
- Schmahmann JD. From movement to thought: Anatomic substrates of the cerebellar contribution to cognitive processing. Human Brain Mapping 1996;4:174–198. [PubMed: 20408197]
- Schmahmann, JD., editor. The cerebellum and cognition. International Review of Neurobiology. Vol. 41. Academic Press; San Diego: 1997.
- Schmahmann JD. The role of the cerebellum in affect and psychosis. Journal of Neurolinguistics 2000a; 13:189–214.
- Schmahmann, JD. Cerebellum and brainstem. In: Toga, A.; Mazziotta, J., editors. Brain mapping: The systems. Academic Press; San Diego: 2000b. p. 207-259.
- Schmahmann JD. Disorders of the cerebellum: Ataxia, dysmetria of thought, and the cerebellar cognitive affective syndrome. Journal of Neuropsychiatry and Clinical Neuroscience 2004;16:367–378.
- Schmahmann, JD.; Doyon, J.; Toga, A.; Petrides, M.; Evans, A. MRI Atlas of the Human Cerebellum. Academic Press; San Diego: 2000c.
- Schmahmann JD, Gardner R, MacMore J, Vangel MG. Development of a brief ataxia rating scale (BARS) based on a modified form of the ICARS. Movement Disorders 2009a;24:1820–8. [PubMed: 19562773]
- Schmahmann JD, Ko R, MacMore J. The human basis pontis: motor syndromes and topographic organization. Brain 2004a;127:1269–1291. [PubMed: 15128614]
- Schmahmann JD, Macmore J, Vangel M. Cerebellar stroke without motor deficit: clinical evidence for motor and non-motor domains within the human cerebellum. Neuroscience 2009b;162:852–61. Epub 2009 Jun 13. [PubMed: 19531371]
- Schmahmann JD, Pandya DN. Course of the fiber pathways to pons from parasensory association areas in the rhesus monkey. Journal of Comparative Neurology 1992;326:159–179. [PubMed: 1479073]
- Schmahmann, JD.; Pandya, D. The cerebrocerebellar system. In: Schmahmann, J., editor. The cerebellum and cognition. International Review of Neurobiology. Vol. 41. Academic Press; San Diego: 1997. p. 31-60.
- Schmahmann JD, Pandya DN. Disconnection syndromes of basal ganglia, thalamus, and cerebrocerebellar systems. Cortex 2008;44:1037–1066. [PubMed: 18614161]
- Schmahmann JD, Rosene DL, Pandya DN. Motor projections to the basis pontis in rhesus monkey. Journal of Comparative Neurology 2004b;478:248–268. [PubMed: 15368534]
- Schmahmann JD, Sherman JC. The cerebellar cognitive affective syndrome. Brain 1998;121:561–579. [PubMed: 9577385]
- Schmahmann JD, Weilburg J, Sherman J. The neuropsychiatry of the cerebellum insights from the clinic. Cerebellum 2007b;6:254–267. [PubMed: 17786822]
- Schoch B, Konczak J, Dimitrova A, Gizewski ER, Wieland R, Timmann D. Impact of surgery and adjuvant therapy on balance function in children and adolescents with cerebellar tumors. Neuropediatrics 2006;37:350–358. [PubMed: 17357037]
- Scott RB, Stoodley CJ, Anslow P, Paul C, Stein JF, Sugden EM, Mitchell CD. Lateralized cognitive deficits in children following cerebellar lesions. Developmental Medicine and Child Neurology 2001;43:685–691. [PubMed: 11665825]
- Seger CA, Desmond JE, Glover GH, Gabrieli JD. Functional magnetic resonance imaging evidence for right-hemisphere involvement in processing unusual semantic relationships. Neuropsychology 2000;14:361–369. [PubMed: 10928739]
- Silveri M, Leggio M, Molinari M. The cerebellum contributes to linguistic production: A case of agrammatic speech following a right cerebellar lesion. Neurology 1994;44:2047–2050. [PubMed: 7969957]
- Singer T, Seymour B, O'Doherty J, Kaube H, Dolan R, Frith C. Empathy for pain involves the affective but not sensory components of pain. Science 2004;303:1157–1162. [PubMed: 14976305]

- Snider RS. Recent contributions to the anatomy and physiology of the cerebellum. Archives of Neurology and Psychiatry 1950;64:196–219.
- Snider R, Eldred E. Electro-anatomical studies on cerebro-cerebellar connections in the cat. Journal of Comparative Neurology 1951;95:1–16. [PubMed: 14873815]
- Snider RS, Maiti A. Cerebellar contributions to the Papez circuit. Journal of Neuroscience Research 1976;2:133–146. [PubMed: 950678]
- Snider R, Stowell A. Electro-anatomical studies on a tactile system in the cerebellum of monkey (macaca mulatta). Anatomical Record 1944;88:457.
- Steinlin M, Imfeld S, Zulauf P, Boltshauser E, Lovblad K-O, Luthy AR, Perrig W, Kaufman F. Neuropsychological long-term sequelae after posterior fossa tumour resection during childhood. Brain 2003;126:1998–2008. [PubMed: 12876140]
- Stoodley CJ, Schmahmann JD. Functional topography in the human cerebellum: A meta-analysis of neuroimaging studies. NeuroImage 2009a;44:489–501. [PubMed: 18835452]
- Stoodley CJ, Schmahmann JD. The cerebellum and language: Evidence from patients with cerebellar degeneration. Brain and Language 2009b;110:149–153. [PubMed: 19664816]
- Storey E, Tuck K, Hester R, Hughes A, Churchyard A. Inter-rater reliability of the international cooperative ataxia rating scale (ICARS). Movement Disorders 2004;19:190–192. [PubMed: 14978674]
- Sugihara I, Shinoda Y. Molecular, topographic, and functional organization of the cerebellar cortex: A study with combined aldolase c and olivocerebellar labeling. Journal of Neuroscience 2004;24:8771–8785. [PubMed: 15470143]
- Sunderland S. The projection of the cerebral cortex on the pons and cerebellum in the macaque monkey. Journal of Anatomy 1940;74:201–226. [PubMed: 17104808]
- Takahashi H, Koeda M, Oda K, Matsuda T, Matsushima E, Matsuura M, Asai K, Okubo Y. An fMRI study of differential neural response to affective pictures in Schizophrenia. NeuroImage 2004;22:1247–1254. [PubMed: 15219596]
- Takanashi M, Abe K, Yanagihara T, Sakoda S, Tanaka H, Hirabuki N, Nakamura H, Fujita N. A functional MRI study of somatotopic representation of somatosensory stimulation in the cerebellum. Neuroradiology 2003;45:149–152. [PubMed: 12684716]
- Tatu L, Moulin T, Bogousslavsky J, Duvernoy H. Arterial territories of human brain: Brainstem and cerebellum. Neurology 1996;47:1125–35. [PubMed: 8909417]
- Tavano A, Grasso R, Gagliardi C, Triulzi F, Bresolin N, Fabbro F, Borgatti R. Disorders of cognitive and affective development in cerebellar malformations. Brain 2007;130:2646–2660. [PubMed: 17872929]
- Thickbroom GW, Byrnes ML, Mastaglia FL. Dual representation of the hand in the cerebellum: Activation with voluntary and passive finger movement. NeuroImage 2003;18:670–674. [PubMed: 12667844]
- Tieleman A, Seurinck R, Deblaere K, Vandemaele P, Vingerhoets G, Achten E. Stimulus pacing affects the activation of the medial temporal lobe during a semantic classification task: An fMRI study. NeuroImage 2005;26:565–572. [PubMed: 15907313]
- Tohgi H, Takahashi S, Chiba K, Hirata Y. Cerebellar infarction: Clinical and neuroimaging analysis in 293 patients. Stroke 1993;24:1697–1701. [PubMed: 8236346]
- Tomasi D, Caparelli EC, Chang L, Ernst T. FMRI-acoustic noise alters brain activation during working memory tasks. NeuroImage 2005;27:377–386. [PubMed: 15893942]
- Trouillas P, Takayanagi T, Hallett M, Currier R, Subramony S, Wessel K, Bryer B, Deiner H, Massaquoi S, Gomez C, Coutinho P, Hamida MB, Campanella G, Filla A, Schut L, Timann D, Honnorat J, Nighoghossian N, Manyam B. International cooperative ataxia rating scale for pharmacological assessment of the cerebellar syndrome: The Ataxia Neuropharmacology Committee of the World Federation of Neurology. Journal of Neurological Science 1997;145:205–211.
- Turner B, Paradiso S, Marvel C, Pierson R, Ponto LB, Hichwa R, Robinson R. The cerebellum and emotional experience. Neuropsychologia 2007;45:1331–1341. [PubMed: 17123557]
- Urban PP, Marx J, Hunsche S, Gawehn J, Vucurevic G, Wicht S, Massinger C, Stoeter P, Hopf HC. Cerebellar speech representation: Lesion topography in dysarthria as derived from cerebellar

ischemia and functional magnetic resonance imaging. Archives of Neurology 2003;60:965–972. [PubMed: 12873853]

- Valera EM, Faraone SV, Biederman J, Poldrack RA, Seidman LJ. Functional neuroanatomy of working memory in adults with attention-deficit/hyperactivity disorder. Biological Psychiatry 2005;57:439– 447. [PubMed: 15737657]
- Victor M, Adams RD. The effect of alcohol on the nervous system. Research Publications of the Association for Research in Nervous and Mental Disease 1953;32:526–573.
- Vilensky J, van Hoesen GV. Corticopontine projections from the cingulated cortex in the rhesus monkey. Brain Research 1981;205:391–395. [PubMed: 7470872]
- Vingerhoets G, Lange FP, Vandemaele P, Deblaere K, Achten E. Motor imagery in mental rotation: An fMRI study. NeuroImage 2002;17:1623–1633. [PubMed: 12414300]
- Voogd, J. Cerebellum and precerebellar nuclei. In: Paxinos, G.; Mai, J., editors. The human nervous system. Academic Press; San Diego: 2004. p. 321-392.
- Wallesch C-W, Horn A. Long-term effects of cerebellar pathology on cognitive functions. Brain and Cognition 1990;14:19–25. [PubMed: 2223042]
- Whiting BA, Barton RA. The evolution of the cortico-cerebellar complex in primates: Anatomical connections predict patterns of correlated evolution. Journal of Human Evolution 2003;44:3–10. [PubMed: 12604300]
- Wildgruber D, Riecker A, Hertrich I, Erb M, Grodd W, Ethofer T, Ackermann H. Identification of emotional intonation evaluated by fMRI. NeuroImage 2005;24:1233–1241. [PubMed: 15670701]
- Woolsey, C. Summary of the papers on the cerebellum. In: Bard, P., editor. Patterns of organization in the central nervous system. The Williams and Wilkins Company; Baltimore: 1950. p. 334-336.
- Xiang H, Lin C, Ma X, Zhang Z, Bower JM, Weng X, Gao JH. Involvement of the cerebellum in semantic discrimination: An fMRI study. Human Brain Mapping 2003;18:208–214. [PubMed: 12599279]
- Zacks JM, Ollinger JM, Sheridan MA, Tversky B. A parametric study of mental spatial transformations of bodies. NeuroImage 2002;16:857–872. [PubMed: 12202075]
- Zanchetti A, Zoccolini A. Autonomic hypothalamic outbursts elicited by cerebellar stimulation. Journal of Neurophysiology 1954;17:475–483. [PubMed: 13201979]
- Zettin M, Cappa S, D'Amico A, Rago R, Perino C, Perani D, Fazio F. Agrammatic speech production after a right cerebellar haemorrhage. Neurocase 1997;3:375–380.
- Ziemus B, Baumann O, Luerding R, Schlosser R, Schuierer G, Bogdahn U, Greenlee M. Impaired working-memory after cerebellar infarcts paralleled by changes in bold signal of a cortico-cerebellar circuit. Neuropsychologia 2007;45:2016–2024. [PubMed: 17379262]

Stoodley and Schmahmann

Page 23

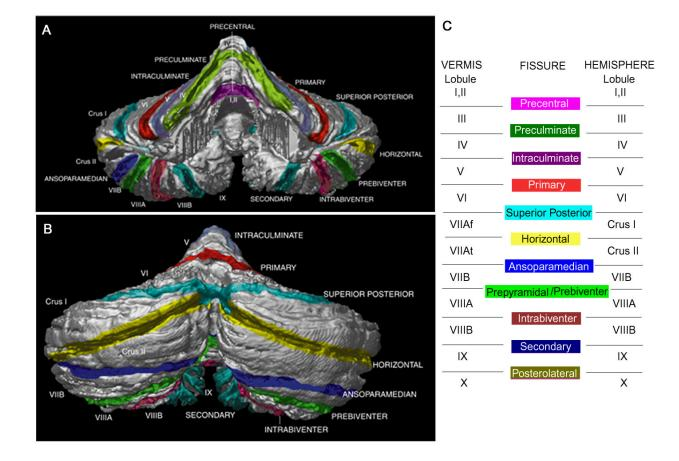

#### Figure 1.

Figures showing three-dimensional reconstructions from MRI of the external surfaces of the cerebellum with the fissures that demarcate the lobules identified in color in A, anterior view, and B, posterior view. C, Table identifying the relationships between lobules in the vermis and hemispheres. The cerebellar fissures are color-coded as in the illustrations in A and B. (From Schmahmann et al., 2000c).