Ρινική κοιλότητα, παραρρινιοι κόλποι και ενδοσκοπική εικόνα της ρινικής κοιλότητας

Χοίστος Γεωργάλας PhD MRCS(Ed) DLO(Eng) FRCS (ORL-HNS)

Endoscopic Skull Base Athens (ESA) - Noσ. Υγεία / Leiden University Medical Centre, Leiden , Netherlands



ΕΘΝΙΚΟ ΚΑΠΟΔΙΣΤΡΙΑΚΟ ΠΑΝΕΠΙΣΤΗΜΙΟ ΑΘΗΝΩΝ ΙΑΤΡΙΚΗ ΣΧΟΛΗ ΠΡΟΓΡΑΜΜΑ ΜΕΤΑΠΤΥΧΙΑΚΩΝ ΣΠΟΥΔΩΝ "ΕΦΑΡΜΟΣΜΕΝΗ ΝΕΥΡΟΑΝΑΤΟΜΙΑ"



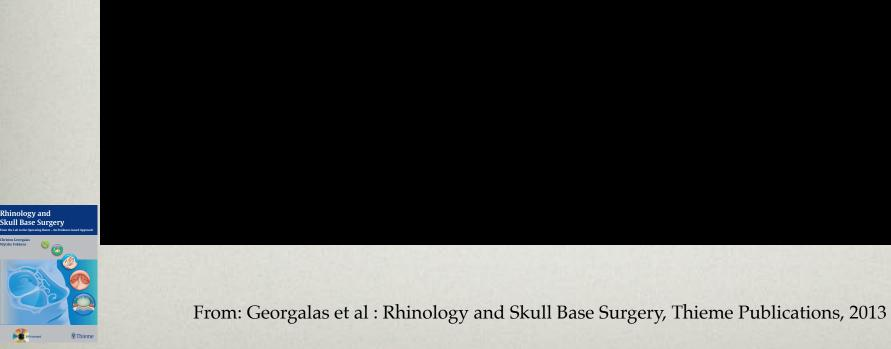





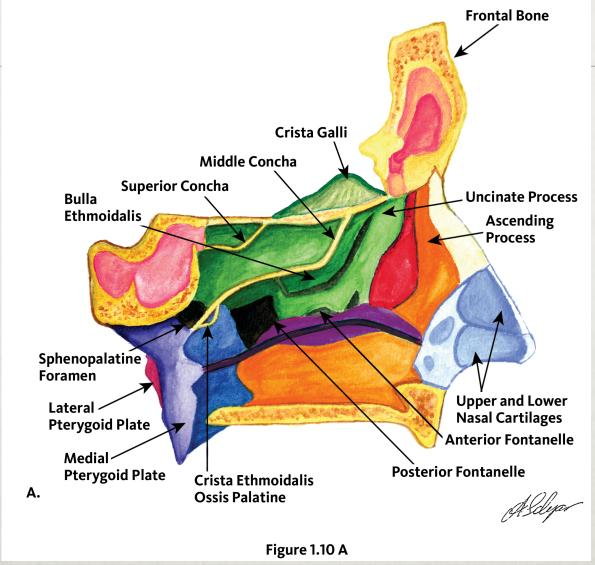

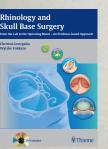





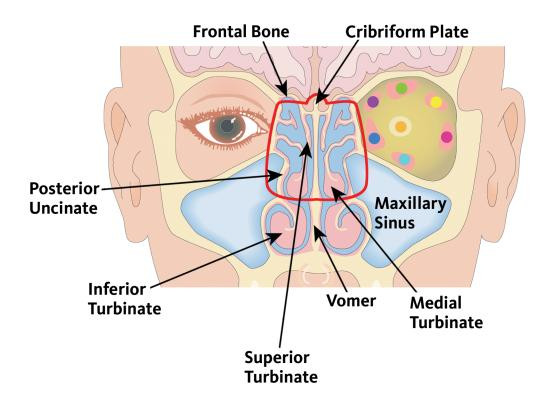

В.

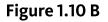





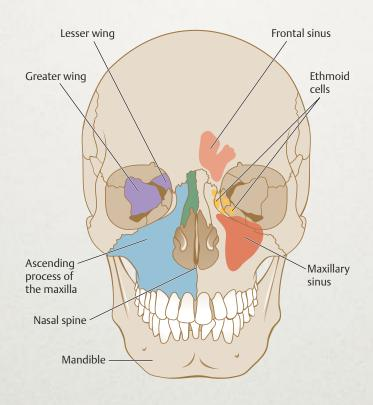

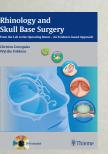





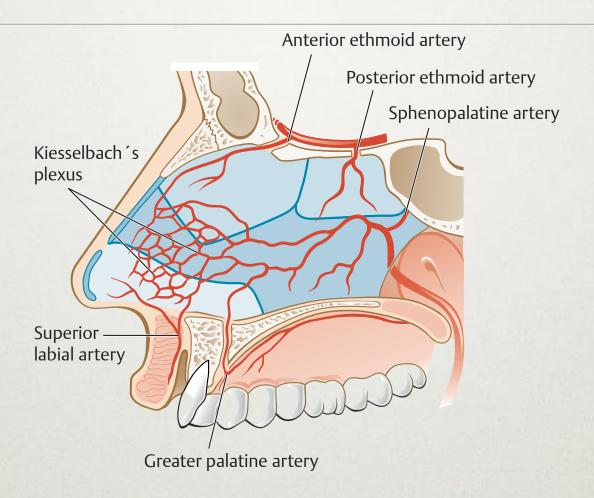

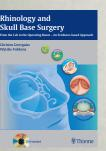



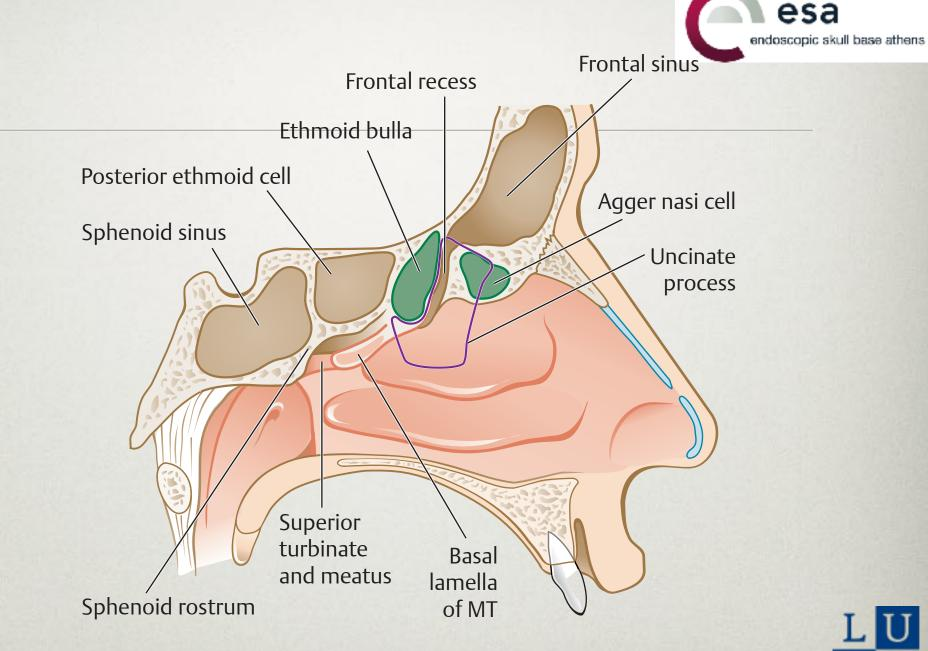

From: Georgalas et al: Rhinology and Skull Base Surgery, Thieme Publications, 2013

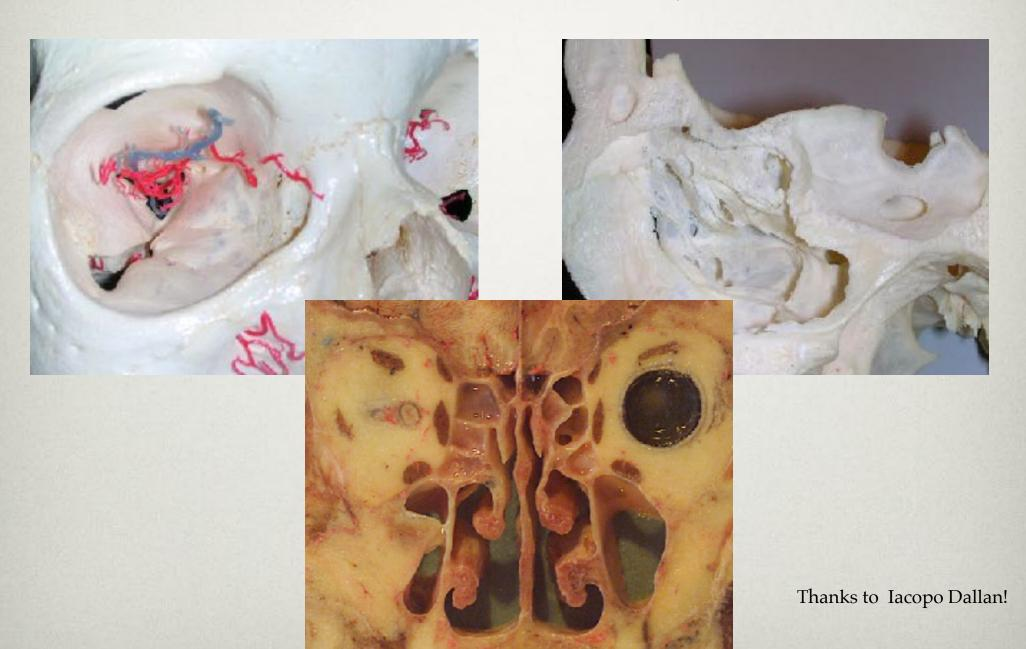

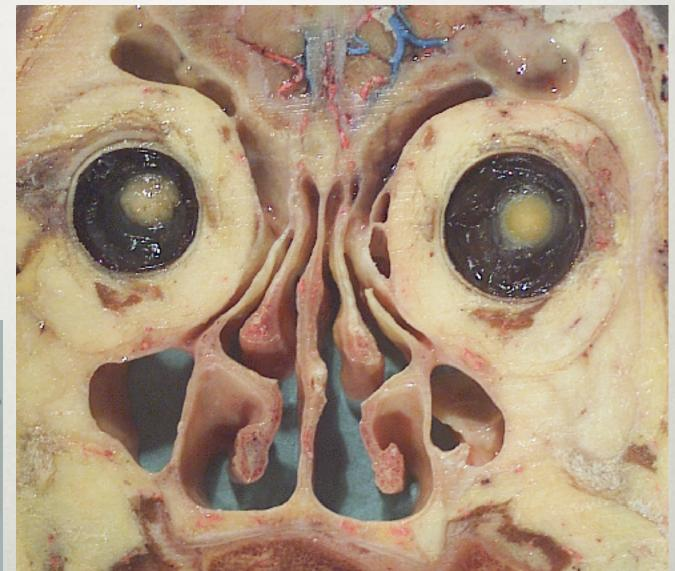

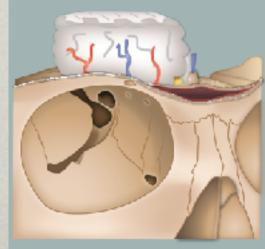

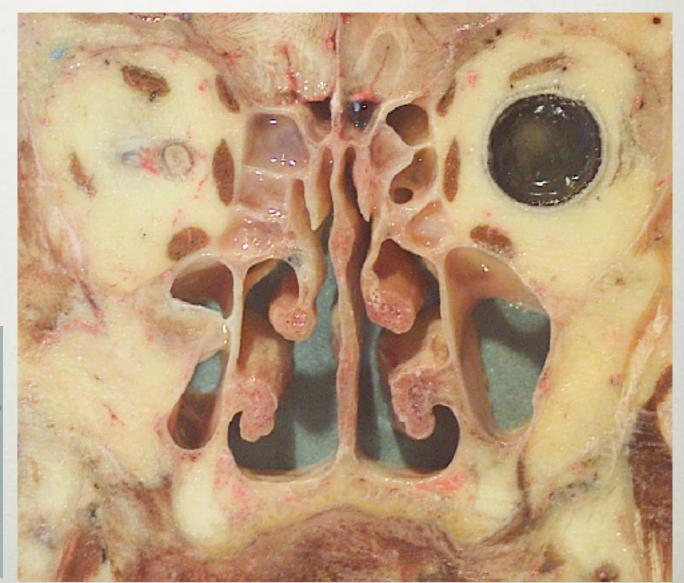

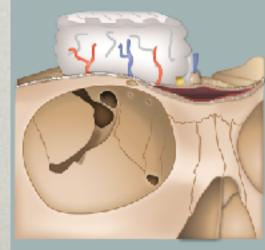

Sino-orbito-cranial interface endoscopic skull base athens

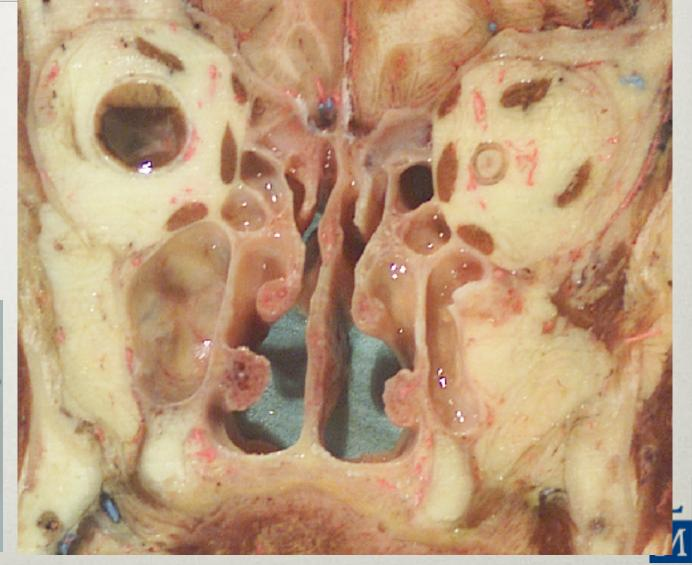

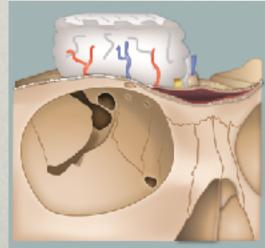

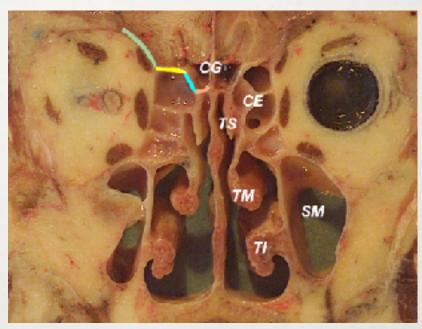

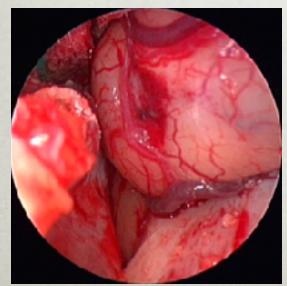

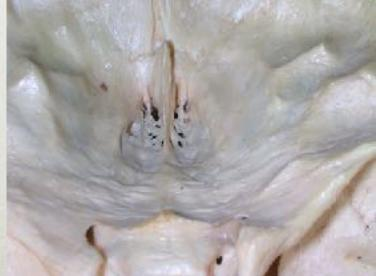

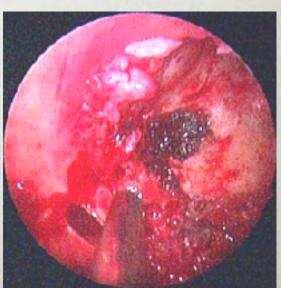

Ethmoidal box

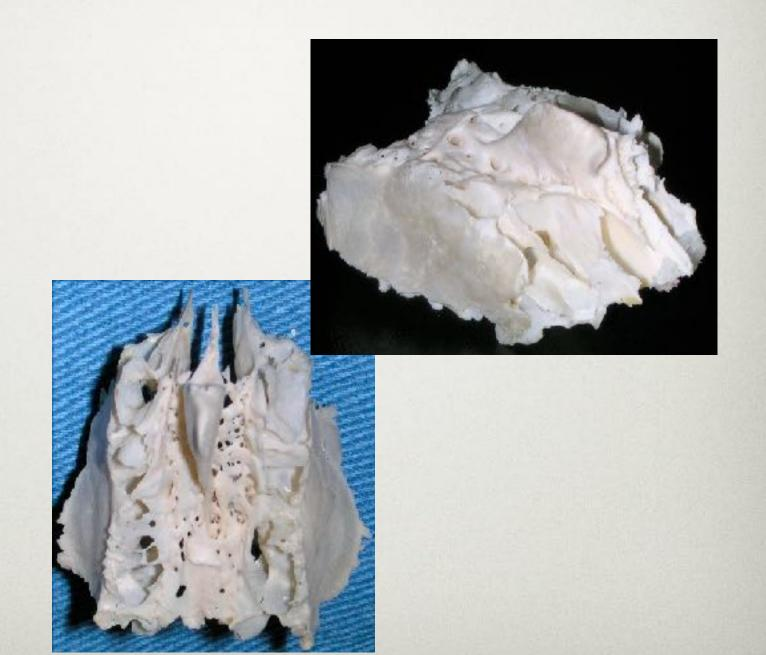

Ethmoidal complex Anterior vs Posterior

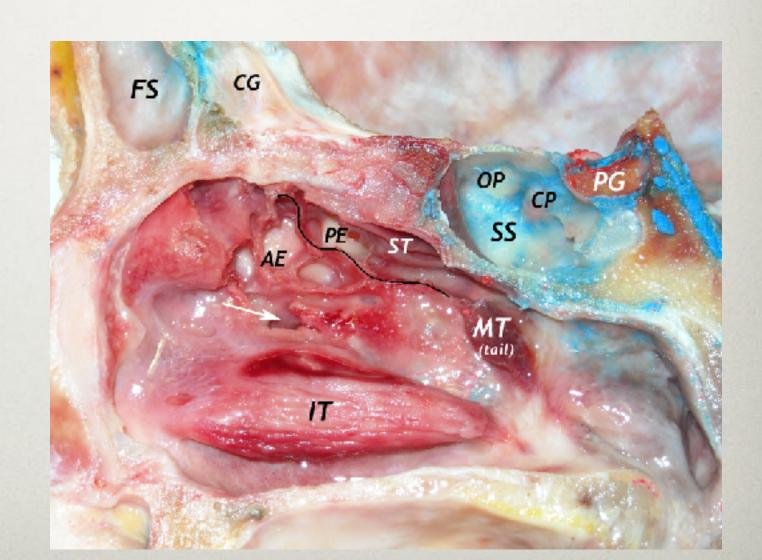

Olfactory fossa & ethmoidal cells

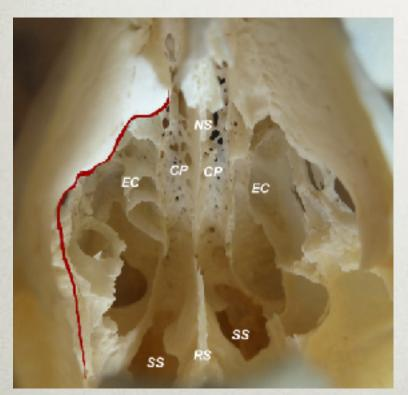

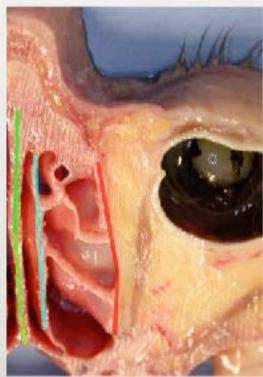

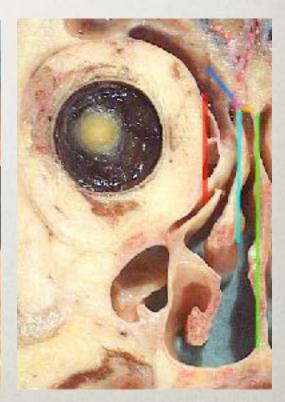

Cribriform plate & ethmoidal cells

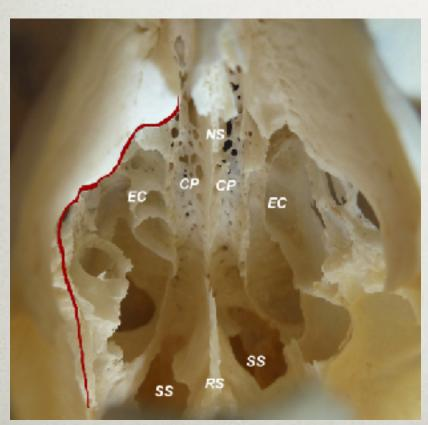

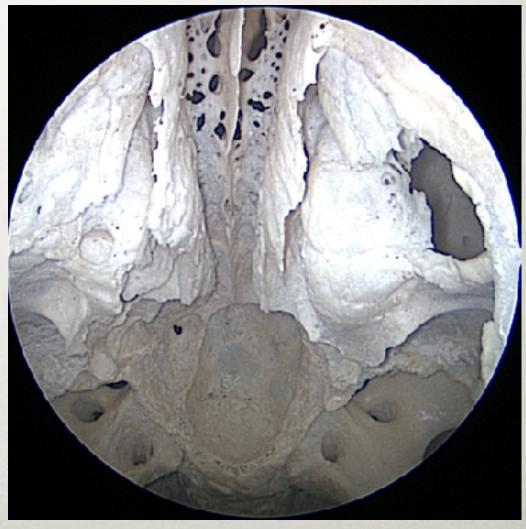

Lateral nasal wall osteology

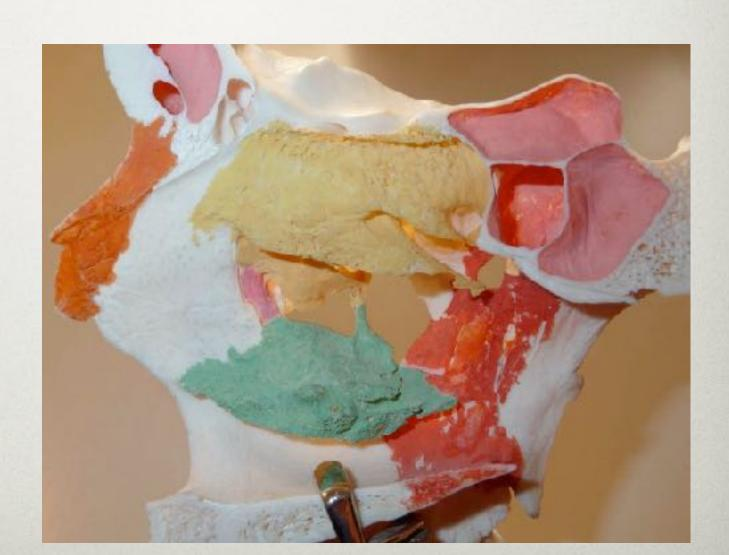

Uncinate process and Bulla ethmoidalis

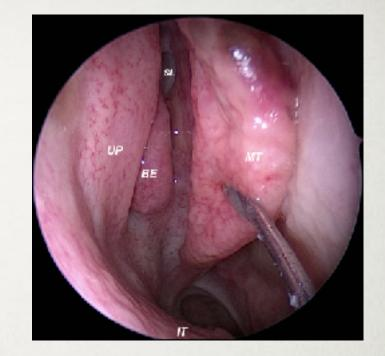

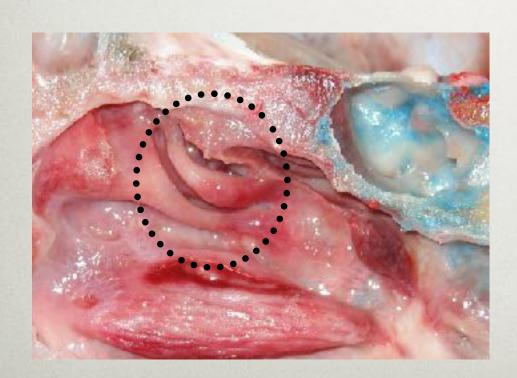

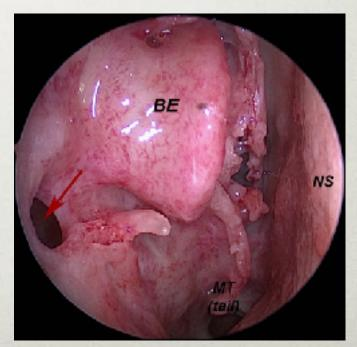

Ethmoidal work Identification of maxillary ostium

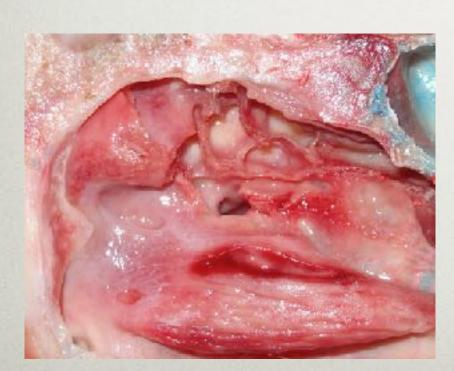

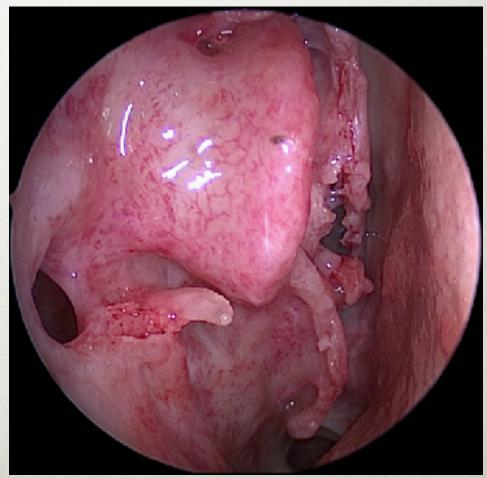

Maxillary sinus
Relationship with
lacrimal pathways and orbit

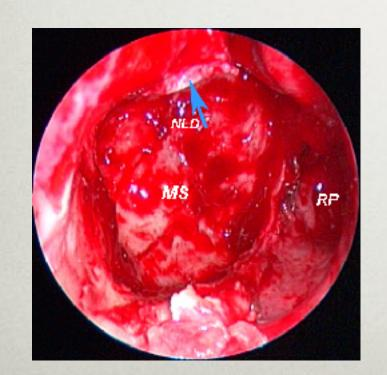

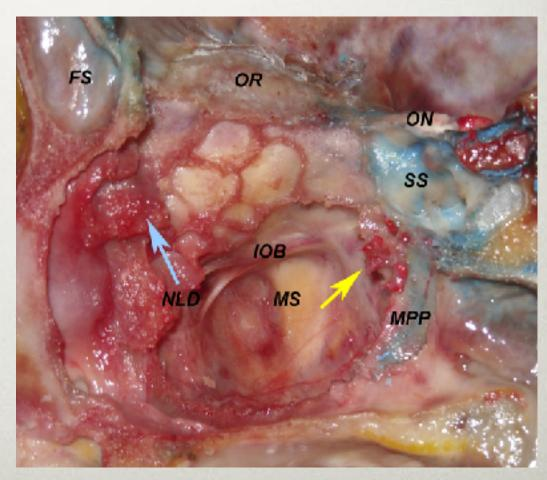

Frontal sinusosotomy Draf 3

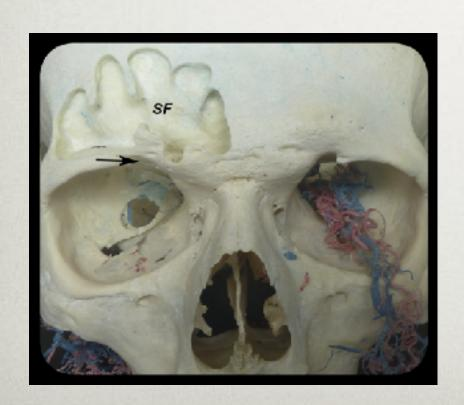

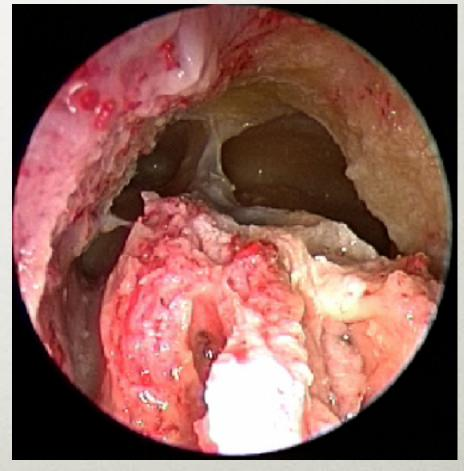

Note: Ostio-meatal unit



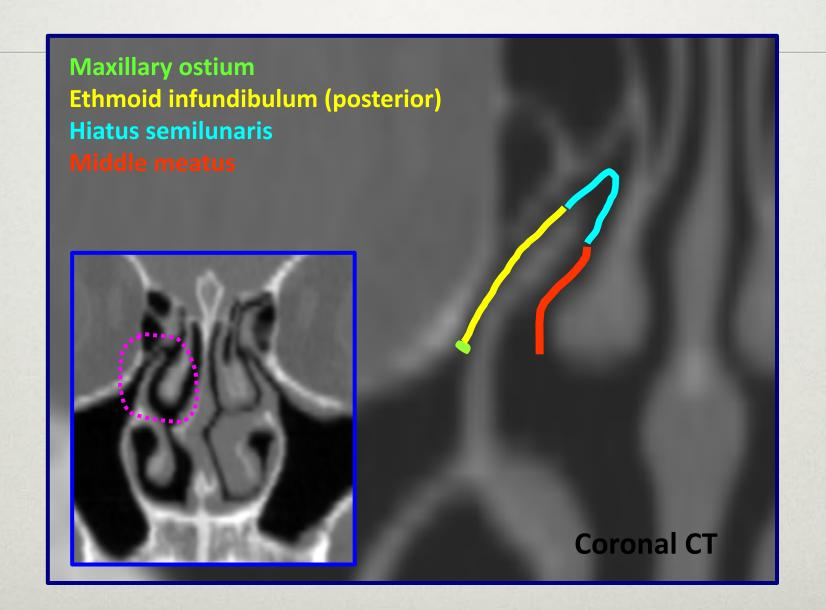



Uncinate process



Thin-curved bony lamina of variable height from the lateral side of the ethmoid labyrinth, that forms a portion of the lateral nasal wall.

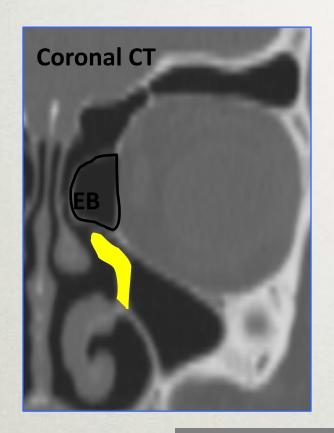

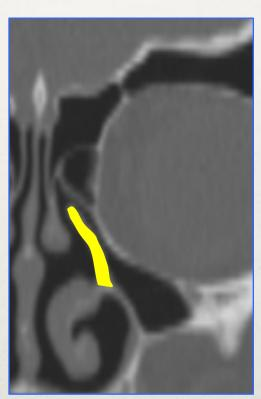

Inferior attachment to the neck of the inferior turbinate

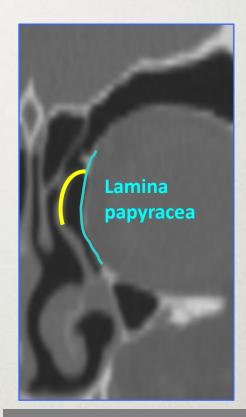

Supero-anterior attachment to lamina papyracea in 50%



Vulnerability of the orbit



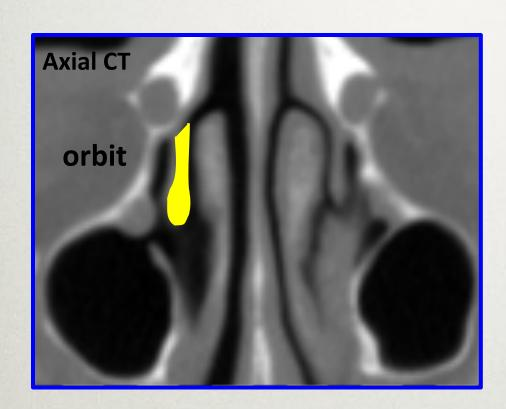

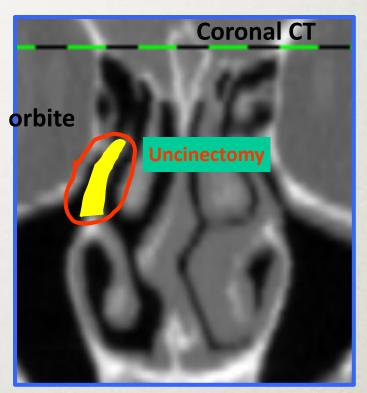

Uncinate process is very close to infero-medial orbit wall. They can be merged.



Vulnerability of the orbit



Lamina papyracea localized medial to the maxillary sinus ostium

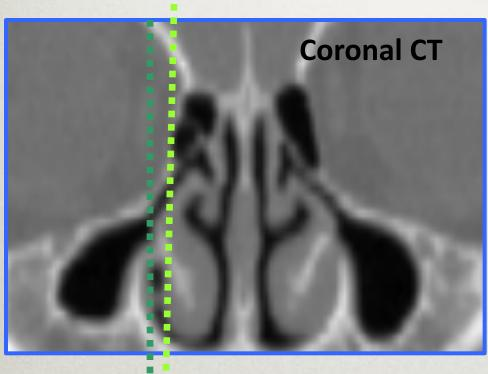

(Ex :maxillary sinus hypoplasia;reduced ethmoid transverse diameter;children)

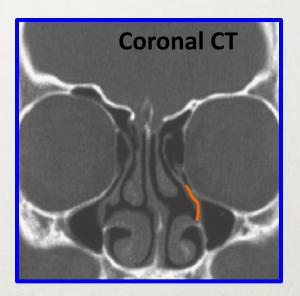



Fusion of the uncinate process to the medial orbital wall

(usually associated with ipsilateral hypoplastic maxillar sinus)

Vulnerability of the orbit



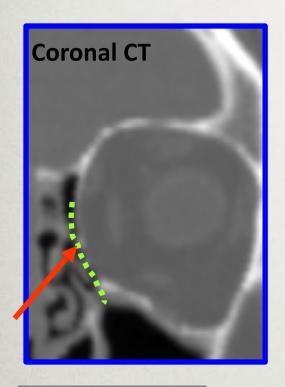

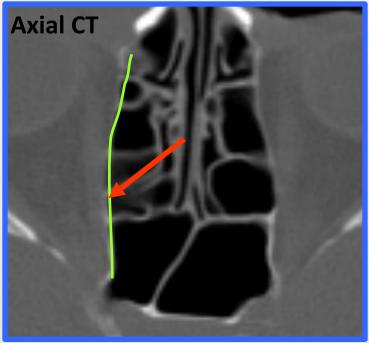

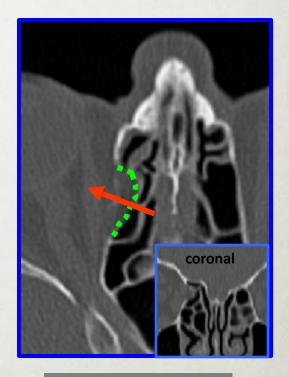

Dehiscent lamina papyracea

Thin medial orbital wall (lamina papyracea)

Dehiscent lamina papyracea



Lateral lamella

(point of structural weakness in the anterior skull base)

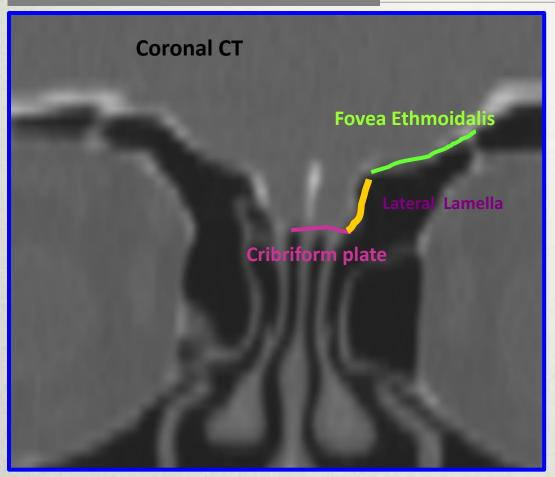

turbinectomy Medial lamella Middle. turbinate

esa

endoscopic skull base athens

Lateral Lamella: 1-16 mm length Dehiscent in 15% of specimens

Anterior ethmoidal artery



Keros classification

Type I: olfactory fossa is 1-3 mm deep, lateral lamella is nearly nonexistent;

Type II: olfactory fossa is 4-7 mm deep; and

Type III: olfactory fossa is 8-16 mm deep

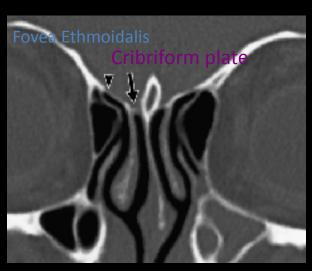

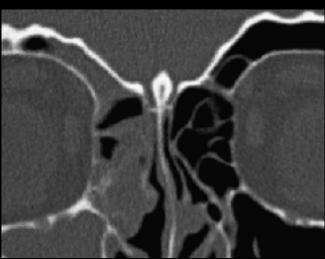

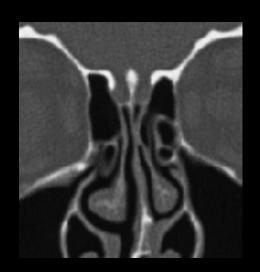





Nasal endoscopy

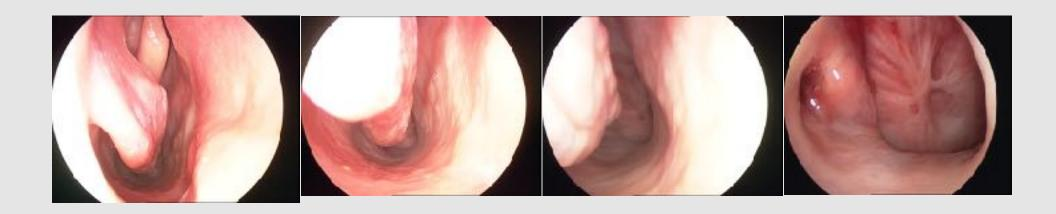

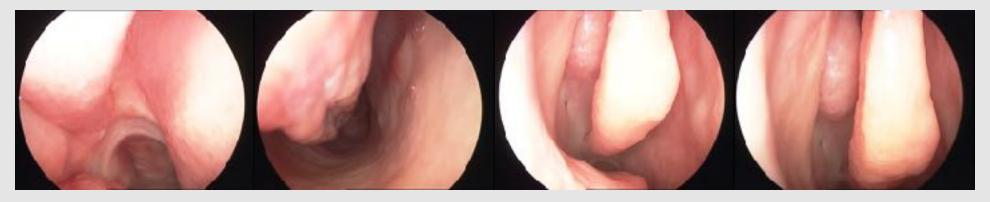



Free edge of uncinate process

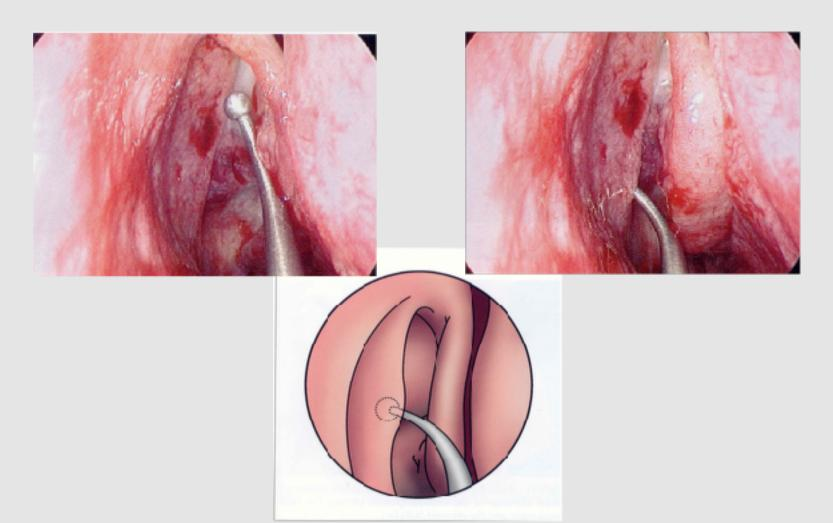

Uncinate process attachment

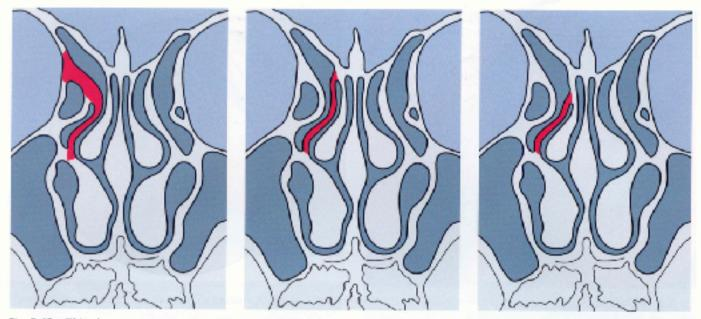

Fig. 5.12 This shows a type A uncinate process (left), where the frontal sinus drains directly into the middle meatus, and types B1 (center), where the uncinate process attaches to the

skull base, and B2 (right), where the uncinate process attaches to the middle turbinate. Both B1 and B2 have the frontal sinus draining into the infundibulum ethmoidale.



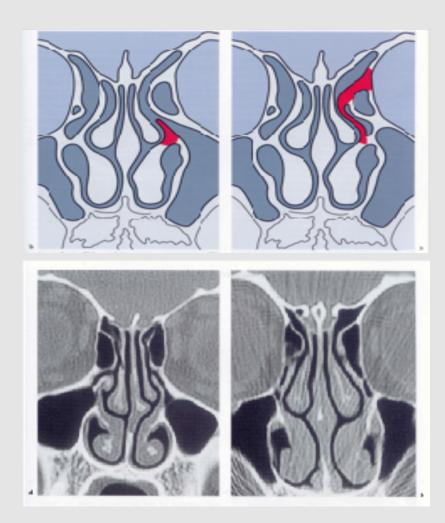



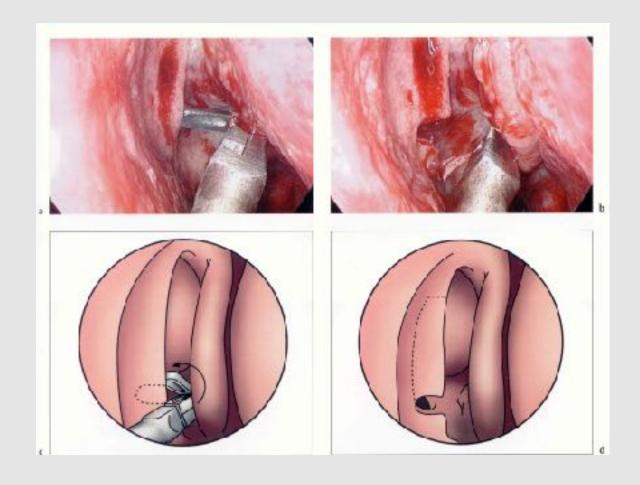



uncinectomy

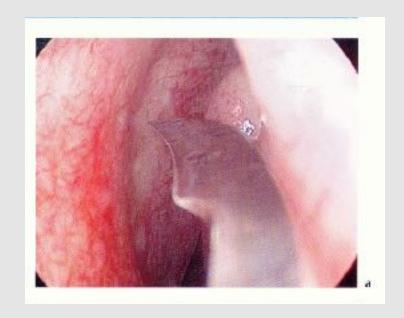

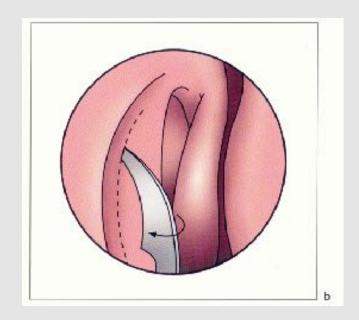



uncinectomy

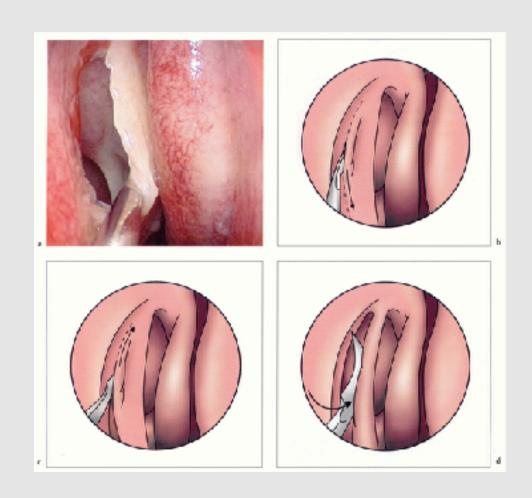



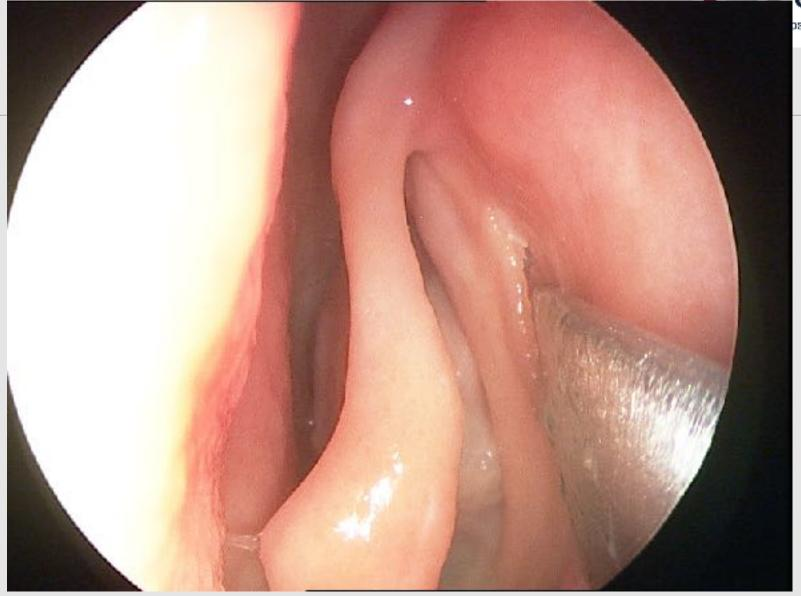

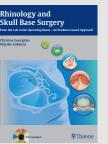



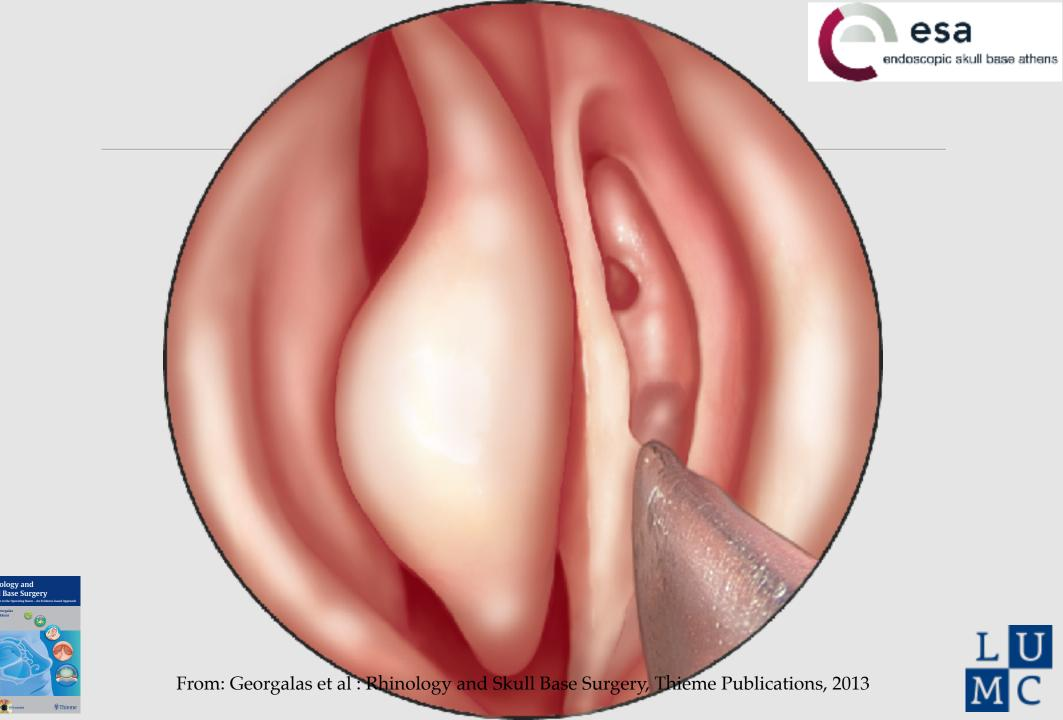



Finding the ostium

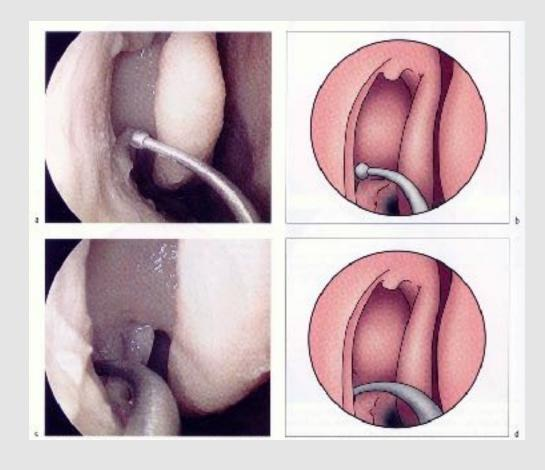

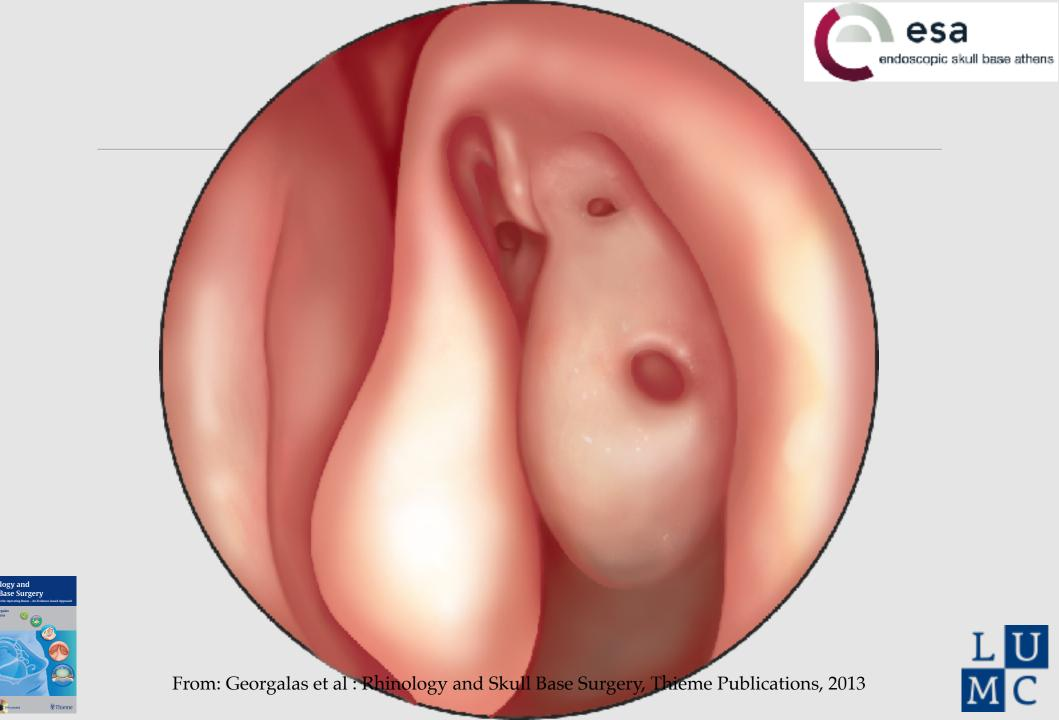



Enlargement ostium

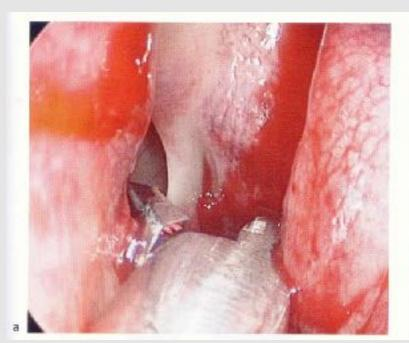

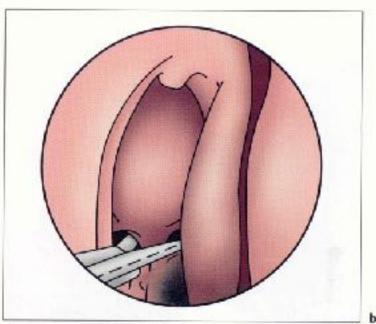

Anterior ethmoidectomy

- Remove remaining anterior ethmoid cells anterior to ground lamella
- (Not that many!)
- Stay lateral to the attachment of middle turbinate: Often attached to medial part of cribriform plate / lamella lateralis!



Map of bulla etmoidalis

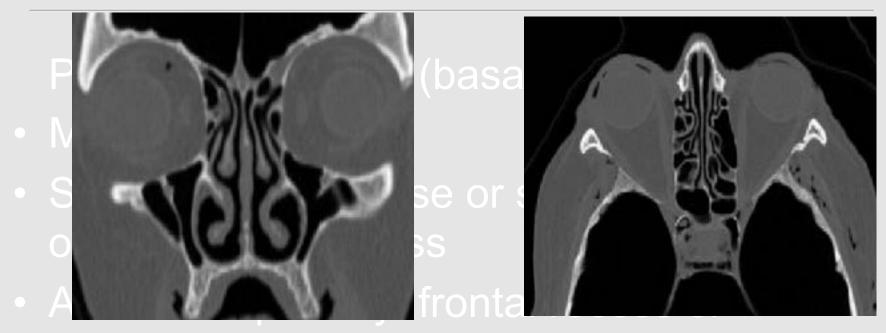

suprabullar cells

Anterior- inferiorly: Infundibulum





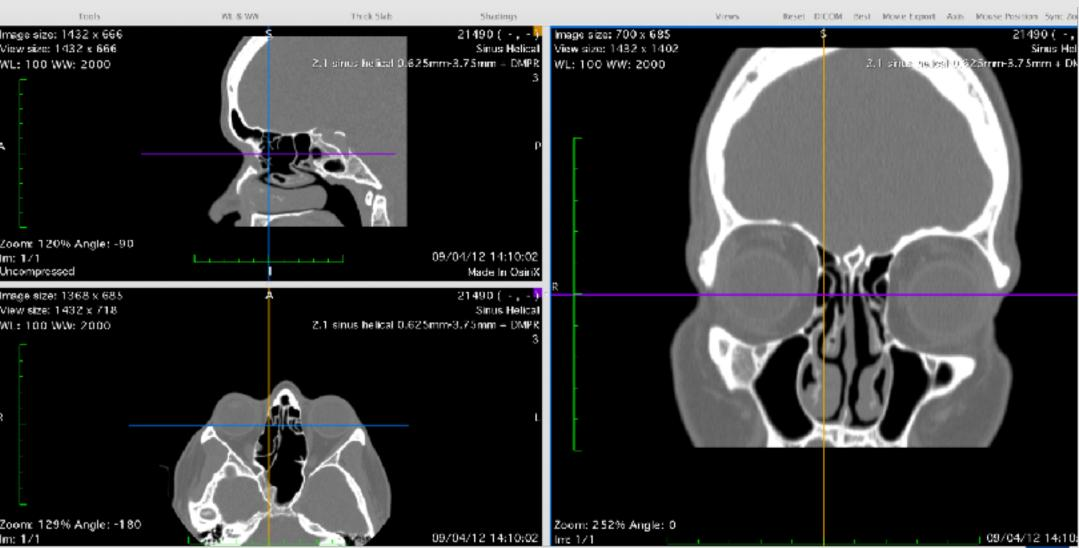





Opening of bulla

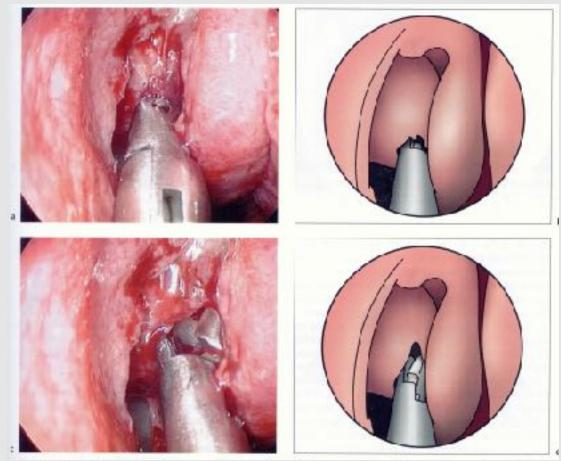



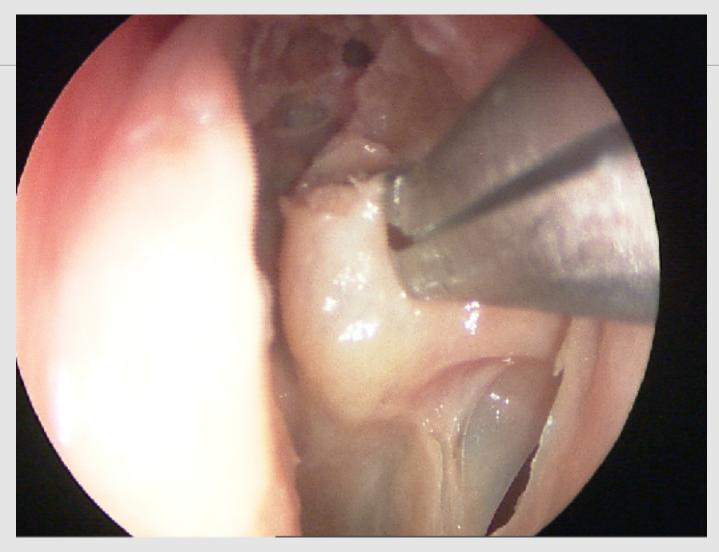

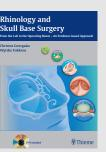



From: Georgalas et al: Rhinology and Skull Base Surgery, Thieme Publications, 2013



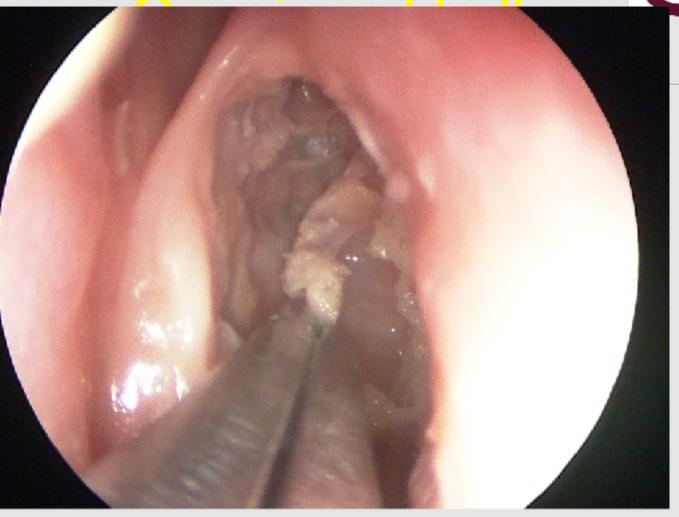

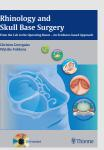



Reducing concha bullosa (pneumatised middle turbinate)

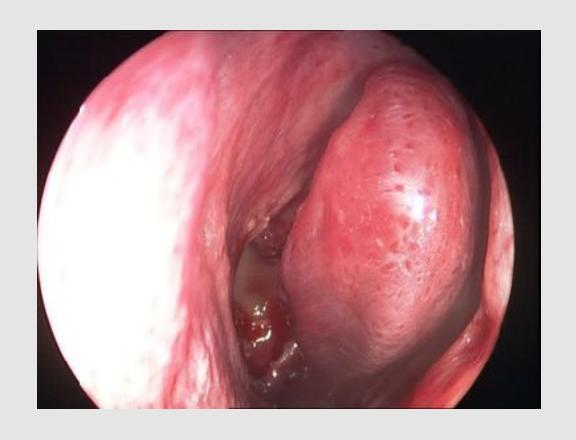



Reducing concha bullosa (pneumatised middle turbinate)

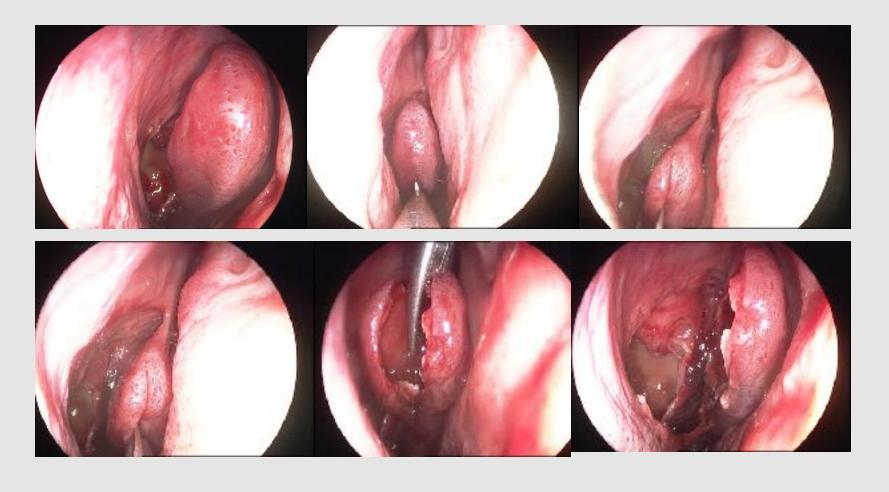



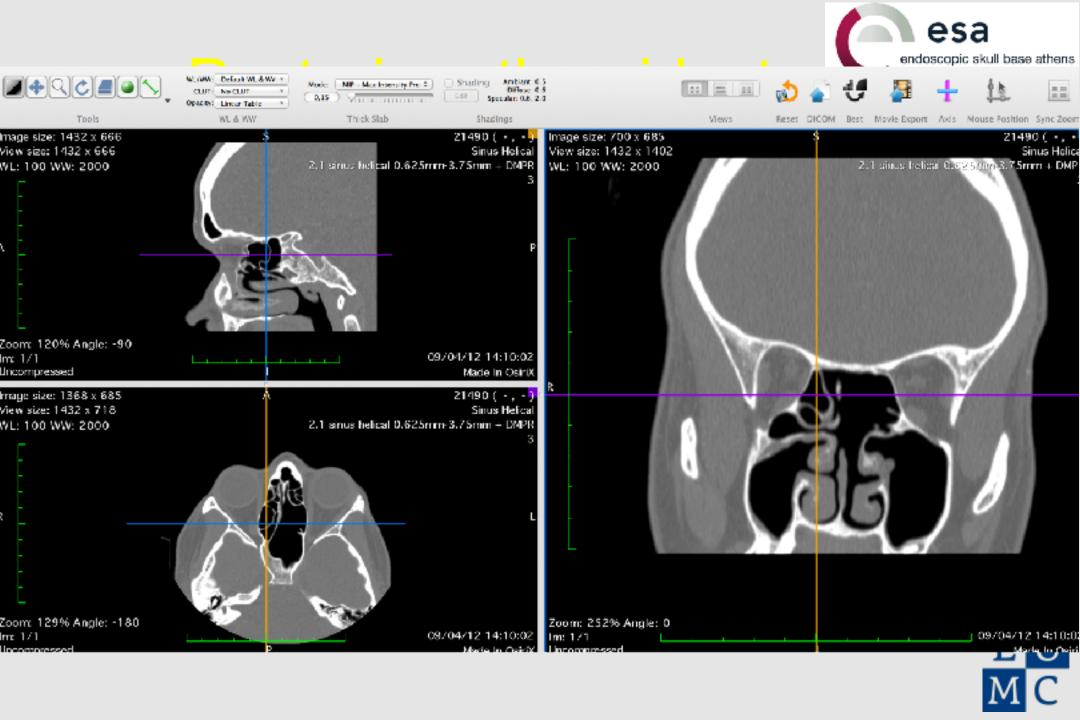

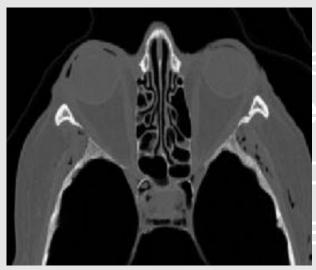

e posterior walla baterior was sterior / infeation / infeation / infeation descriptions and the standard control of the standa

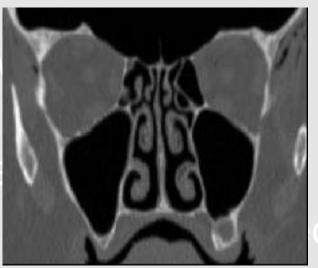







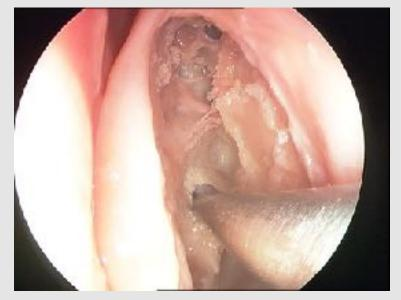

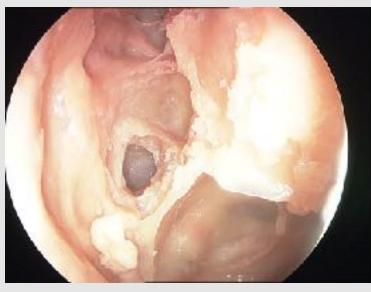

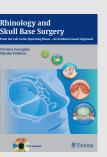



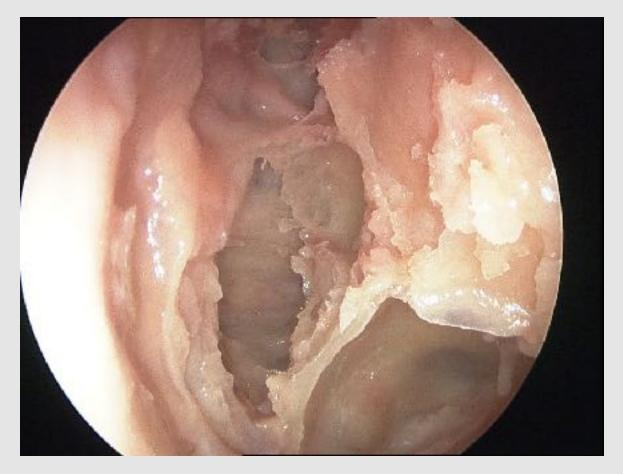

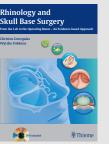



From: Georgalas et al: Rhinology and Skull Base Surgery, Thieme Publications, 2013

 Keep in mind Onodi cell: superolateral to the sphenoid

The optic nerve and carotid artery may lie in this cell



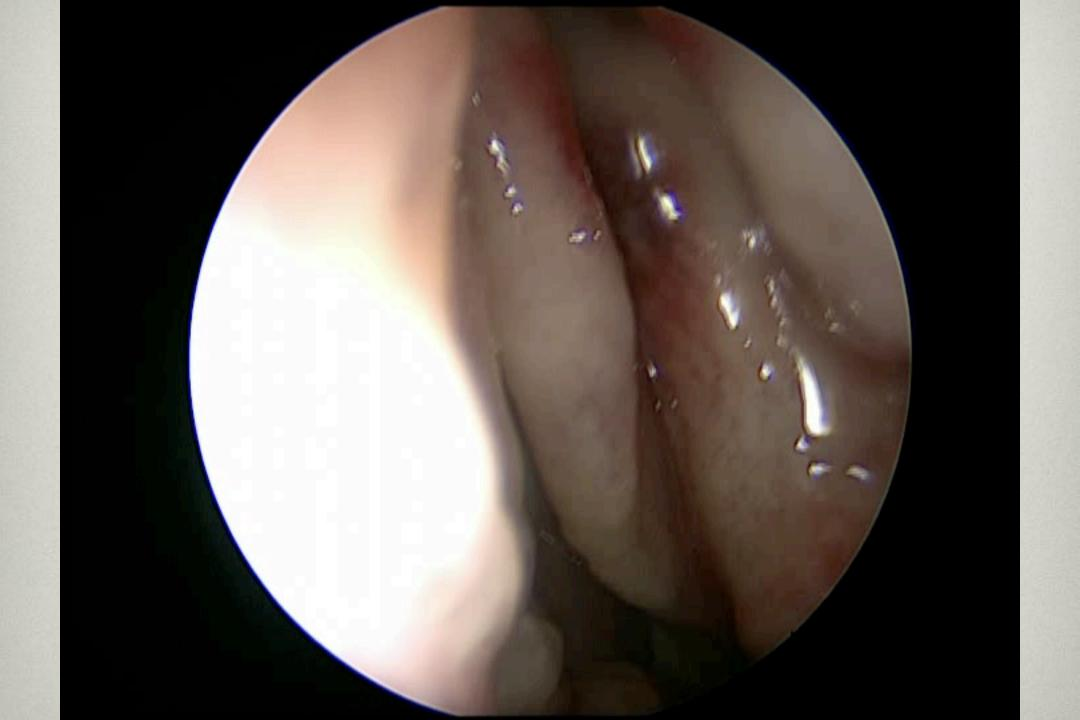

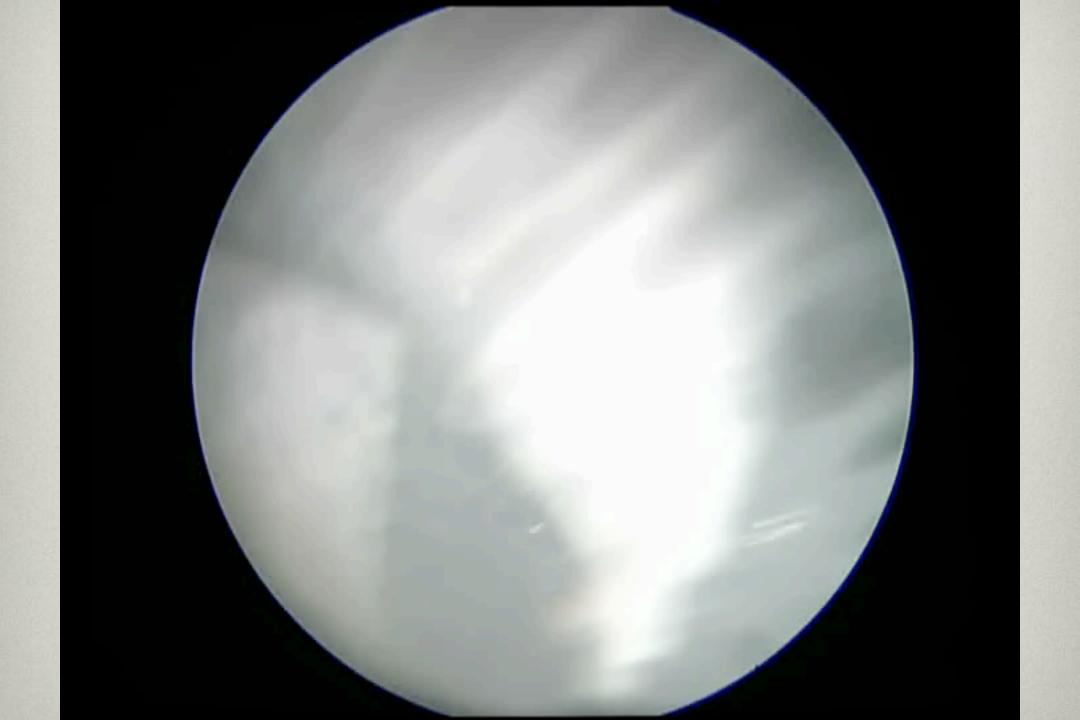

Frontal recess & sinus

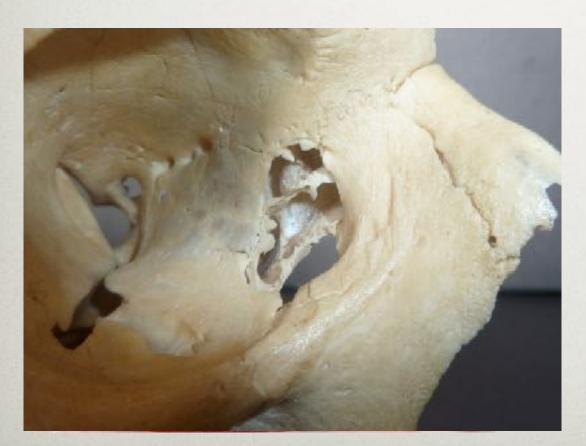

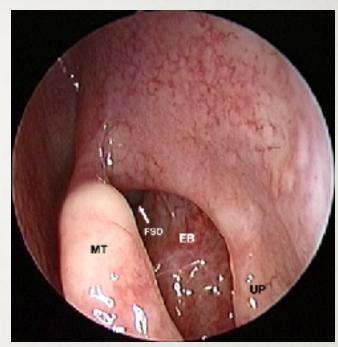

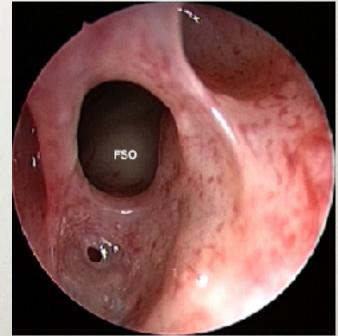

Frontal recess, intrafrontal cells

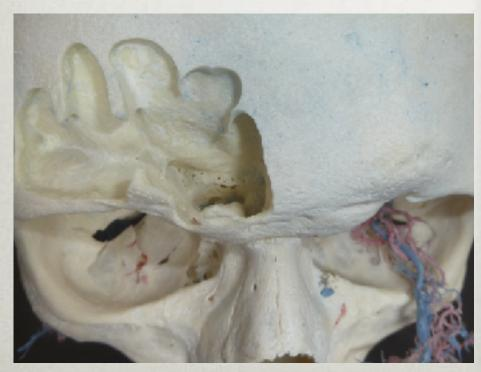

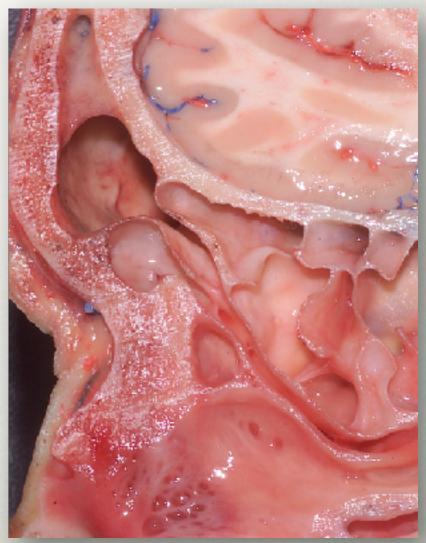

Μετωπιαίο κόλπωμα (recess) endoscopic skull base athens

Επικοινωνία μεταξύ μετωπιαίου κόλπου και ρινικής κοιλότητας. Δεν είναι πόρος με την αυστηρή έννοια του όρου αλλά μάλλον ένα κανάλι ανάμεσα στις πρόσθιες ηθμοειδείς κυψέλες, με τεράστια ποικιλομορφία...

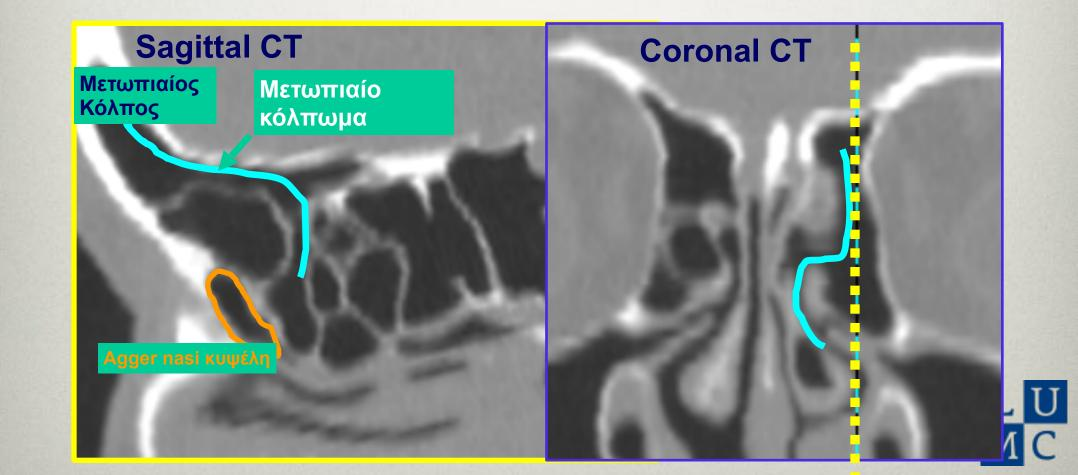

AGGER NASI

- Η πιο πρόσθια ηθμοειδής κυψέ. ethmoidalis....
- Agger nasi- Στην πρόσφυση της
- Ορια

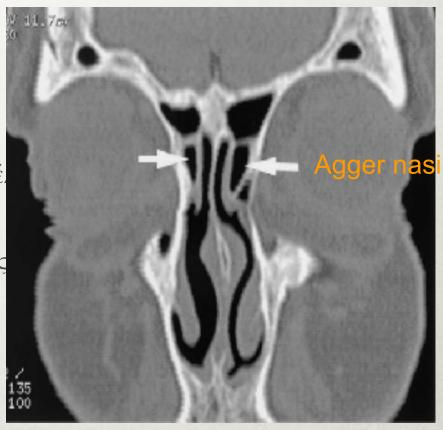



AGGER NASI

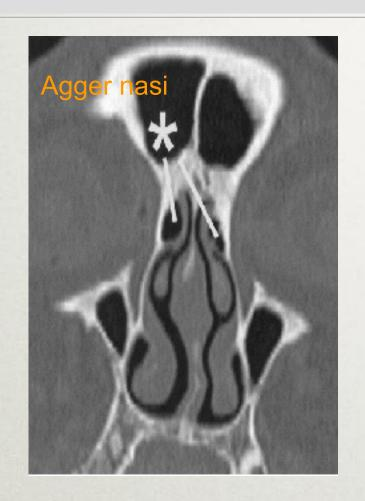

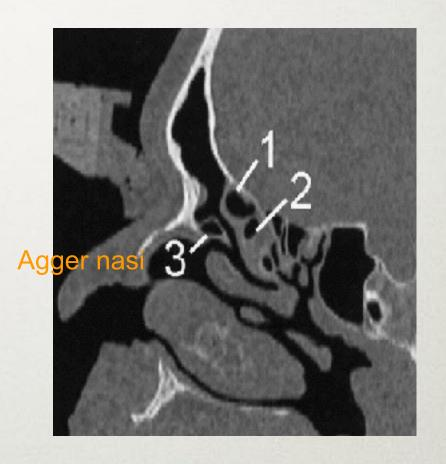





KUHN TYPE II

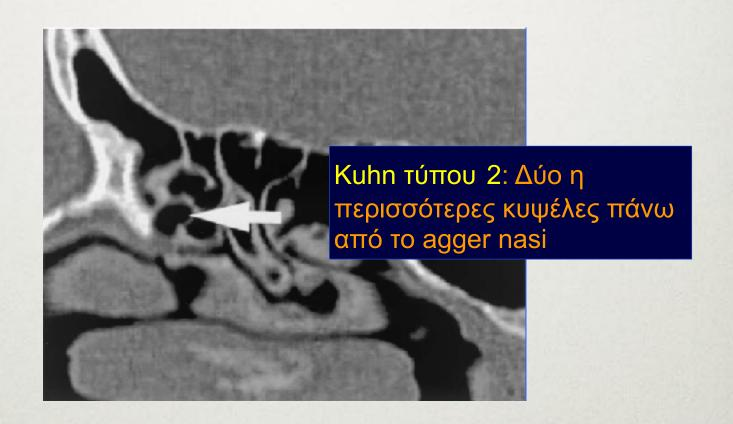





KUHN TYPE III

Kuhn τύπου 3: Μία μοναδική κυψέλη πάνω από το agger nasi που προβάλλει μέσα στον μετωπιαίο κόλπο

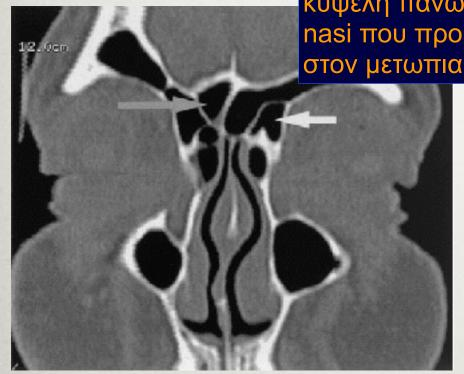

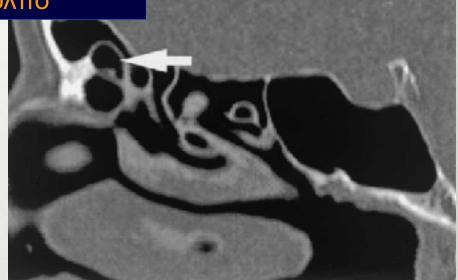





KUHN TYPF IV

Κυhn τύπου 4: Μεμονωμένη κυψέλη μέσα στον μετωπιαίο κόλπο,χωρίς επικοινωνία με τη ρινική κοιλότητα

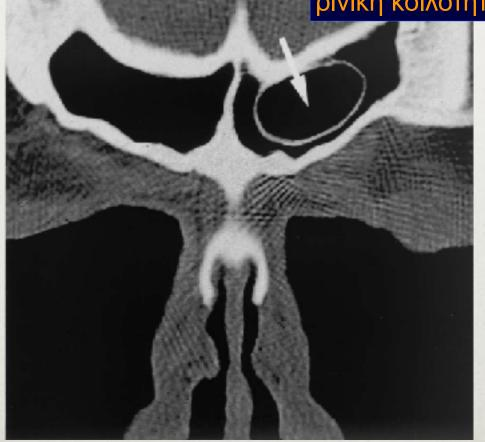



SUPRA - FRONTAL BULLAR endoscopic skull base athens

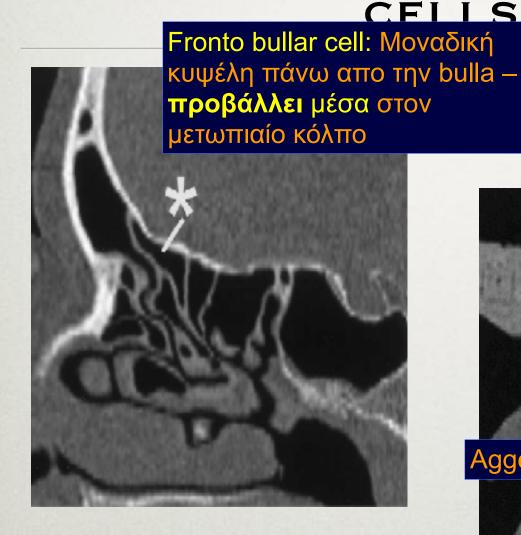

Supra bullar cell: Μοναδική κυψέλη πάνω απο την bulla – δεν προβάλλει μέσα στον μετωπιαίο κόλπο Ethmoid bulla Agger Nasi





KEEP IT SIMPLE....





ΜΙΑ ΝΕΑ ΠΡΟΤΑΣΗ ΤΑΞΙΝΟΜΗΣΗΣ

- Πρόσθιες
 - Υψηλές ("Kuhn 3,4")
 - Χαμηλές ("Kuhn 1,2")
- Οπίσθιες
 - Υψηλές ("frontobullar")
 - Χαμηλές (suprabullar")



rokkeiis vv. et al.

European position paper on the anatomical terminology of the internal nose and paranasal sinuses. Lund VJ, Stammberger H, Fokkens WJ, Beale T, Bernal-Sprekelsen M, Eloy P, Georgalas C, Gerstenberger C, Hellings P, Herman P, Hosemann WG, Jankowski R, Jones N, Jorissen M, Leunig A, Onerci M, Rimmer J, Rombaux P, Simmen D, Tomazic PV, Tschabitscherr M, Welge-Luessen A. Rhinol Suppl. 2014 Mar;(24):1-34.



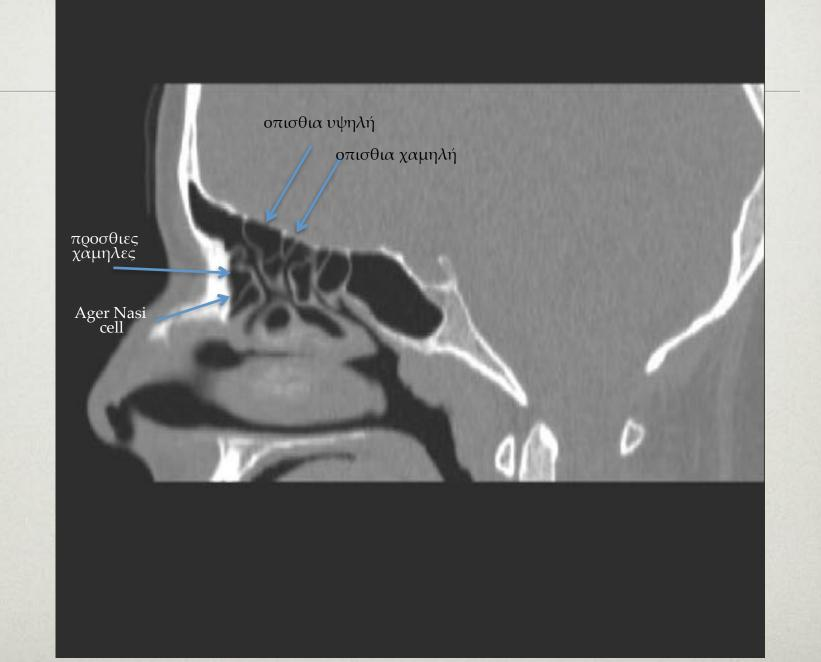

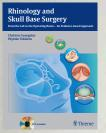

ΤΑΞΙΝΟΜΗΣΗ ΠΡΟΣΕΓΓΙΣΕΩΝ ΣΤΟΝ ΜΕΤΩΠΙΑΙΟ

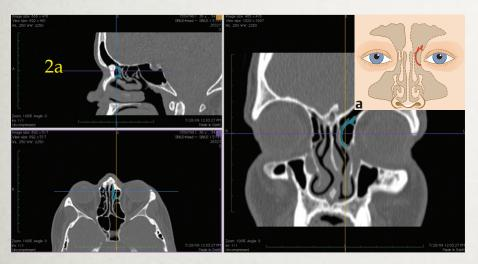

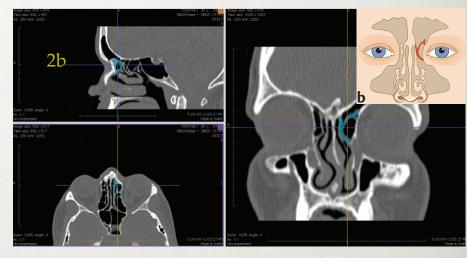

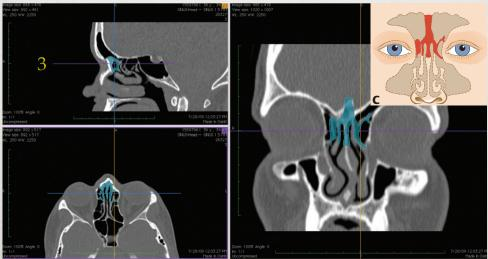

From: Georgalas C: The frontal sinus in - Georgalas C et al: Rhinology and Skull Base surgery, Thieme , 2013

(Primary Surgery)

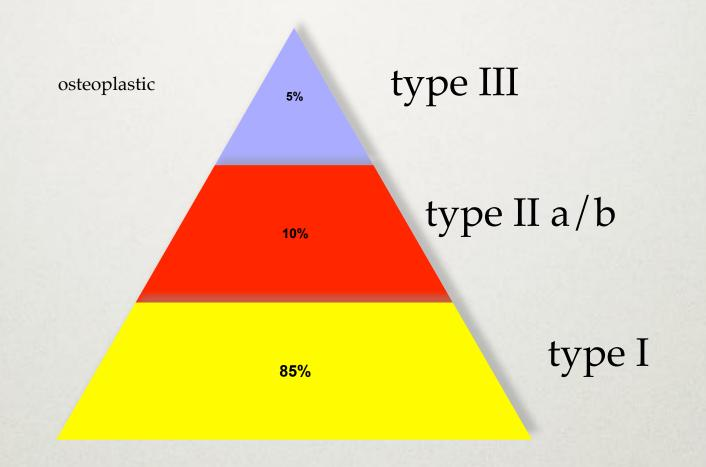

ALL - OR - NONE CONCEPT

- Μετά την είσοδο στονμετωπιαίο, **δεν υπάρχει** επιστροφή
- Μια μικρή τρύπα που ανατράται δια μέσου των οστεοκύστεων του μετωπιαίου κολπώματος οδηγεί νομοτελιακά σε στένωση και ιατρογενή κολπίτιδα
- Η λιγότερο επεμβατική χειρουργικη στο μετωπιαίο πρέπει να περιλαμβάνει ως ελάχιστο την πλήρη αφαίρεση όλων των οστεοκύστεων του μετωπιαίου

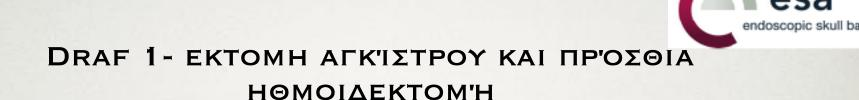

ενδείξεις:

• σχεδόν όλες οι αρχικές επεμβάσεις για μετωπιαία κολπίτιδα



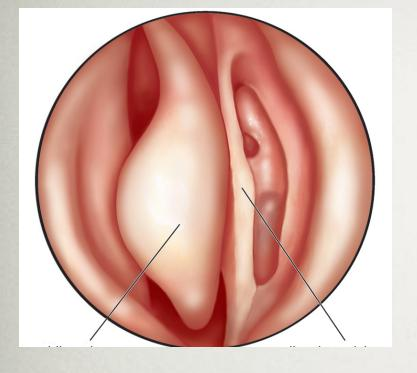

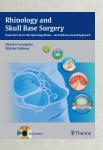

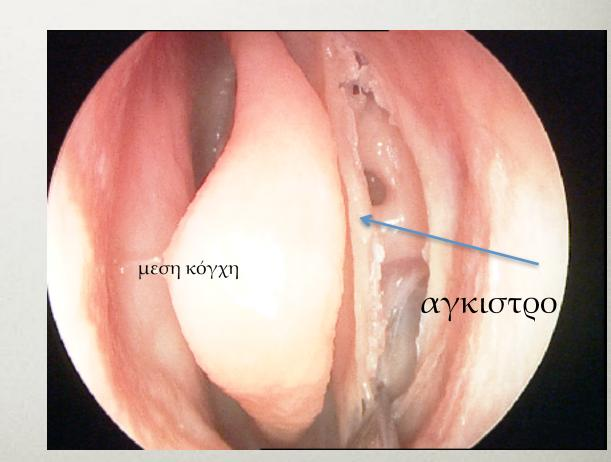

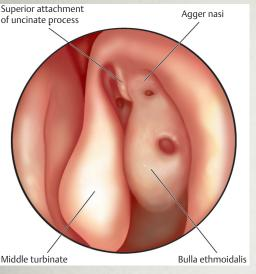

Agger Nasi

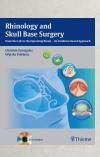

ανω προσφυση αγκιστρου

μεση κογχη

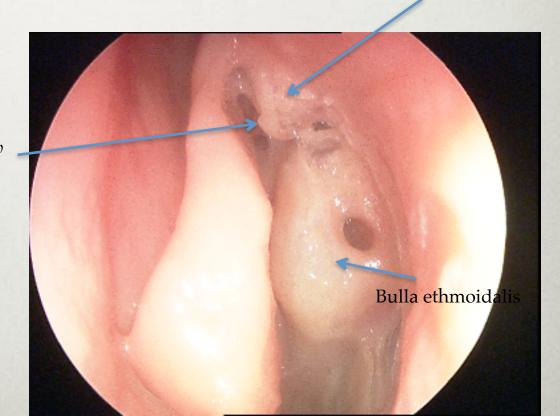

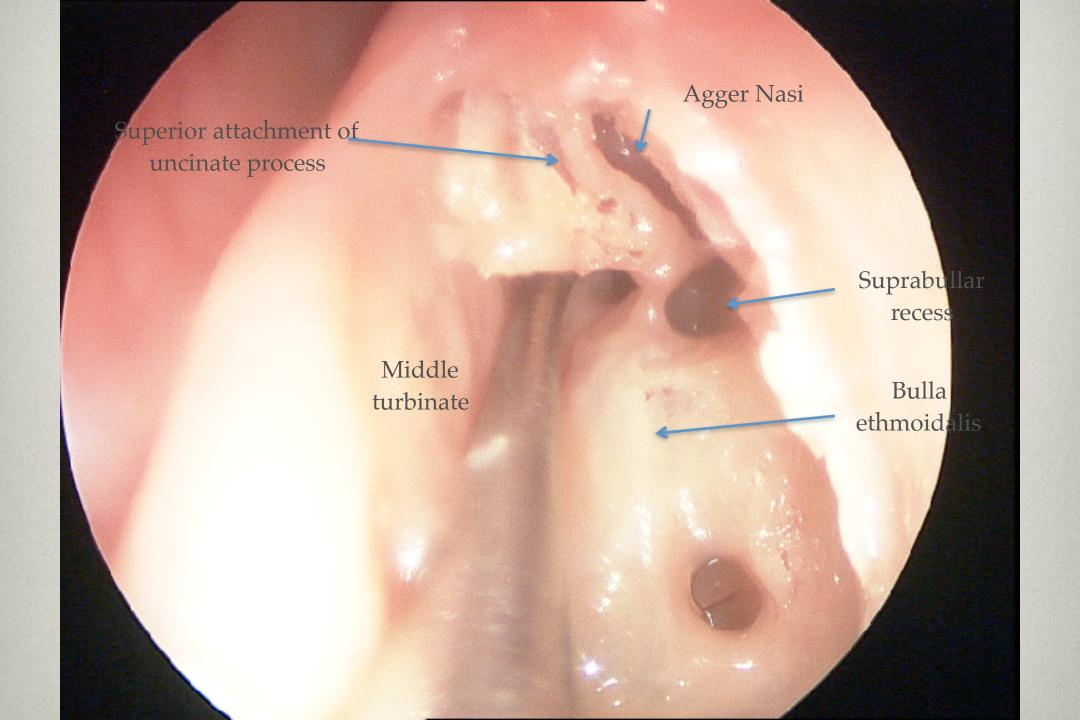



DRAF 2A -"UNCAPPING THE EGG"

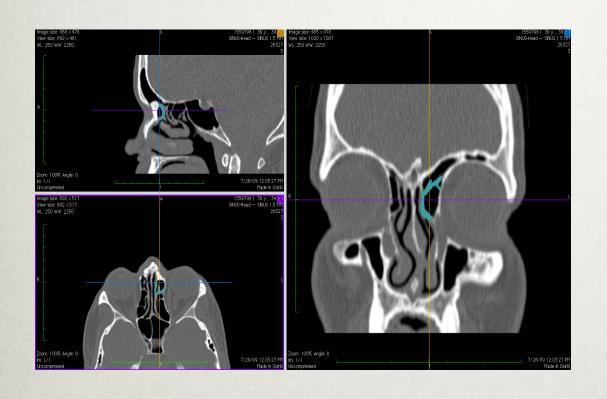

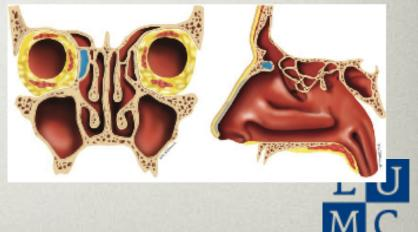

DRAF 2A

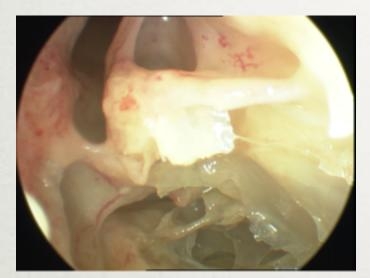

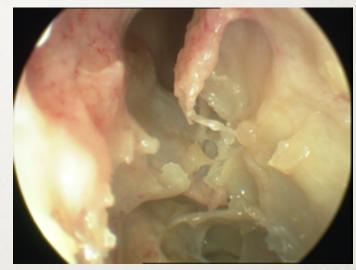

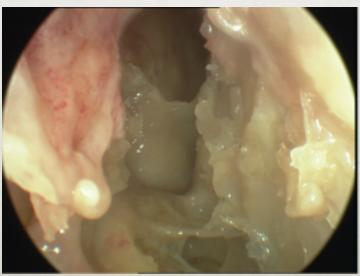





DRAF IIB

• Αφαίρεση (ανάτρηση) όλου του εδάφους του μετωπιαίου κόλπου



DRAF 2B

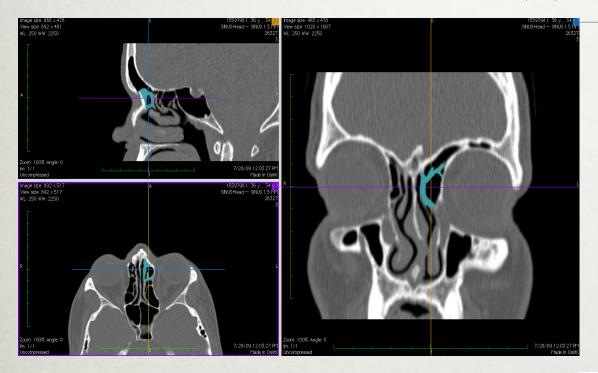

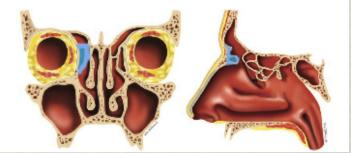



DRILLING IN THE FRONTAL SINUS





DRAF TYHOY 3 -MODIFIED LOTHROP PROCEDURE

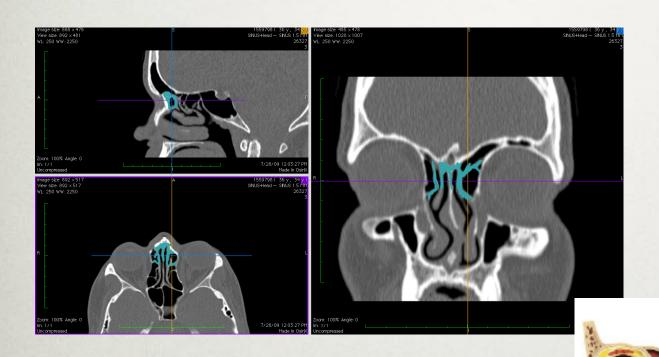





DRAF 2A ΑΜΦΩ

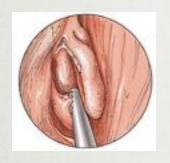

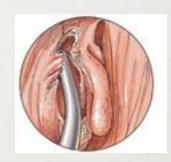

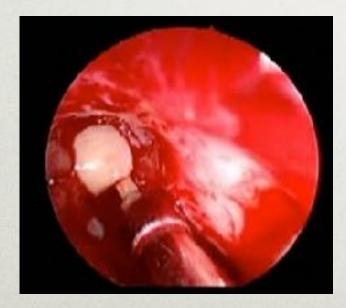

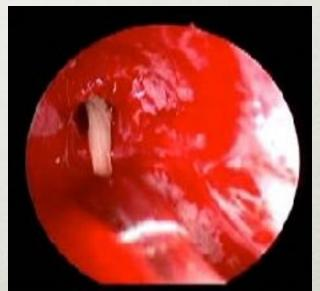



From: Georgalas C: The frontal sinus in - Georgalas C et al: Rhinology and Skull Base surgery, Thieme , 2013



From: Georgalas C: The frontal sinus in - Georgalas C et al: Rhinology and Skull Base surgery, Thieme , 2013

ΜΕΡΙΚΉ ΑΦΑΙΡΕΣΗ ΜΕΣΗΣ ΚΟΓΧΗΣ

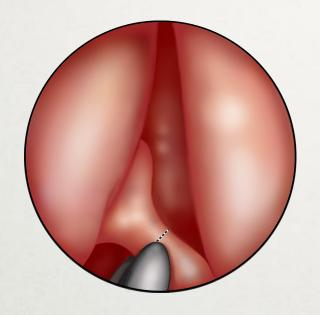

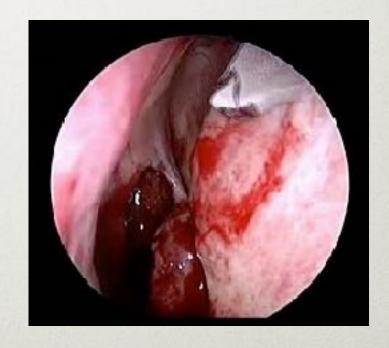





"ΠΑΡΑΘΥΡΟ" ΔΙΑΦΡΑΓΜΑΤΟΣ





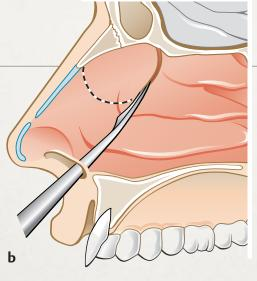

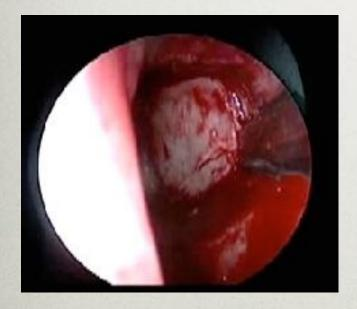

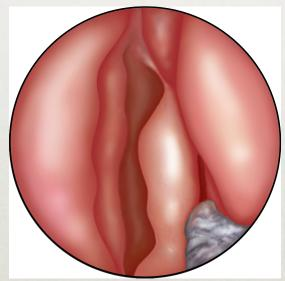

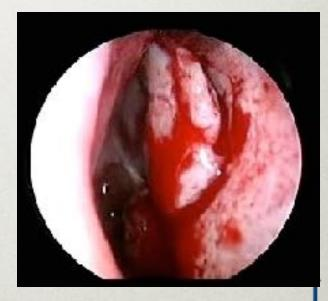

From: Georgalas C: The frontal sinus in - Georgalas C et al: Rhinology and Skull Base surgery, Thieme , 2013





ΕΝΟΠΟΙΗΣΗ ΤΩΝ ΜΕΤΩΠΙΑΙΩΝ ΔΟΥΛΕΥΟΝΤΑΣ ΜΕΣΑ ΑΠΟ ΤΟΥΣ ΔΥΟ ΡΩΘΩΝΕΣ

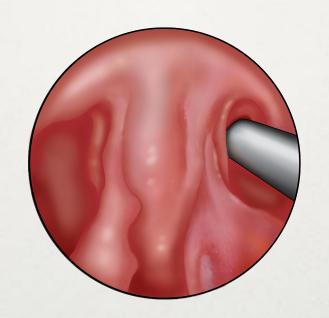

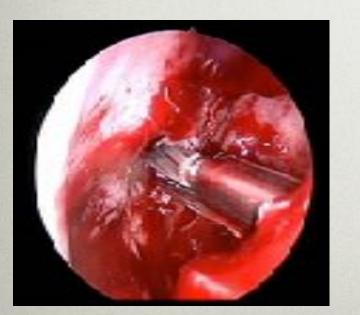





AΦAIPEΣH NASAL BEAK

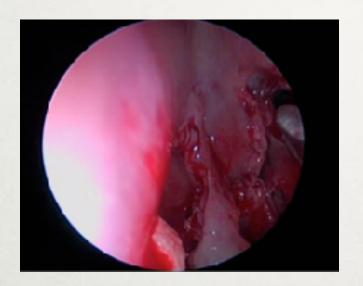

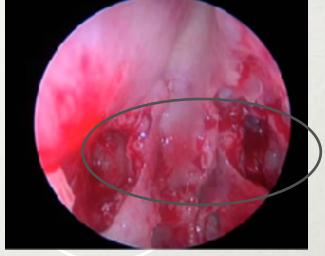

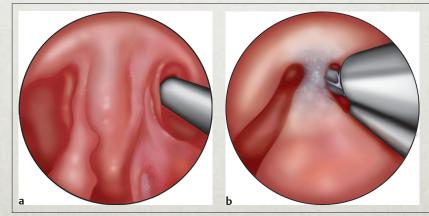



From: Georgalas C: The frontal sinus in - Georgalas C et al: Rhinology and Skull Base surgery, Thieme , 2013



ΤΟ ΝΕΟ-ΣΤΟΜΙΟ ΜΕΓΙΣΤΟΠΟΙΕΊΤΑΙ

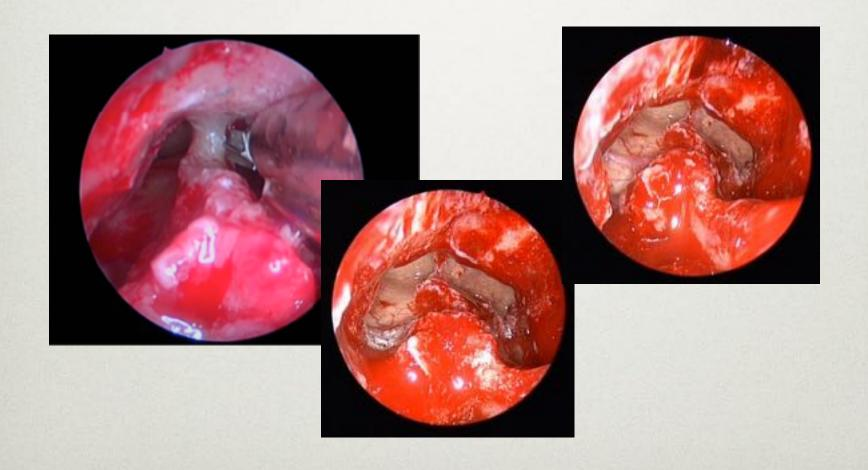



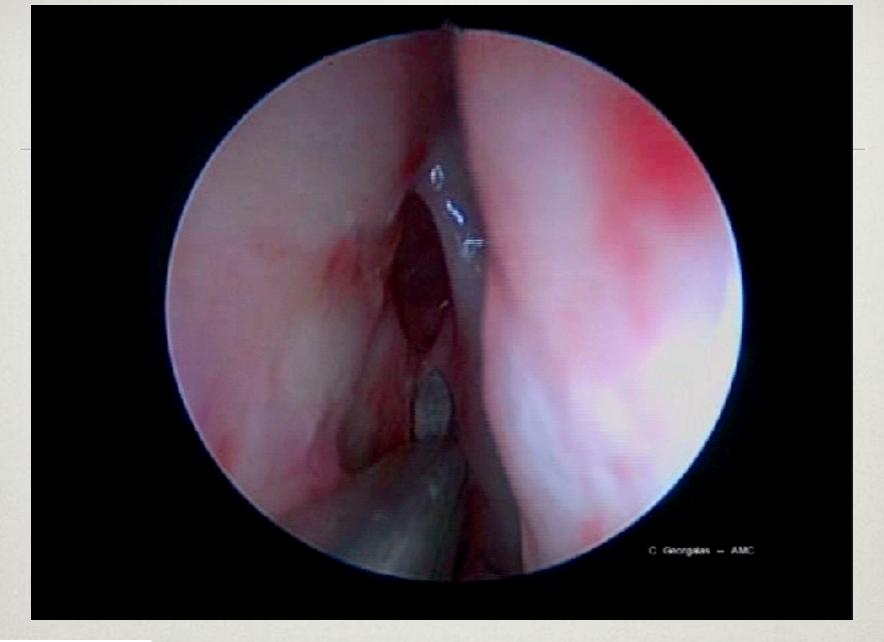





Ethmoidal arteries

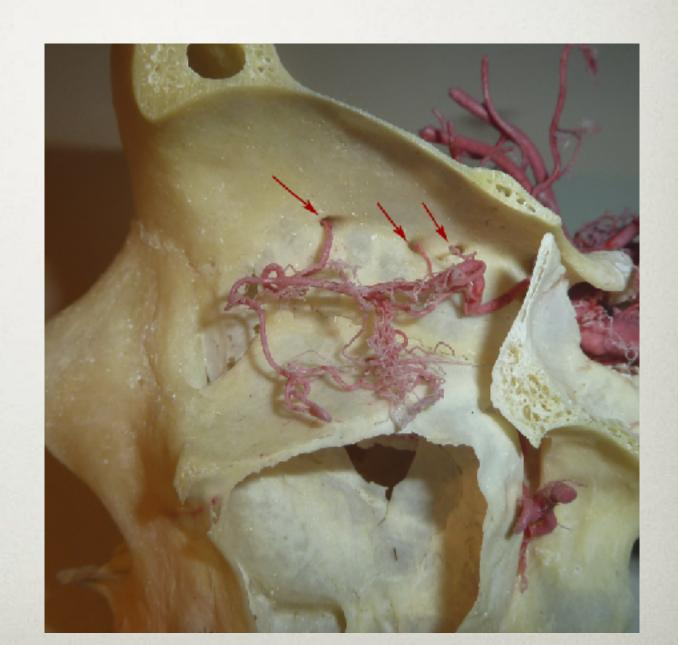

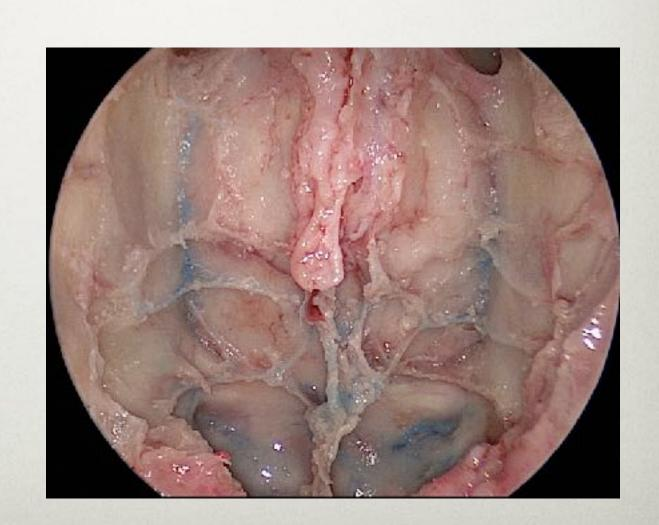

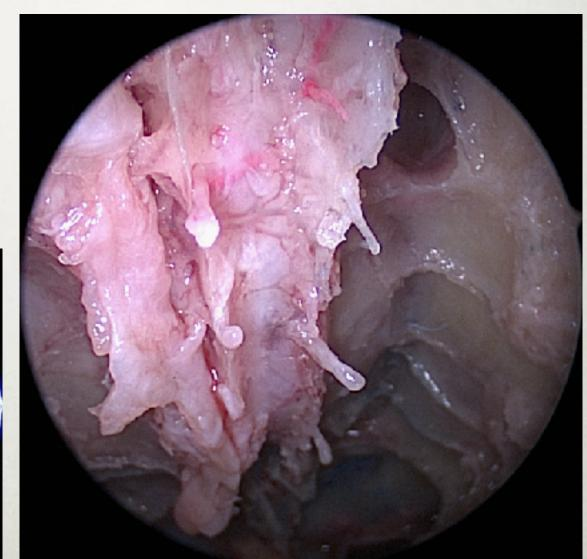

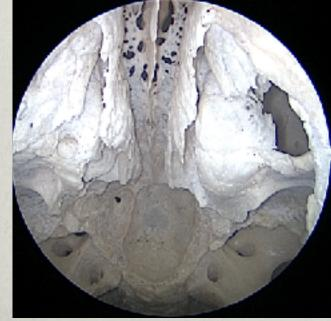

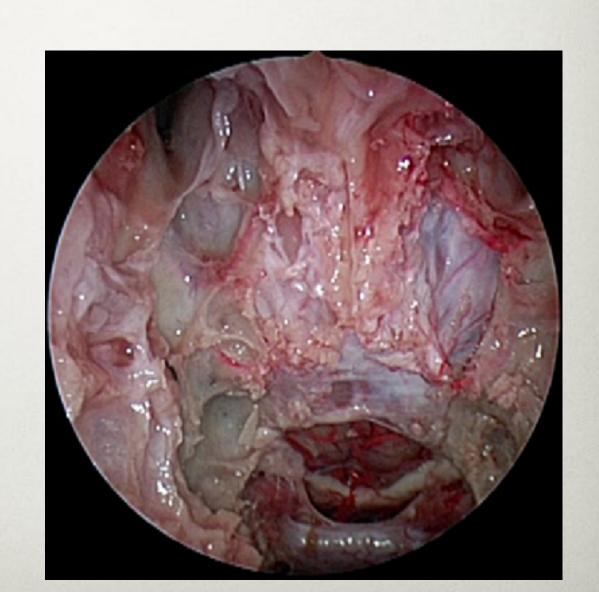

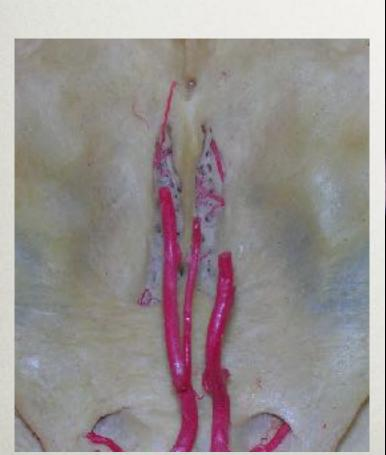

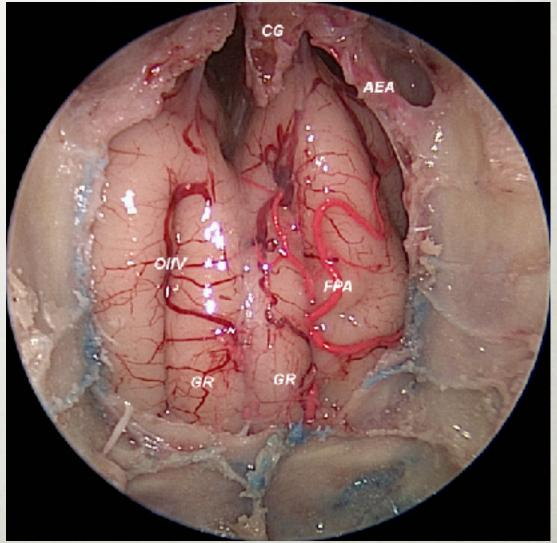

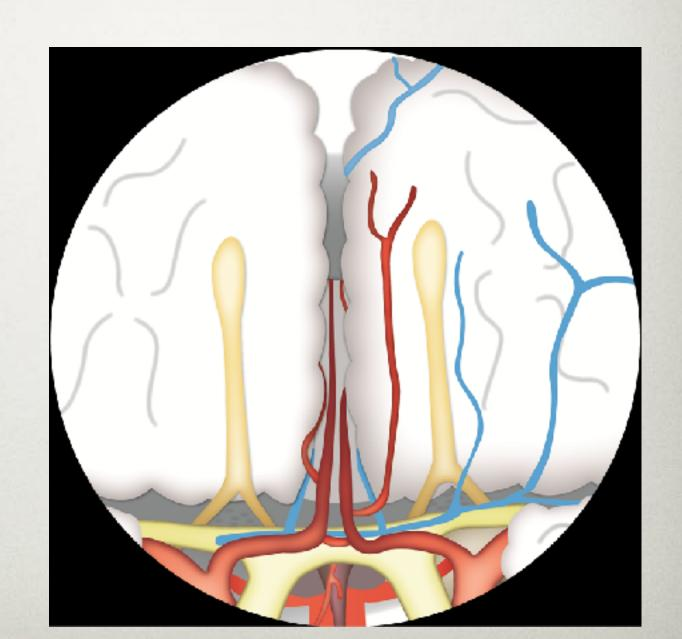

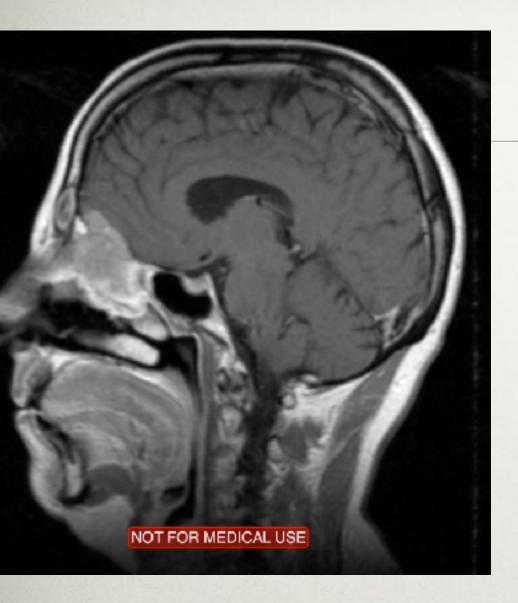

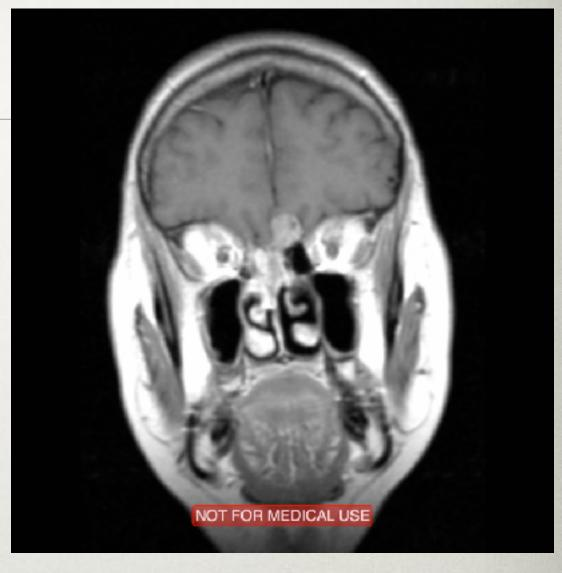





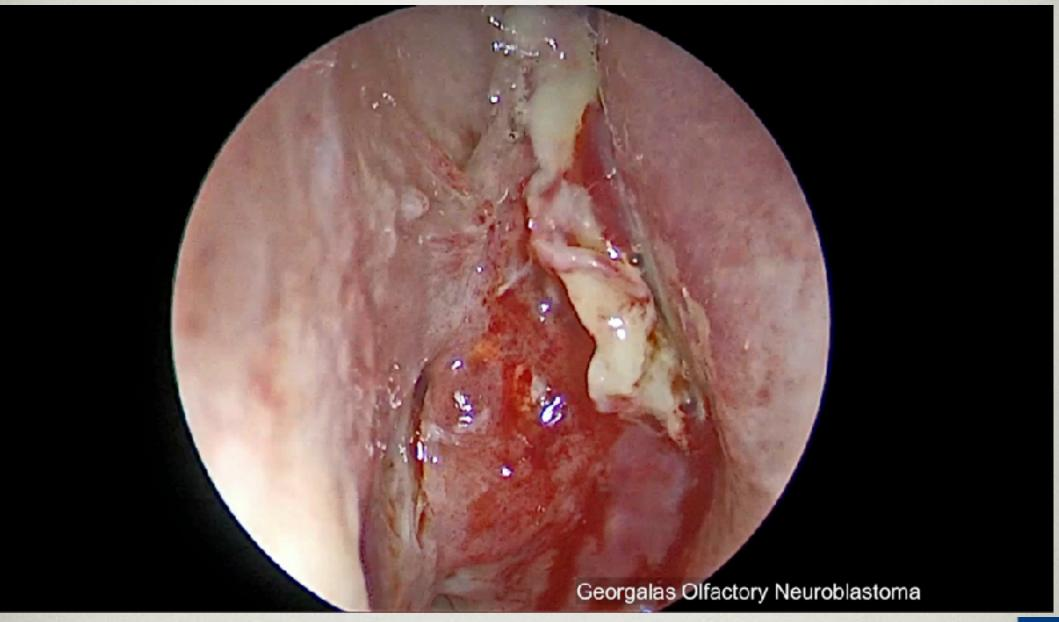





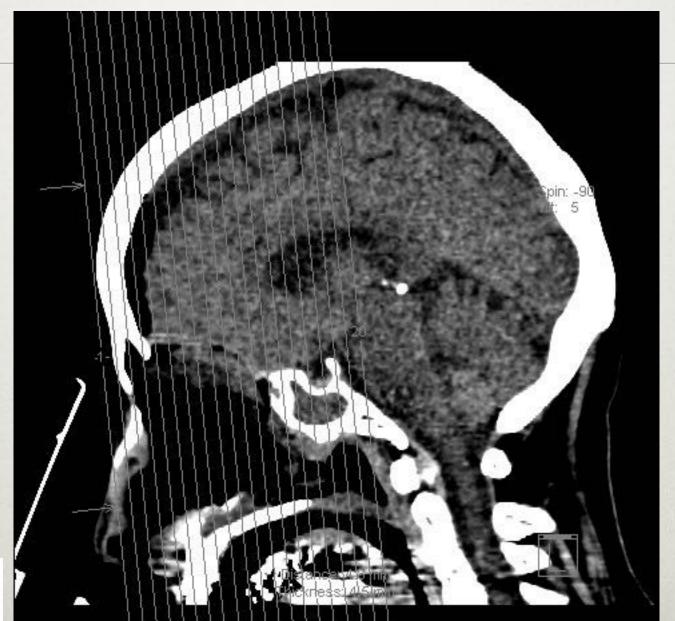





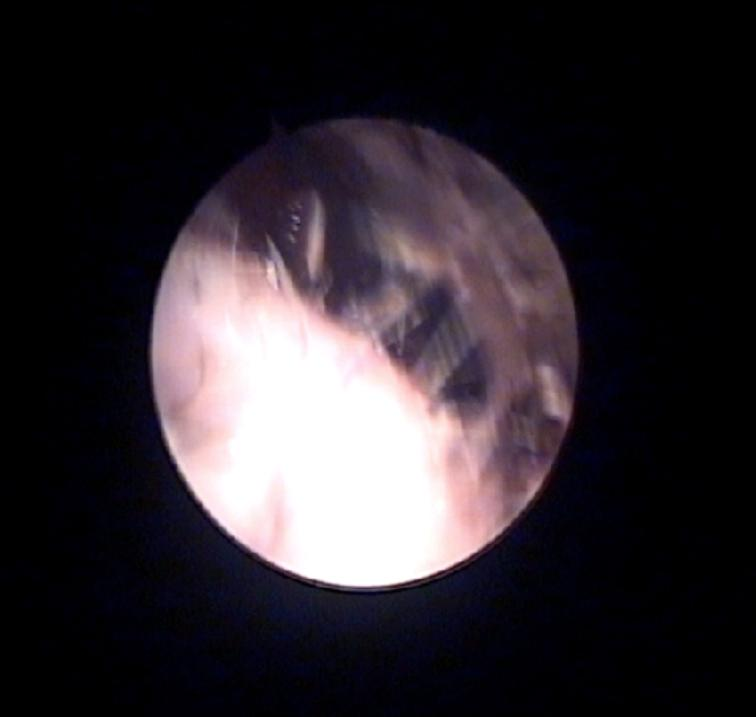





TRANSCRIBRIFORM

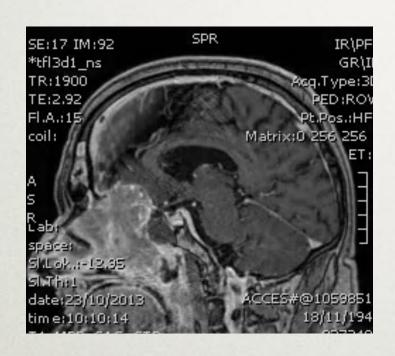

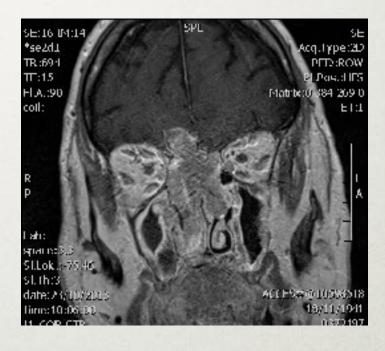







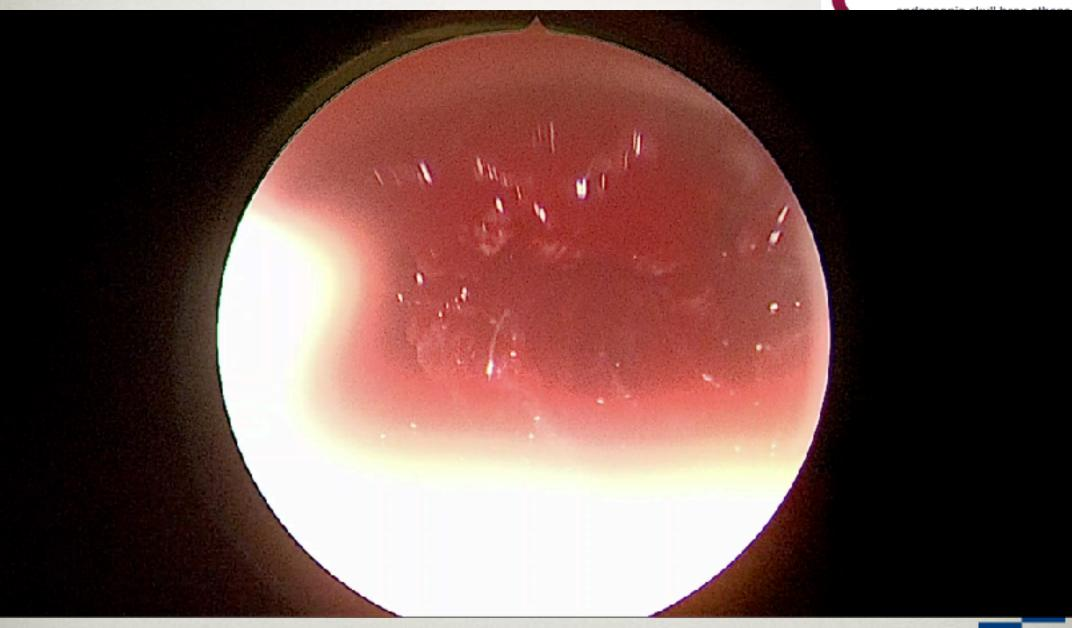



DRAF 3 - ANTERIOR ACCESS

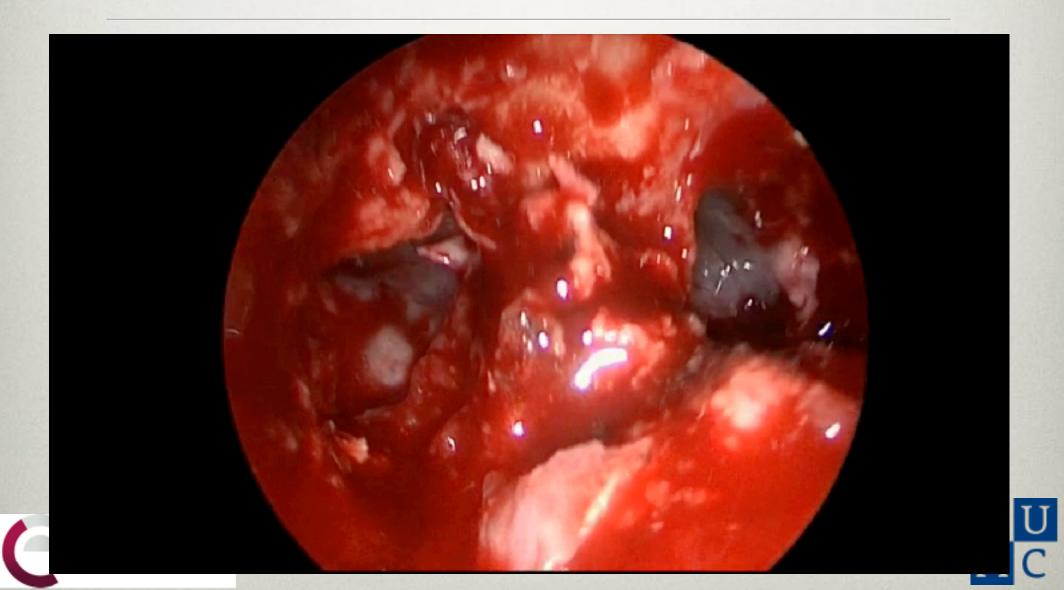

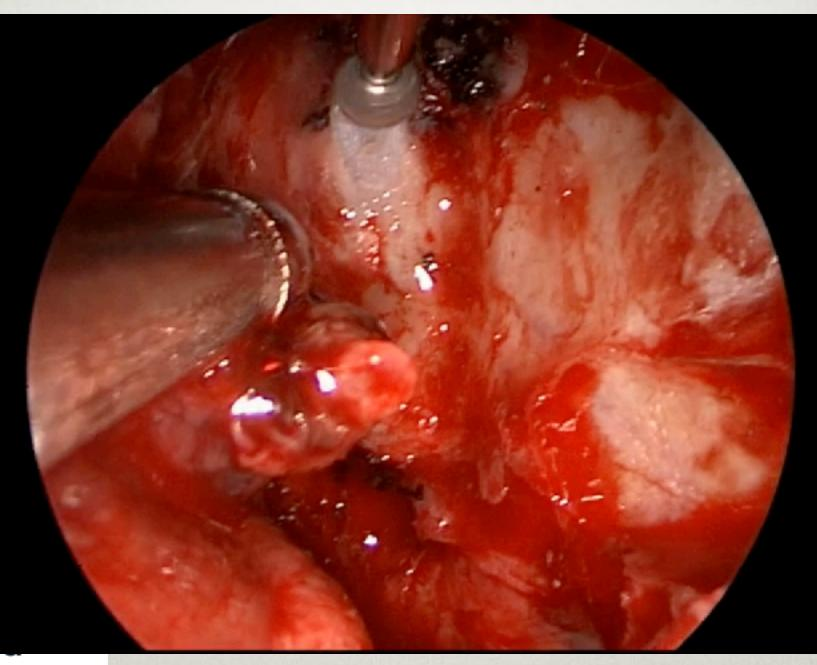

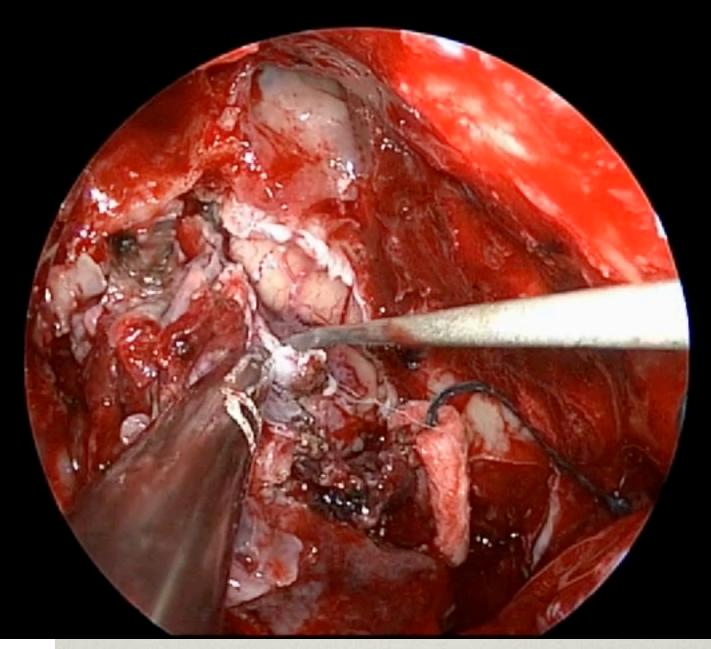

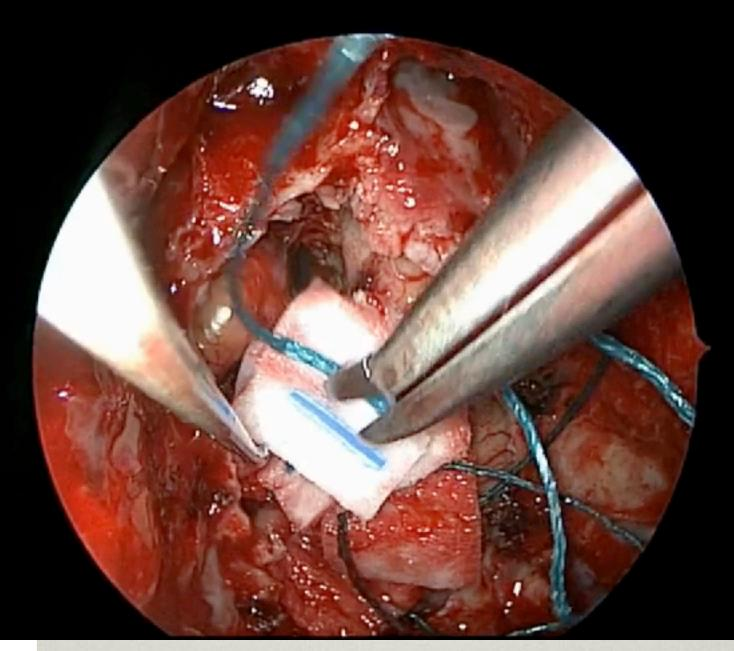

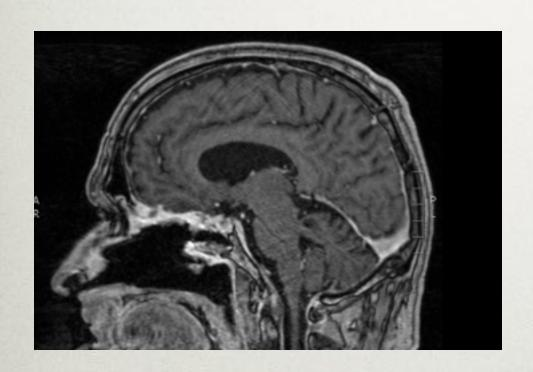

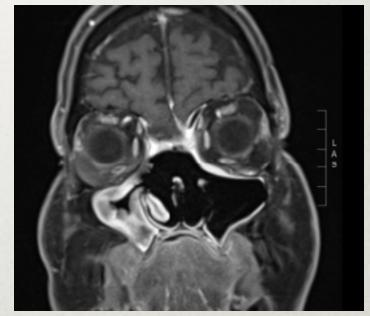





Sphenoid sinus

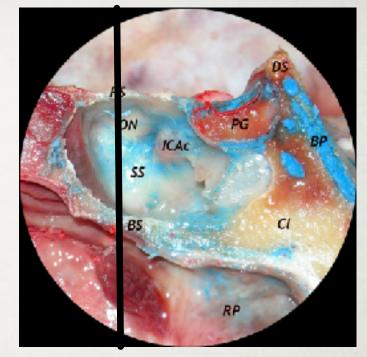

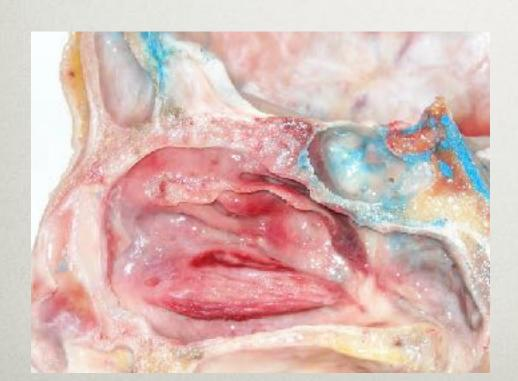

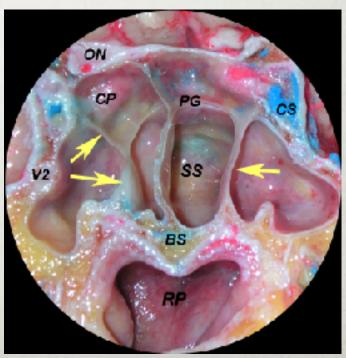

Sphenoid sinus (osteology)

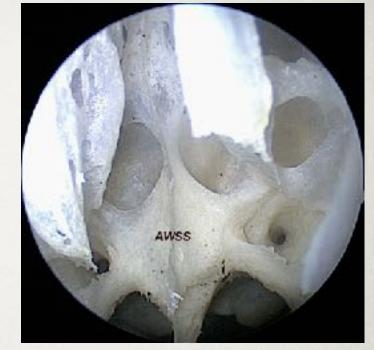

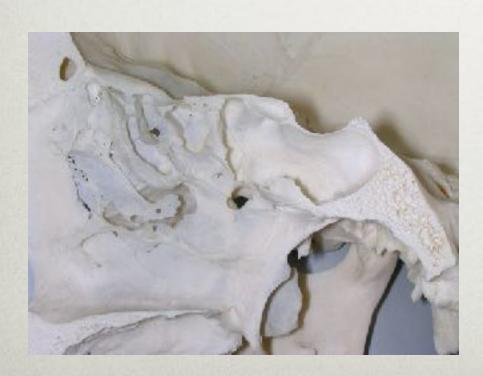

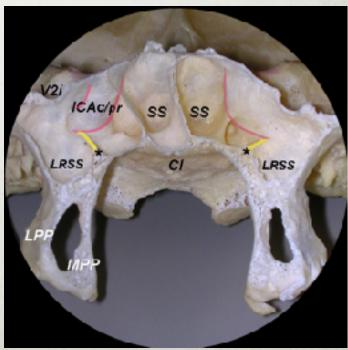

Sphenoid sinus Monolateral vs bilateral

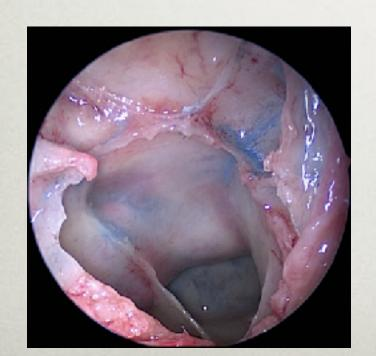

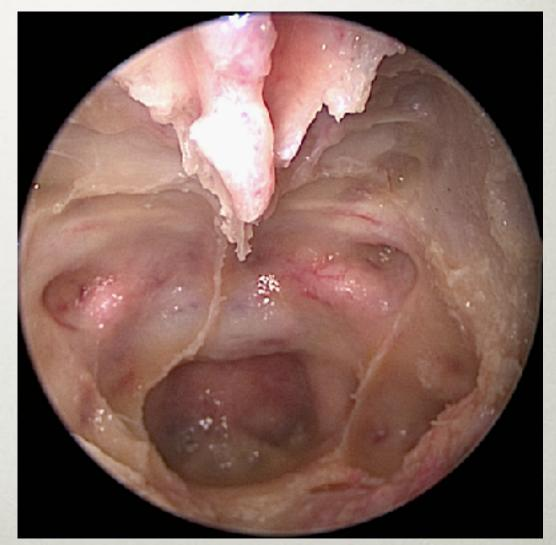

Sphenoid sinus lateral relationship

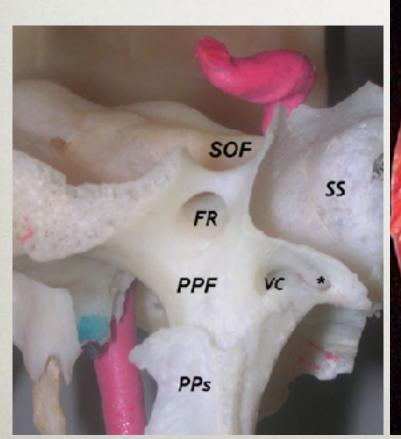

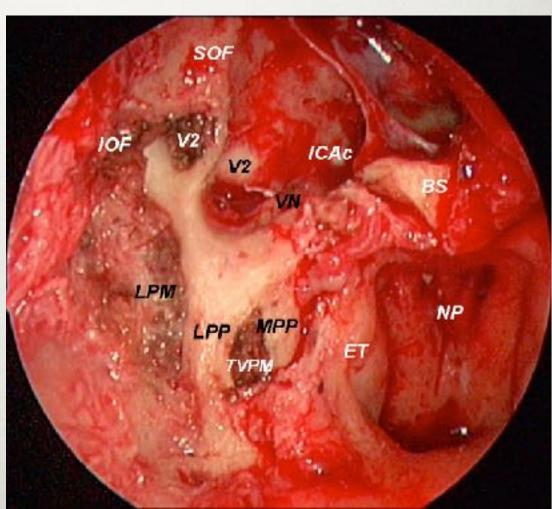

Sphenoid sinus
Different degree of pneumatization



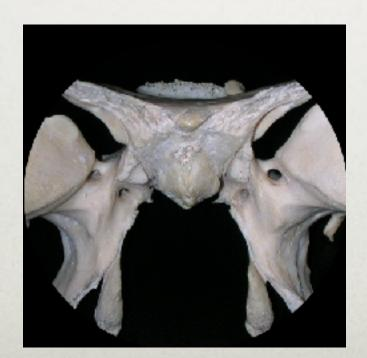

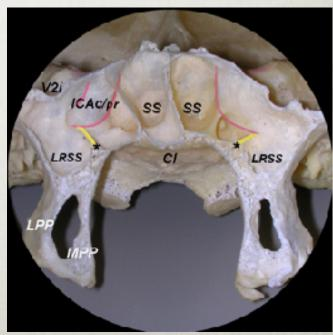

Sphenoid sinus Lateral recess

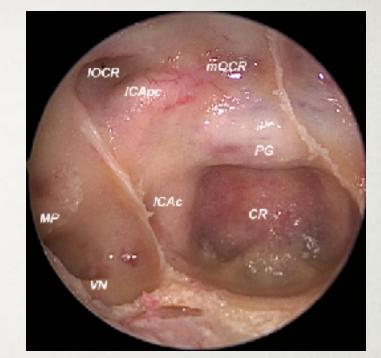

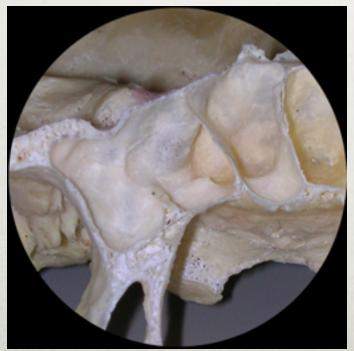

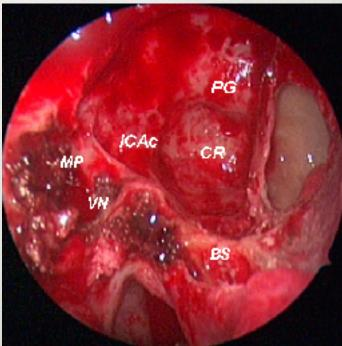

Sphenoid sinus Below vs above

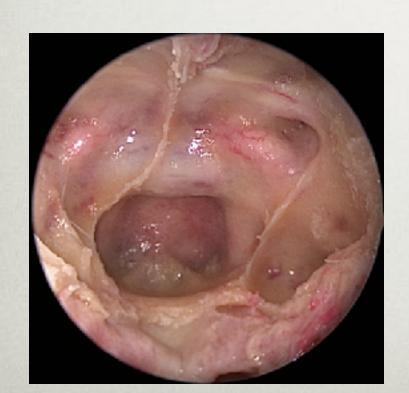

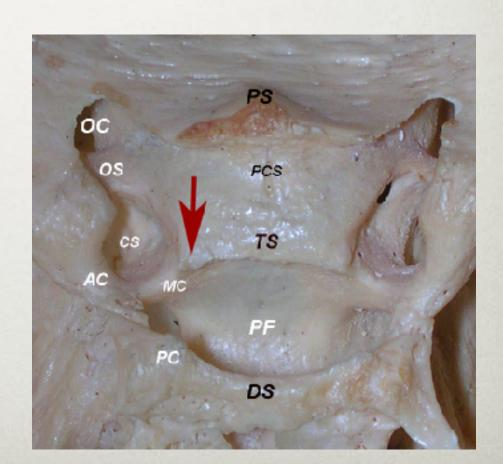

Sphenoid sinus_critical relationship

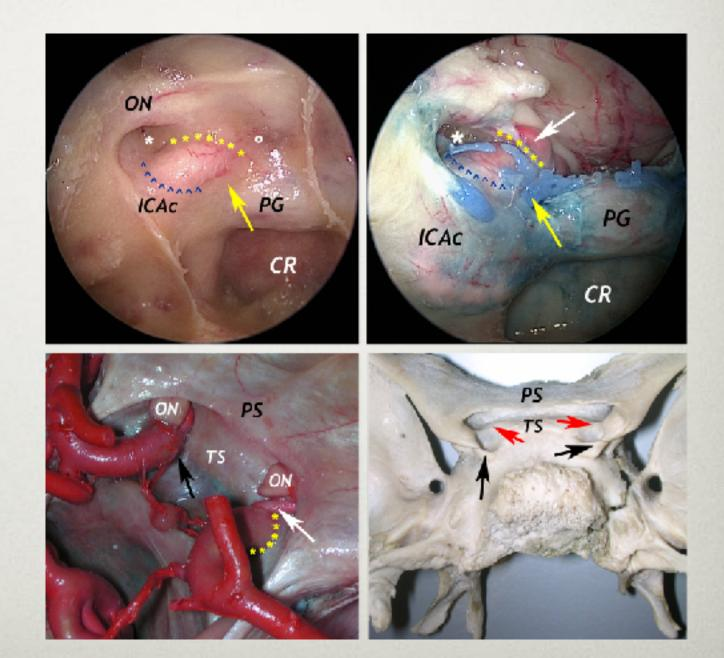

Sphenoethmoidal recess

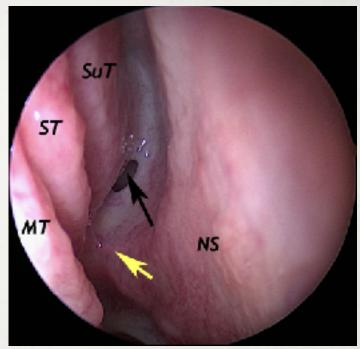

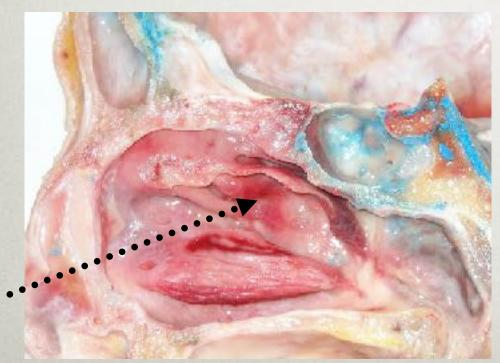

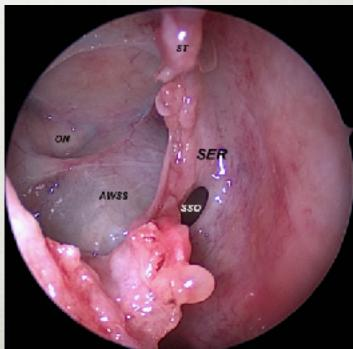

Onodi Cell

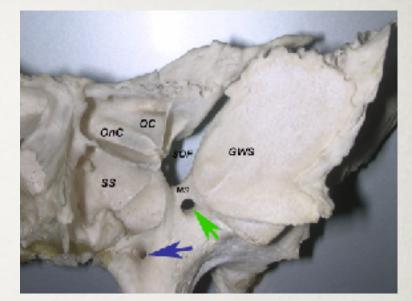

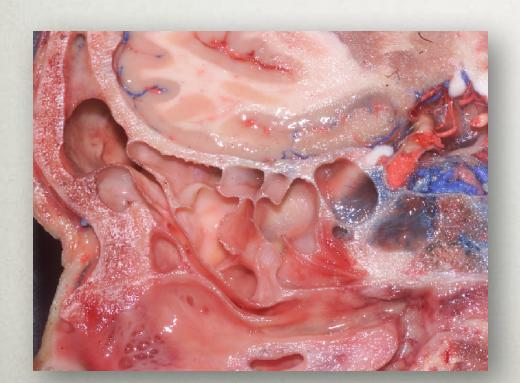

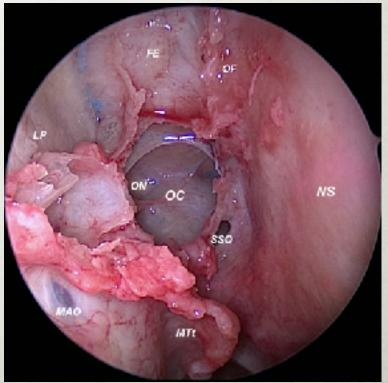



ΣΦΗΝΟΕΙΔΉΣ

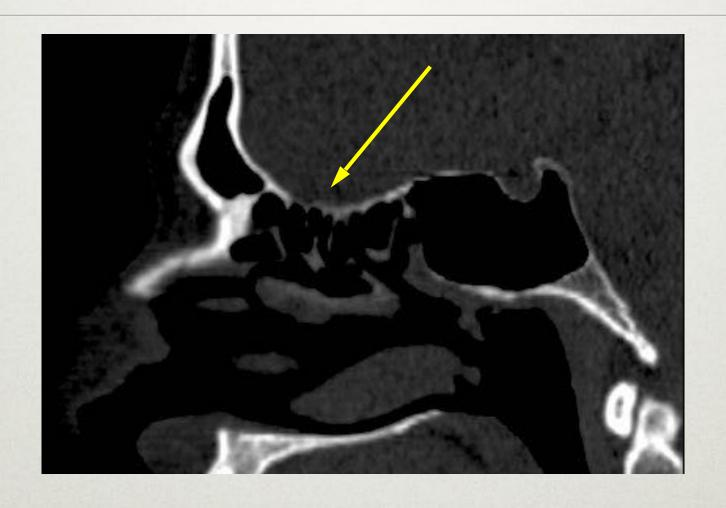





ΣΦΗΝΟΕΙΔΕΚΤΟΜΉ

Η πρόσθια επιφάνεια του σφηνοειδούς είναι περιπου 8 εκ από την ρινική άκανθα και σε 15° γωνία με την βάση της ρινικής κοιλότητας





ΣΦΗΝΟΕΙΔΕΚΤΟΜΉ

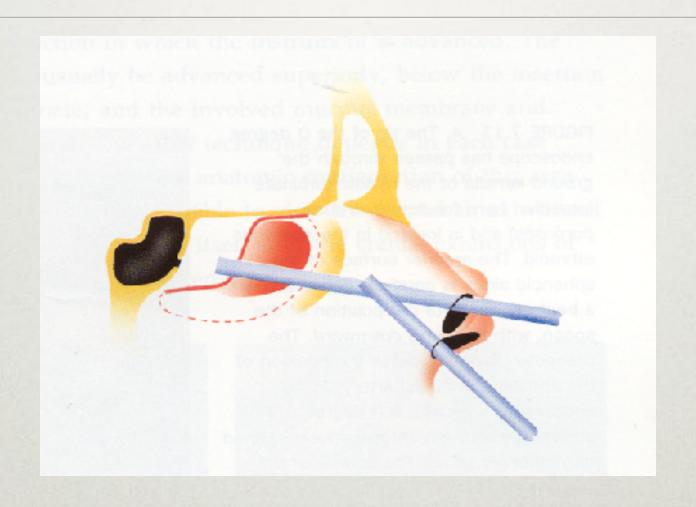





ΤΈΣΣΕΡΕΙΣ ΤΡΌΠΟΙ ΝΑ ΕΙΣΈΛΘΕΙΣ κull base athens ΣΤΟ ΣΦΗΝΟΕΙΔΉ

Α. Ανω κόγχη

- Μετακίνησε επί τα εκτός την μέση κόγχη.
- Πίσω και πάνω απο την μέση κόγχη ειναι ορατη η άνω κόγχη.
- Επί τα εντός είναι το στόμιο του σφηνοειδούς





ΤΈΣΣΕΡΕΙΣ ΤΡΌΠΟΙ ΝΑ ΕΙΣΈΛΘΕΙΣ ΣΤΟ ΣΦΗΝΟΕΙΔΉ

Β. Ρινοφάρυγγας-οπίσθιες χοάνες

- Ακολούθησε τον οινοφάουγγα
- Βρες την οπίσθια χοάνη (ακριβώς εκεί που απο το οπίσθιο τοιχωμα απο κατακόρυφο γίνεται οριζόντιο)
- 1 με 1.5 εκατοστά πιο πάνω είναι το στομιο (4-5 φορές η διάμετρος αναρόφησης)



ΤΈΣΣΕΡΕΙΣ ΤΡΌΠΟΙ ΝΑ ΕΙΣΈΛΘΕΙΣ ΣΤΟ ΣΦΗΝΟΕΙΔΉ

Γ. Μέσω του ρινικου διαφράγματος –rostrum (πιο ασφαλής)

- Αφαίρεσε τον βλενογόνο από το rostrum
- Ακολούθησε το οστό προς τα πλάγια
- Το στόμιο είναι 0.5 1 εκ από το διάφραγμα





ΤΈΣΣΕΡΕΙΣ ΤΡΌΠΟΙ ΝΑ ΕΙΣΈΛΘΕΙΣ ΣΤΟ ΣΦΗΝΟΕΙΔΉ

Και ο λιγότερος ασφαλής τρόπος

Δ: Μέσω οπισθιων ηθμοιειδών

Διάτοησε τη τελευταία ηθμοειδή κυψέλη σε κατεύθυνση οπίσθια και μέση – ΑΝΤΕΝΔΥΚΝΕΙΤΑΙ!!!





ΣΦΗΝΟΕΙΔΕΚΤΟΜΉ

Ο οπίσθιος οινικός κλάδος της πτεουγουπερώιας αρτηρίας διατρέχει το πρόσθιο τοίχωμα του σφηνοειδούς

Ενοχλητική αιμοραγία



Διαφραγμάτια του σφηνοειδούς encoupro and passe athens



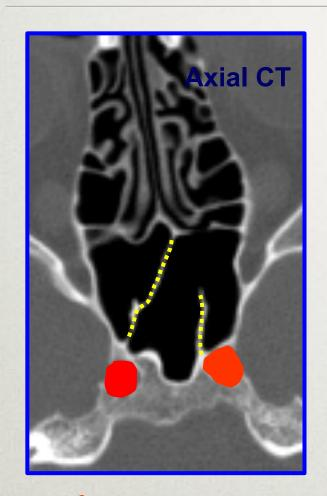

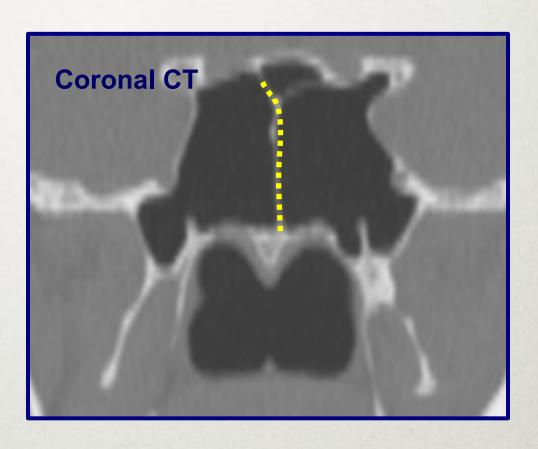



Προ – εφιππίου τμήμα της έσω καρωτίδας



Η έσω καρωτίδα είναι ευάλωτη encuencia athens

Η έσω καρωτίδα μπορεί να προβάλλει ή να μην καλύπτεται με οστό Τα διαφραγμάτια σχεδόν πάντα καταλήγουν στην έσω καρωτίδα

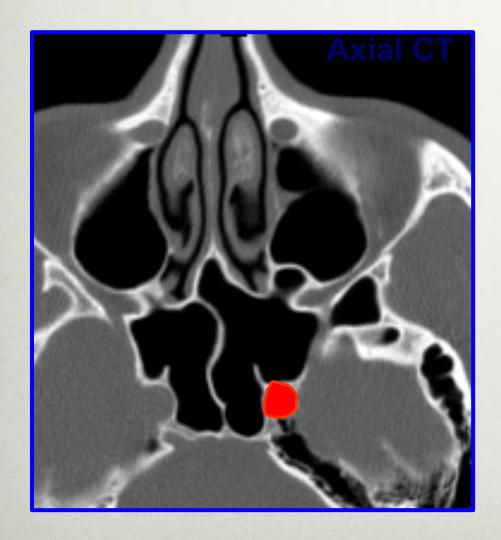

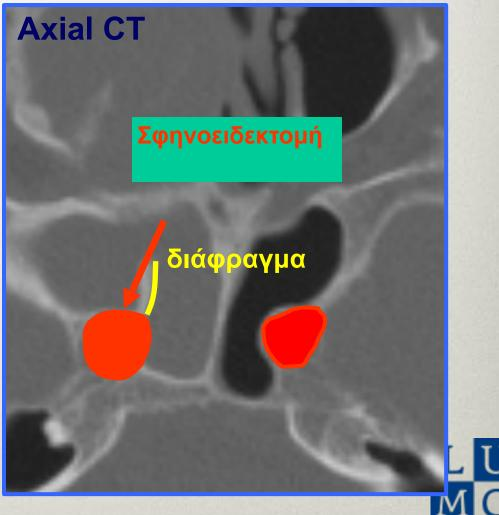

Η έσω καρωτίδα είναι ευάλωτη!



Dehiscent κανάλι καρωτίδας (8%)

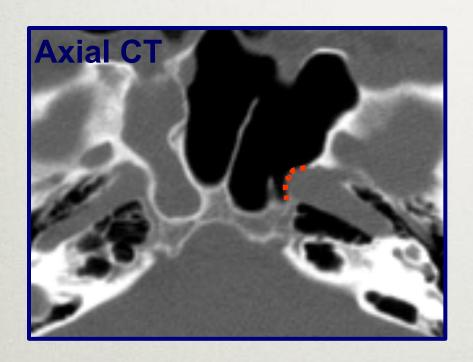

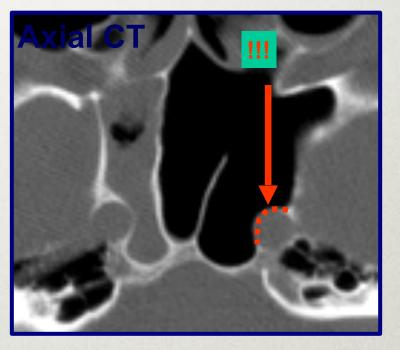



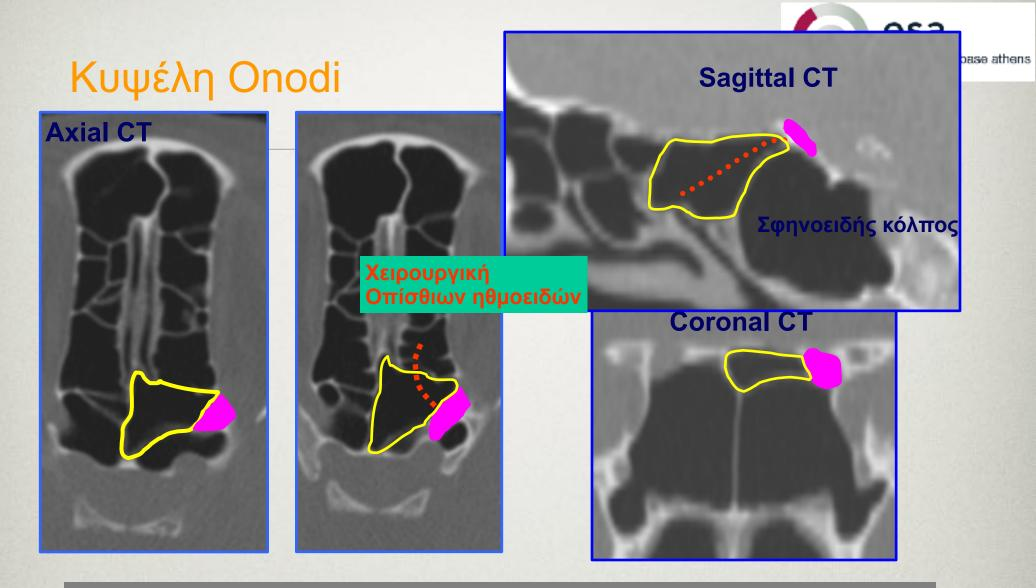

Οπίσθια ηθμοιδής κυψέλη που επεκτέινεται μέσα στο σφηνοειδή κόλπο και περιέχει το οπτικό νεύρο





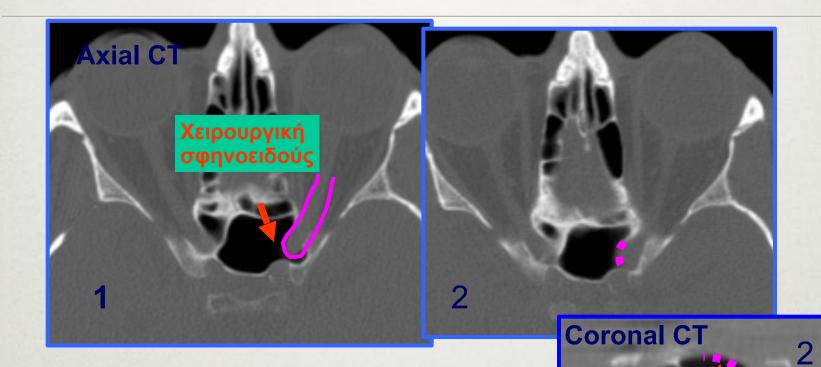

- 1. Προβολή του οπτικού νέυρου εντός του σφηνοειδούς κόλπου
- 2. Dehiscent οπτικό κανάλι\ (4%)



111

ΤΥΠΟΙ ΠΝΕΥΜΆΤΩΣΗΣ ΤΟ ΣΦΗΝΟΕΙΔΟΎΣ

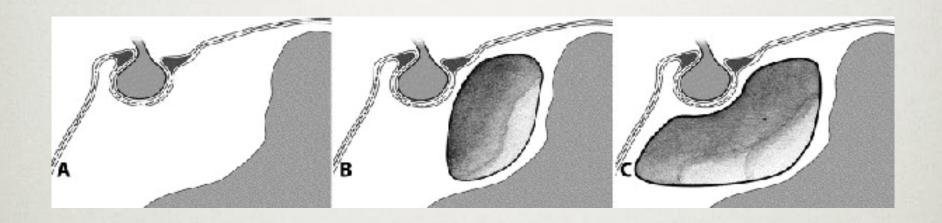

A. Κογχικός (Conchal) C.Εφιππιακός (Sellar) Β. Προ εφιπιακός (Pre-sellar



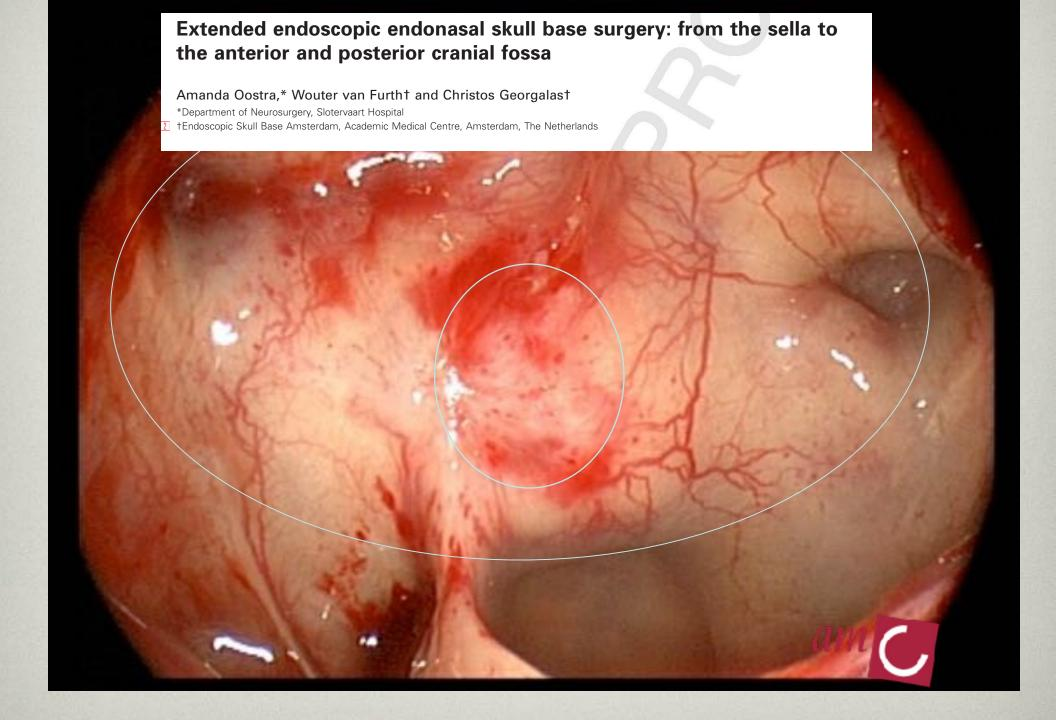

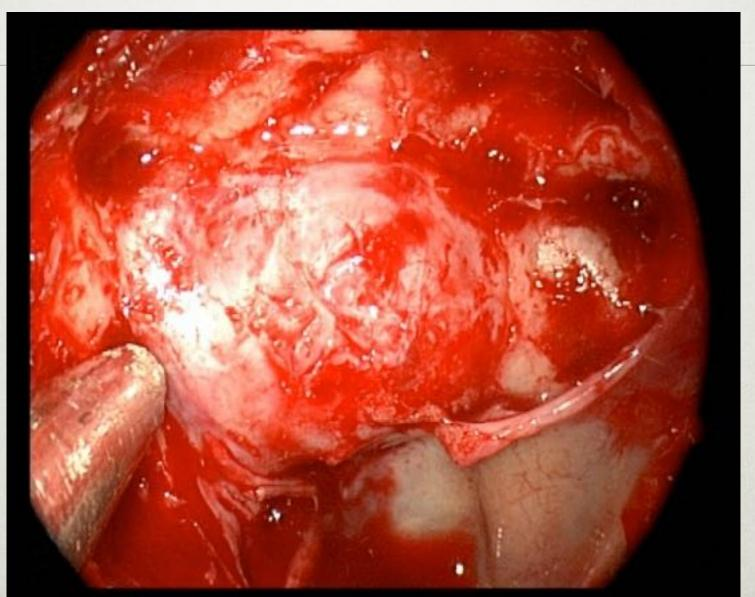





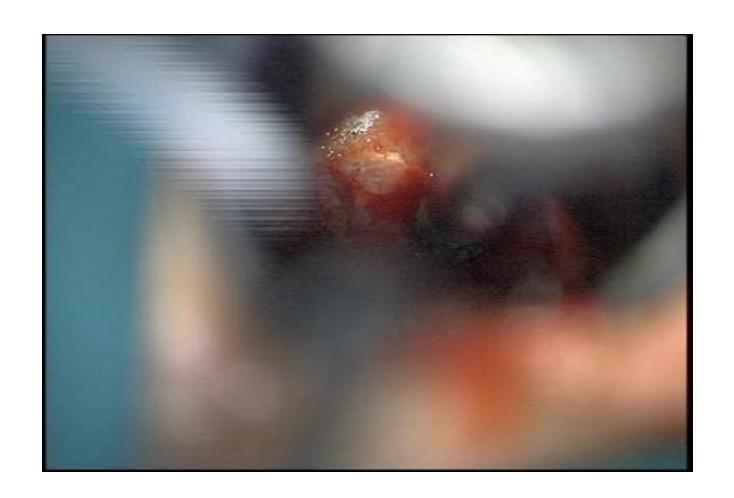

Laboration and the Laboration of the Laboration

Πανοραμική θέα

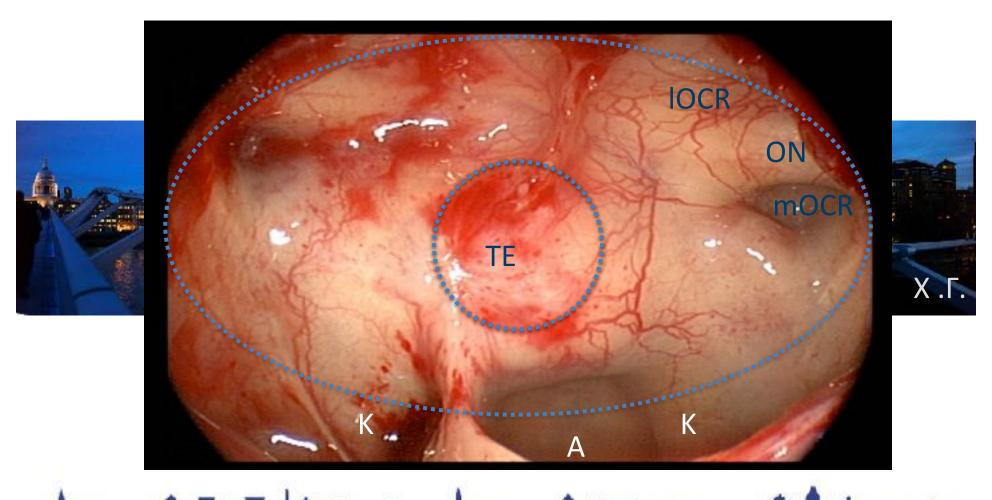

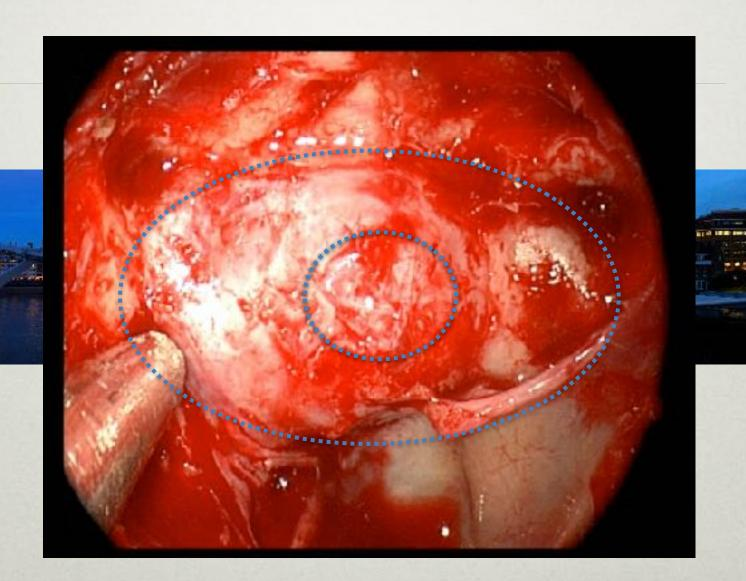

Βημα 1 - Σφηνοειδεκτομη αμφω



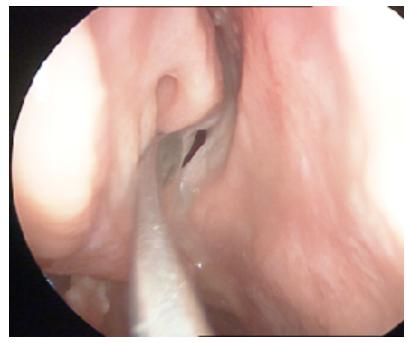



Georgalas C: et al: Rhinology and Skull Base surgery, Thieme , 2013

Βημα 2 - Αφαιφεση οπισθιου διαφφαγματος/ Παφασκευη κοημνου (ΑΝ χφειάζεται)

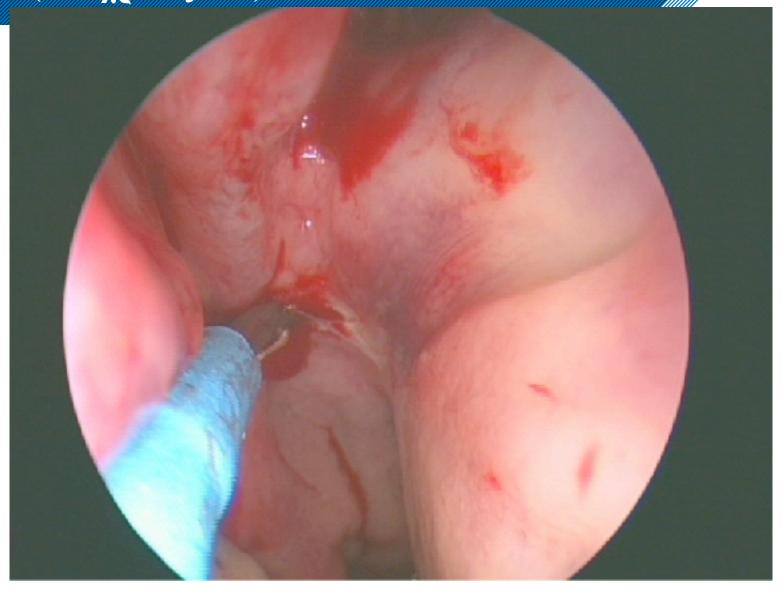



Georgalas C: et al: Rhinology and Skull Base surgery, Thieme , 2013

THE PEDICLED NASOSEPTAL

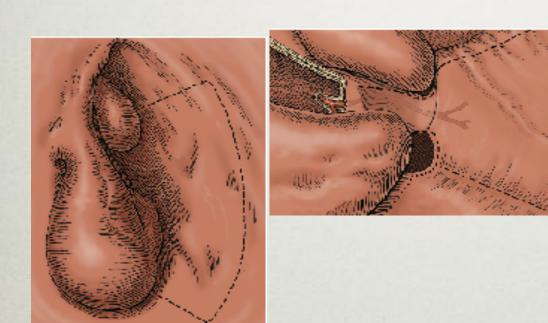

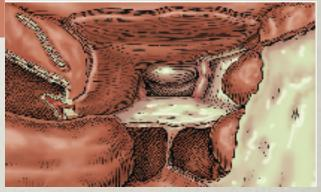

Hadad G, Bassagasteguy L, Carrau RL, Mataza JC, Kassam A, Snyderman CH, Mintz A. A novel reconstructive technique after endoscopic expanded endonasal approaches: vascular pedicle nasoseptal flap. Laryngoscope. 2006 Oct;116(10):1882-6.

Βημα 3 - Ευρεια αποκαλυψη σφηνοειδους

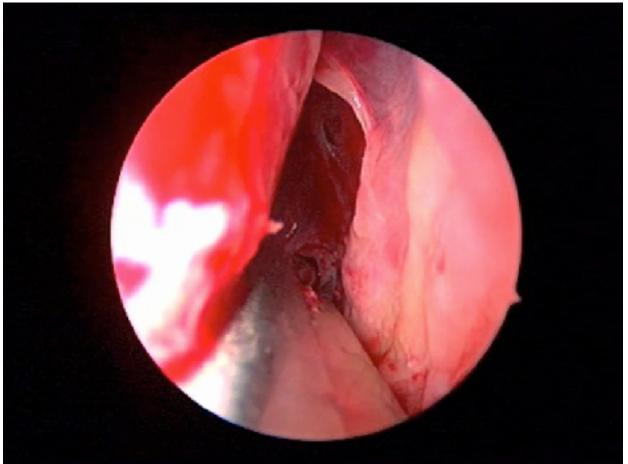

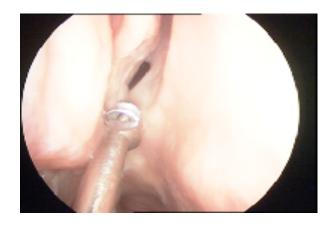

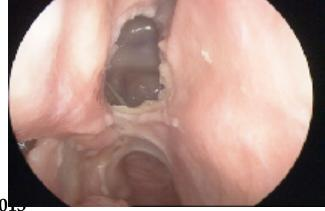



Georgalas C: et al: Rhinology and Skull Base surgery, Thieme , 20

Βημα 4 - αφαιρεση προσθιου τοιχωματος εφιππιου



Βημα 5 - τομη μήνιγγας

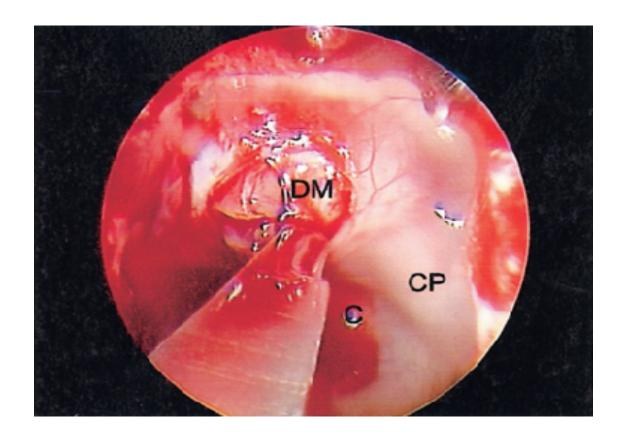

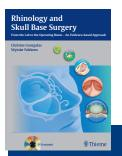

Georgalas C: et al: Rhinology and Skull Base surgery, Thieme , 2013

Βημα 6 - αφαισεση αδενώματος





Rhinology and Skull Base Surgery

Georgalas C: et al: Rhinology and Skull Base surgery, Thieme , 2013

Βημα 7 - ανακατασκευή

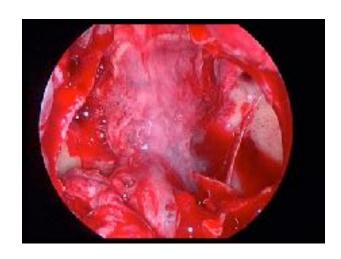

Pituitary surgery: Sellar closure

C Georgalas R Willemse



Georgalas C: et al: Rhinology and Skull Base surgery, T



ПEPIEX'OMENA



ΣΦΗΝΟΕΙΔΕΚΤΟΜΉ ΓΙΑ ΠΡΟΣΠΈΛΑΣΗ ΣΕ endoscopic skull base athens ΚΎΣΤΗ RATHKE

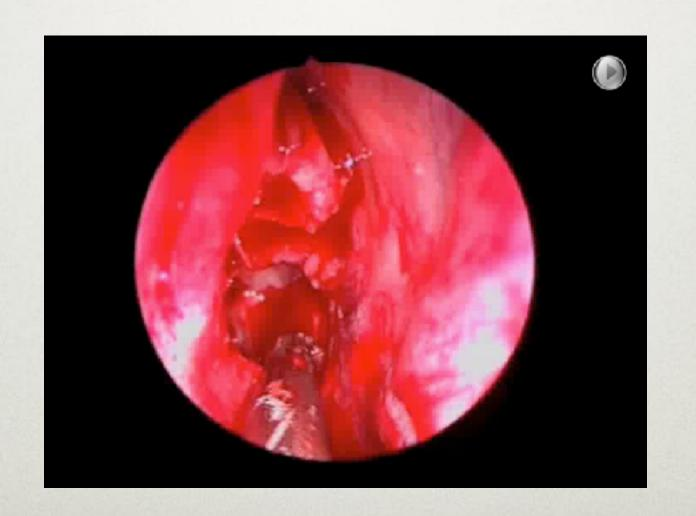





ΒΙΒΛΙΟΓΡΑΦΊΑ

Κεφάλαια σε βιβλία:

- Revision Sinus Surgery, Springer Editions, New York, NY, 2008 Pathophysiology of inflammation in the surgically failed sinus cavity Georgalas C, Fokkens W, Rinia B
- Nasal Polyposis, Springer Editions, New York, NY, 2009 Evidence based surgery in nasal polyposis Georgalas C, Ebbens F, Fokkens W

Αρθρα:

- Georgalas C, Kania R, Sauvaget K, Tran Ba Huy P, Herman P
 Endoscopic transsphenoidal surgery for cholesterol granulomas involving the petrous apex: a case series. Clinical Otolaryngology 2008 Feb; 33(1):38-4
- Ebbens FA, Georgalas C, Rinia AB, van Drunen CM, Lund VJ, Fokkens WJ. The fungal debate: where do we stand today? Rhinology. 2007 Sep;45(3):178-89.
- Maxillary mucosal cyst is not a manifestation of rhinosinusitis: Results of a prospective three-dimensional CT study of ophthalmic patients. Kanagalingam J, Bhatia K, Georgalas C, Fokkens W, Miszkiel K, Lund VJ. Laryngoscope. 2008 Dec 31;119(1):8-12.
- A randomized trial of Rapid Rhino Riemann and Telfa nasal packs following endoscopic sinus surgery. Cruise AS, Amonoo-Kuofi K, Srouji I, Kanagalingam J, Georgalas C, Patel NN, Badia L, Lund VJ. Clin Otolaryngol. 2006 Feb;31(1):25-32.
- Basu S, <u>Georgalas C</u>, Kumar BN, Desai S Correlation between symptoms and radiological findings in patients with chronic rhinosinusitis: an evaluation study using the Sinonasal Assessment Questionnaire and Lund-Mackay grading system. European Archives of Otorhinolaryngology. 2005 Sep;262(9):751-4



Ethmoidal dissassembly & papiracea exposure

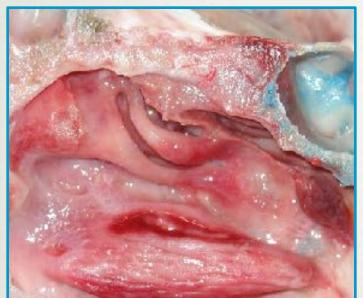

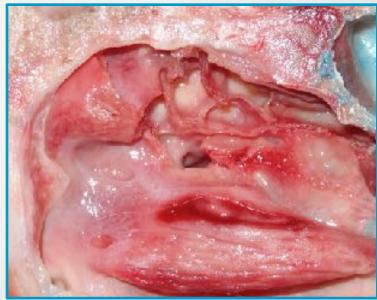

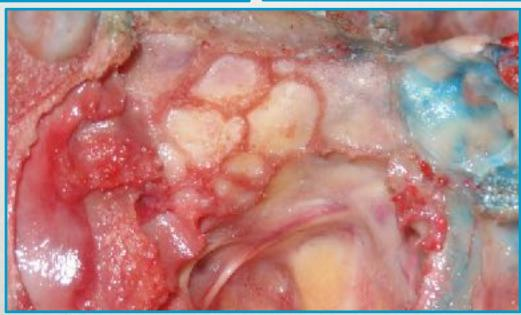

Complete ethmoidectomy

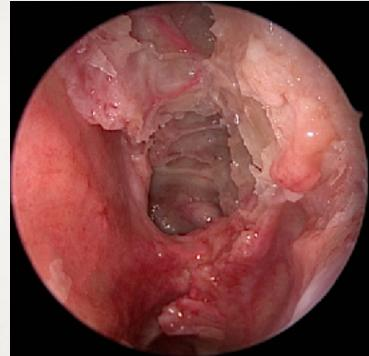

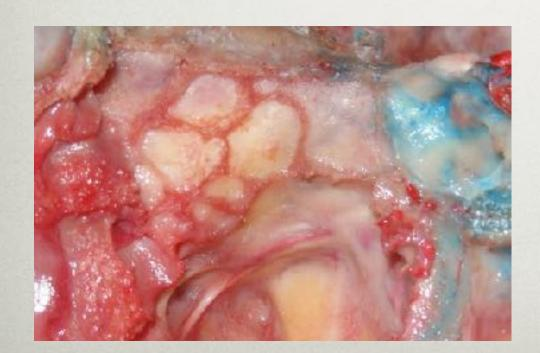

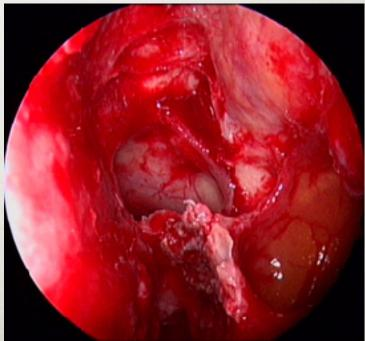

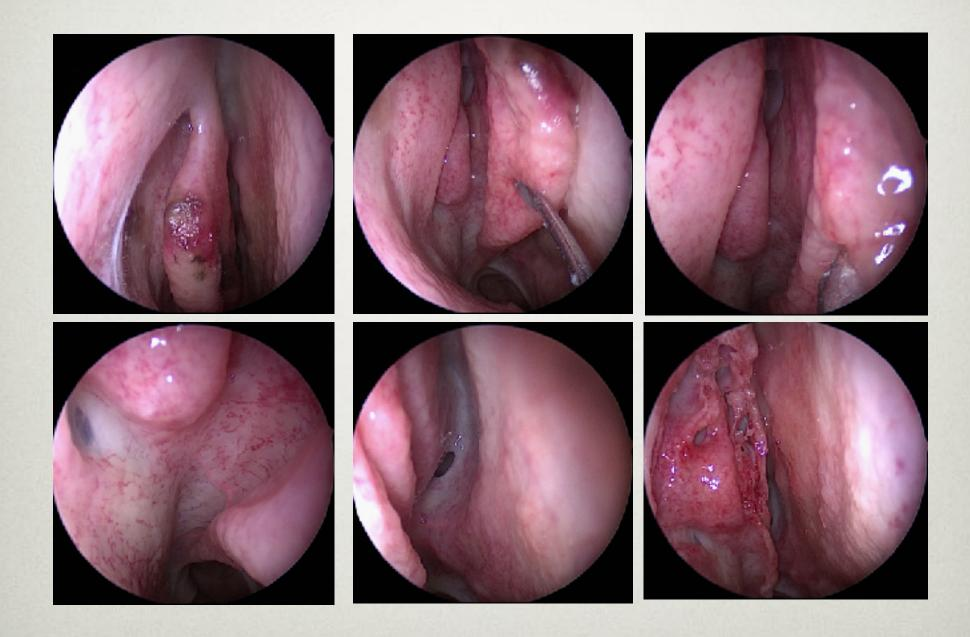

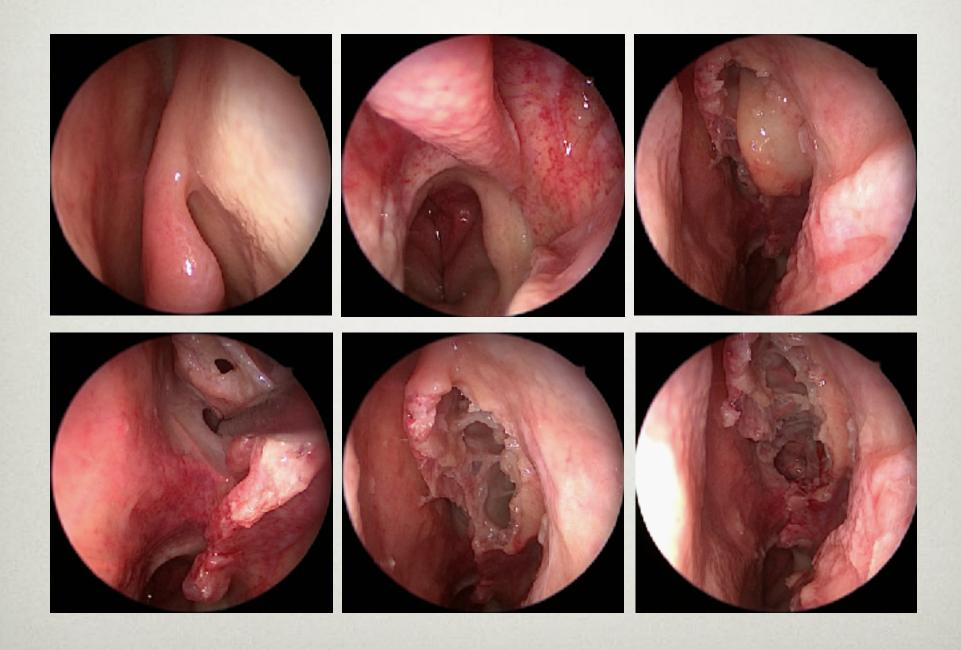

Lateral wall vascular network

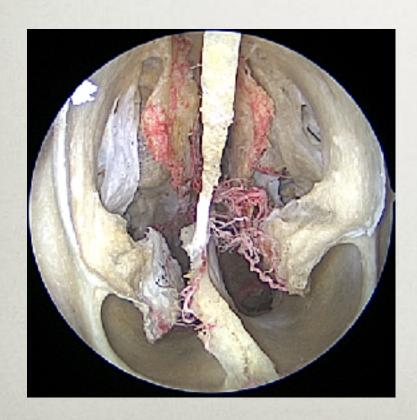

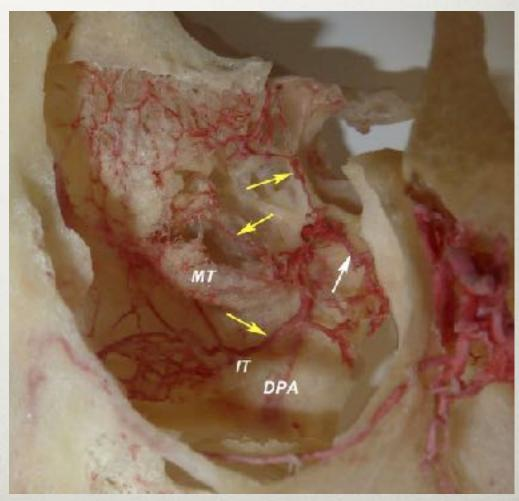

Lateral wall vascular network

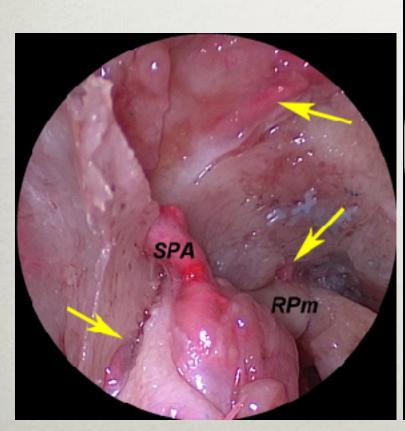

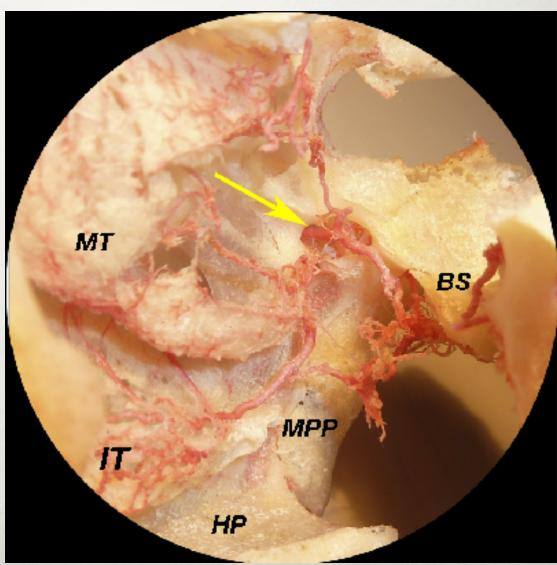

Anterior ethmoidal artery

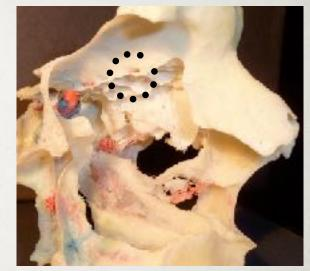

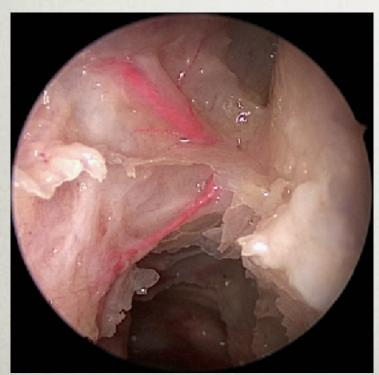

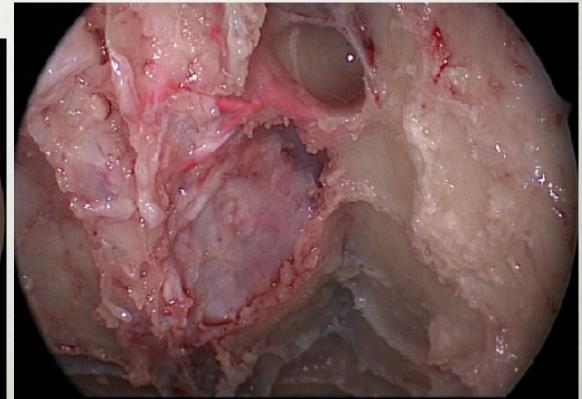

Descending palatine artery and lesser palatine artery

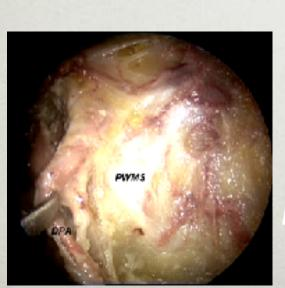

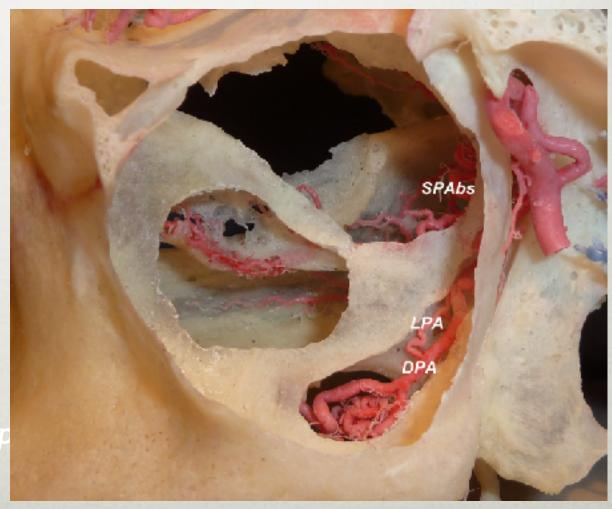

Palatovaginal artery

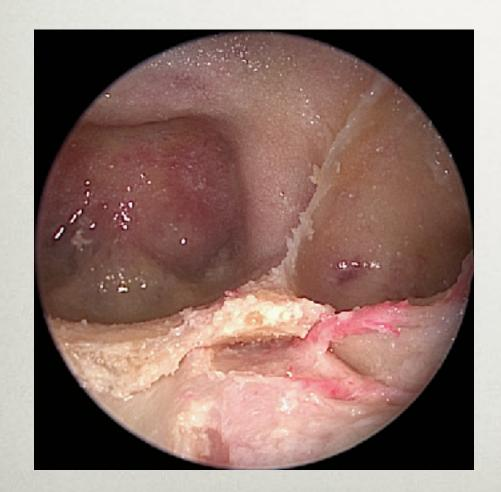

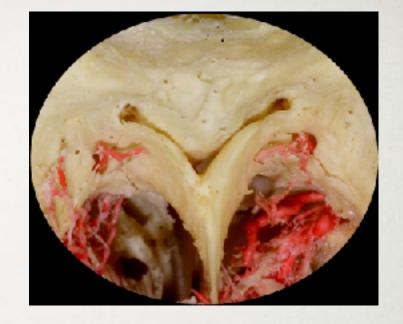

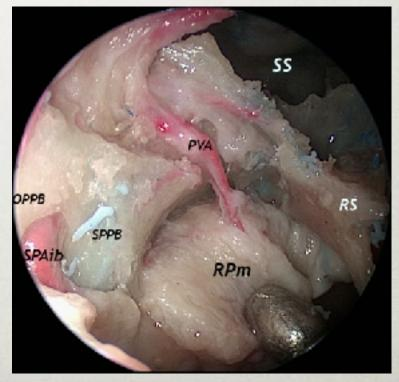

Posterior ethmoidal artery

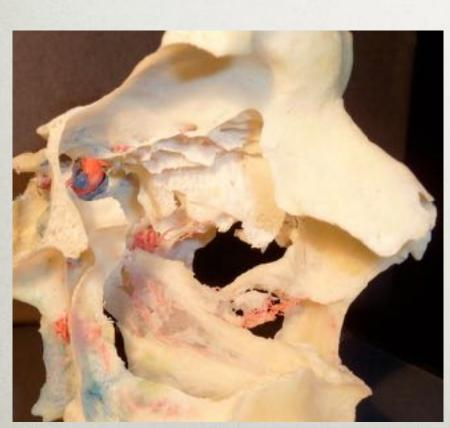

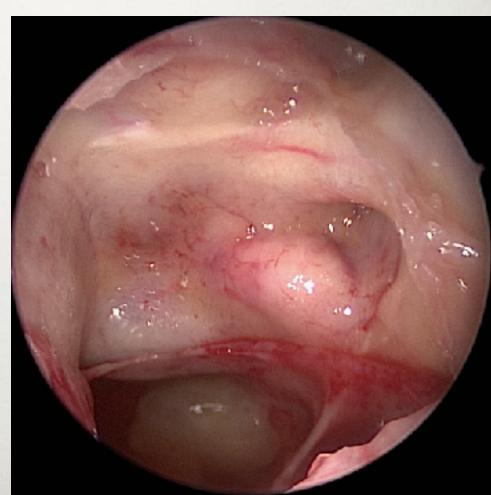

Meningeal arteries Cranial vision

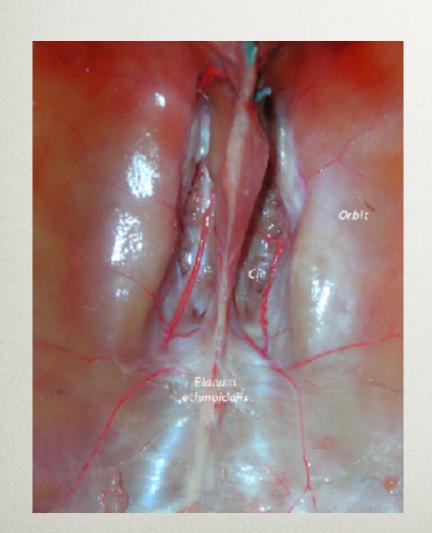

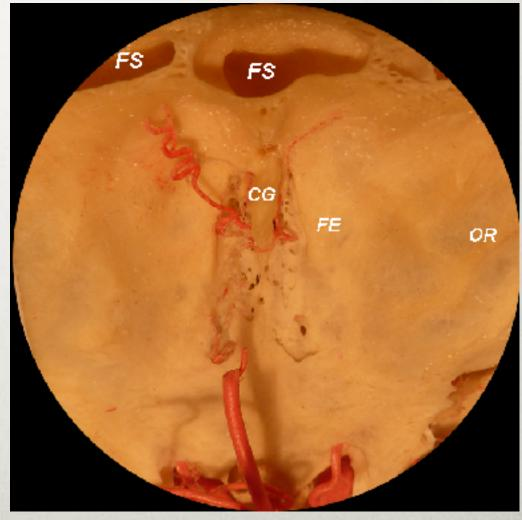

Venous channels







